

# Computed Tomographic Imaging of Foot and Ankle trauma

Dr. Tudor H. Hughes M.D., FRCR Department of Radiology University of California School of Medicine San Diego, California

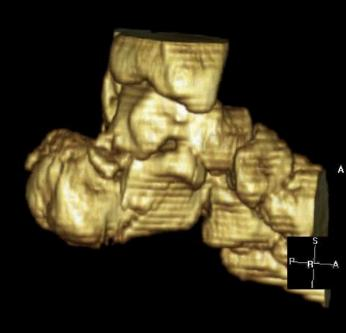

# CT of Foot and Ankle Trauma

- Who
  - All complex intraarticular fractures
- What
  - Best CT scanner available
- When
  - Post reduction / resuscitation
- Where
  - Field hospital or tertiary care
  - DICOM
- Why
  - Staging and classification
  - To improve outcome

# Technique

#### Past

Scans obtained in coronal and axial planes

#### Present

- Scans can be obtained with 0.5mm thickness
- Isovoxel or volumetric
- Reformatted in any plane with equal reolution

# Technique

- Axial plane
  - Tibial plafond, malleoli alignment, talus
- Coronal plane
  - Ankle mortise, tibiofibular alignment

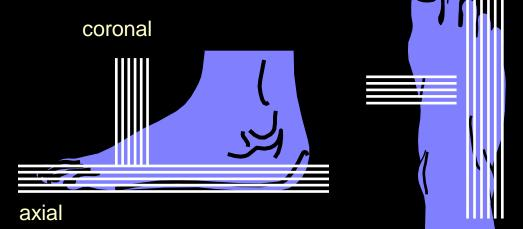

sagittal

- Pilon (pestle) fracture
- Talus into tibia, like pestle into mortar
- MVA and falls

- Lauge Hansen
  - 1. Oblique medial malleolar
  - 2. Fracture anterior tibia
  - 3. Lower 1/3 of fibula fracture
  - 4. Transverse more proximal tibia fracture

- Classification: (Ruedi-Allgower):
  - type I: Pilon Frx
    - malleolar frx with large posterior plafond fragments
  - type II: Pilon Frx
    - spiral extension frx
  - type III: Pilon Frx
    - central compression injuries w/ impaction of talus into distal tibia
      w/ or w/o concomitant fibular frx
- Subdivided into subgroups A-C depending on degree of displacement of articular surface & presence or absence of comminution and/or impaction;
  - type A:
  - minimal or no anterior tibial cortical communition, > 2 large tibial articular fragments, and
  - usually a fibular fracture of transverse or short oblique at the level of the plafond
    - type B:
  - results from severe axial compression force, causing distal tibial bony impaction and comminution;

- Found in polytrauma
  - Look at
    - Calcaneus
    - Tibial plateau
    - Pelvis
    - Spine

• Well seen on plain films

Extent seen best on CT

- Distinguish from trimalleolar
  - Pilon involves anterior tibia
  - Uncommon to have all 3 malleoli fractured in pilon fracture.

# **Talus Fractures**

 Fractures divided into head, neck and body fractures

 Approximately 50 % of talar fractures involve the neck

 Most common body fractures are osteochondral, less common involve the lateral or posterior process

# **Talar Neck Fractures**

Hawkins Classification of Talar Neck Fractures		
	Radiographic findings	Risk of AVN
Type I	Nondisplaced fracture line	0-13%
Type II	Displaced fracture, plus subluxation or dislocation of subtalar joint	20-50%
Type III	Displaced fracture, dislocation subtalar AND tibiotalar joints	69-100%
Type IV	Displaced fracture and disruption of talonavicular joint	high

# Hawkin's Sign

- Subchondral osteopenia in the vascularized NWB talus at 6-8 wks
- Talar viability
- Presence does not r/o osteonecrosis

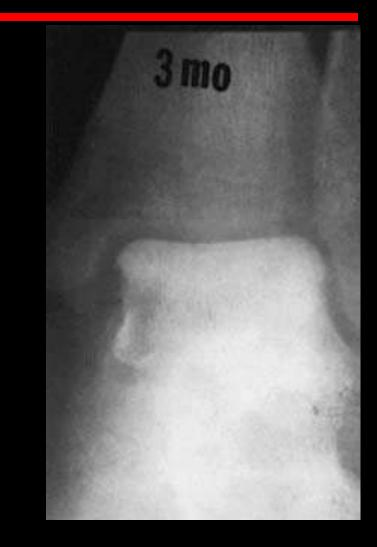

# Complications

- Osteonecrosis
  - Type I: 0-13%
  - Type II: 20-50%
  - Type III/IV: 8-100%
- PT Arthritis 40-90%

Malunion 0-25%

### Snowboarder's Ankle Snowboarder's Fracture

- Lateral process of talus Fx
- Dorsiflexion and hindfoot inversion on landing
- Difficult to see on radiographs, may need CT
- Unrecognized causes subtalar OA
- CT may be required to see and classify
  - Type 1. Chip off anterior inferior
  - Type 2a. Involves talofibular joint
  - Type 2b. Involves talocalcaneal joint
  - Type 3. Comminuted Fx



J Am Board Fam Pract. 1994 Mar-Apr;7(2):130-3

# Medial talar tubercle fracture

- Rare injury
- Dorsiflexion-Pronationavulsion by deltoid lig
- Complications
  - FHL entrapment
  - Subtalar OA
  - Nonunion
  - Tarsal tunnel syndrome

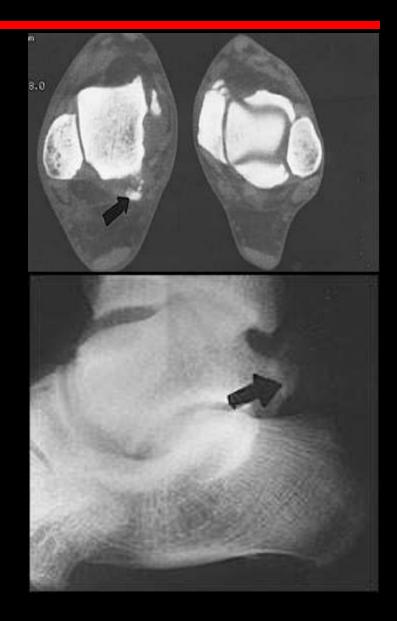

# Lateral talar tubercle fractures (Sheppards fracture)

- Inversion or hyperplantarflexion
- DDx- Os trigonum (normal/fractured)
- Complications
  - FHL entrapment
  - Subtalar OA
  - Nonunion

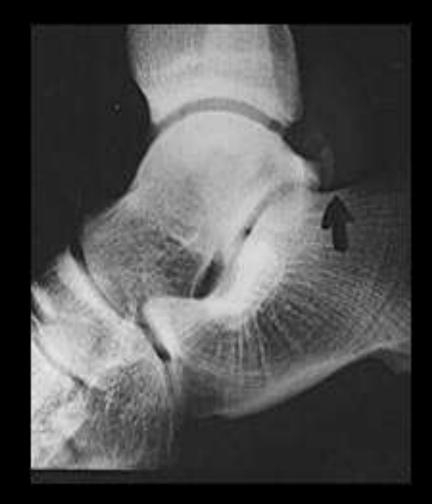

# Posterior talar process fracture

•Involves both medial and lateral tubercles

•Should be considered differently as this higher frequency of association with subtalar dislocations

Involves both ankle and subtalar joint

•ORIF

Displacement >3mm

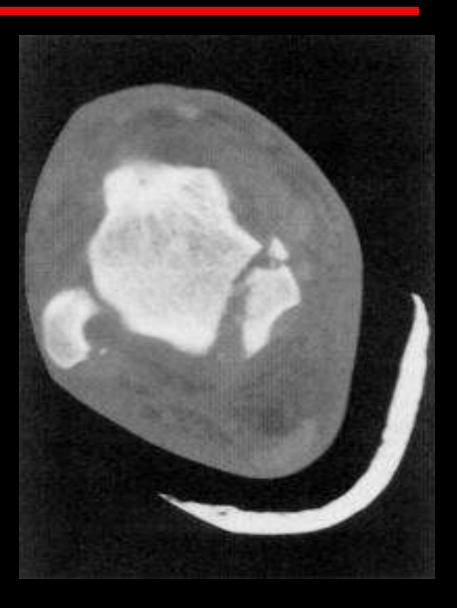

# **Calcaneus Fractures**

- Most common tarsal fracture
- Accounts for 2% of all fractures
- 70-75% Intraarticular
- 20-25% Extraarticular
- Historically poor prognosis
- No consensus on management due to lack of standard, unified classification system and understanding of fracture pathoanatomy
- High variability in fracture pattern based on magnitude and direction of impacting force, foot position, muscle tone, and bone mineralization

# **Modified Essex-Loprestie Classification**

- Extraarticular fractures
  - Calcaneal tuberosity fractures
    - Beak type
    - Vertical
    - Horizontal
    - Medial avulsion
- Intraarticular fractures
  - Subtalar joint involvement
    - Undisplaced
    - Displaced
    - Comminuted
  - Calcaneocuboid joint involvement

# **Sanders Classification**

- Most useful system for intraarticular fracture classification
- Improved interobserver variability
- Has both clinical and prognostic implications
- Type 1: Excellent results with conservative management
- Type 2 and 3: Excellent results with surgical management
- Type 4: Poor results with surgical managment

# Sanders Classification (CT)

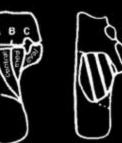

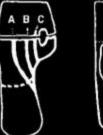

TYPE IV

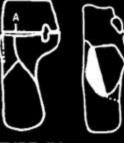

TYPE IIA

III AB

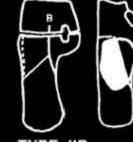

TYPE IIB

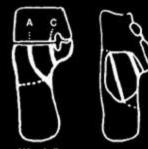

III AC

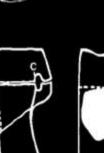

TYPE IIC

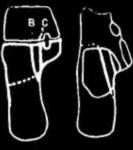

III BÇ

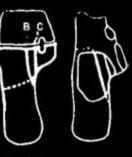

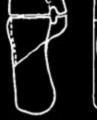

# Intraarticular Fractures: Typical Osseous Features

- Loss of Height due to impaction and/or rotation of the more mobile tuberosity fragment
- Widening due to displacement of tuberosity fragment
- Posterior subtalar joint disruption
- Axial loading associated with TL burst fractures
- Superior peroneal retinacular avulsions

# Calcific myonecrosis

- Relatively rare, late sequela of trauma
- Plate/Sheet-like calcifications are characteristic
- Only 1 case reported in the foot in the English literature
- May erode adjacent bone
- Spontaneous draining sinus-tracts and culture positive infections may develop
- Appropriate treatment: compartmental excision or debridement

#### **Peroneal Tendon Injury in Calcaneal Fractures**

- Mechanism: Talus driven downward toward calcaneus usually resulting a spliting of the calcaneus with lateral displacement of the portion containing the posterior facet.
- Forceful lateral calcaneal displacement may result in fibular avulsion at the attachment of the superior peroneal retinaculum.
- Acute complications: Dislocation peroneal tendons, entrapment by avulsed fibular fragment and impingement by fracture fragments.
- Chronic complications: Stenosing tenosynovitis resulting in pain and ankle instability from difficulty everting foot.

### **Fracture Blisters**

 Most commonly arise over tibia, ankle, or elbow.

May cause wound complication.

# Navicular Stress Fracture

- Accounts for 14-35% of stress fractures.
- Track athletes account for 59% of these injuries
- Predisposing activities:
  - Stamping on ground, marching, long distance running. Commonly occurs in basketball players and runners.
- Usually oriented in the sagittal plane and is located dorsally in the central 1/3 of the bone.
- Classification (Based on CT): Type I: Dorsal cortical break
   Type II: Fracture propagates into navicular body
   Type III: Fracture propagates into other cortex (requires longest healing time and may require internal fixation).

#### Tarsal Navicular Fracture

Dorsal view of the tarsal navicular bone.

The avascular central one-third is also the fulcrum of the impingement forces from the first and third metacarpal bones, as well as the talus.

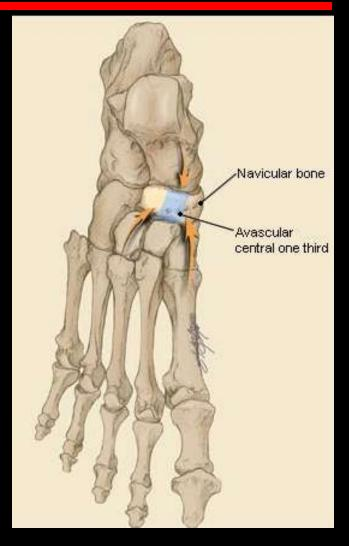

### Navicular Stress Fracture

 Also seen in the right limbs of the greyhounds during high-speed running. The right limb is on the outside when racing in a counter-clockwise direction on circular tracks, and is subjected to asymmetric cyclic compressive loading.

# **Lisfranc Classification**

- Controversial whether or not this has prognostic significance
- Probably better to fix fracture based on individual assessment
- Most importantly:
  - Which column is disrupted
    Is the injury primarily bony or ligamentous

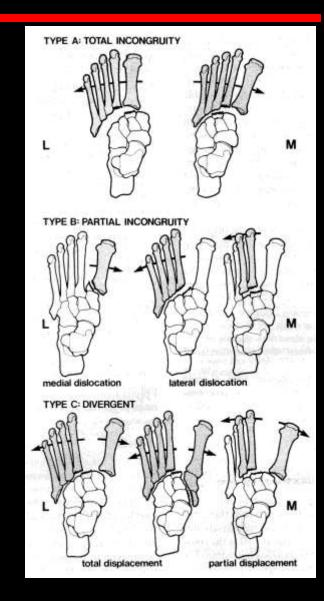

# **General Management Principles**

- Assess soft-tissues and if necessary delay surgery
- There is almost no role of conservative management except in mild sprains
- Any fracture/dislocation with >2mm displacement should be treated surgically
- Any unstable fractures should be treated surgically
- Primary ligamentous injuries may do better with primary arthrodesis

# Lisfranc - Outcome

- The key to a good outcome is anatomic reduction
- In the largest outcome study of 52pts:
  - Anatomic reduction group: 16% arthritis
  - Non-anatomic reduction group: 60% arthritis
- Ligamentous injuries tend to have a worse prognosis and primary arthrodesis may be warrented-40% with arthritis at 52mo f/u

# **Lisfranc - Early Complications**

- Compartment syndrome of the foot
- Vascular compromise
- Infection
- Skin necrosis
- Loss of reduction

# **Lisfranc - Late Complications**

- Post-traumatic arthrosis
- Persistent midfoot pain
- Stiffness
- Abnormal gait
- Abnormal shoe wear
- Reflex sympathetic dystrophy

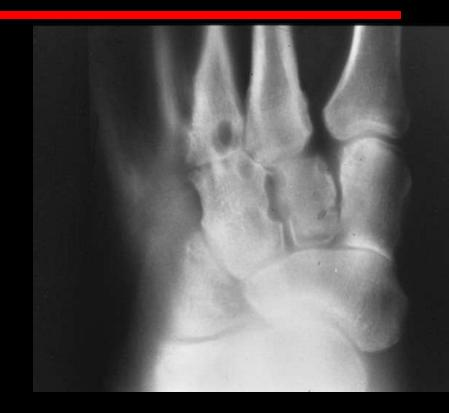

# Lisfranc Fracture-Dislocation

- Best diagnostic clue: Lateral offset lateral aspect 1<sup>st</sup> metatarsal relative to medial cuneiform + medial aspect 2<sup>nd</sup> metatarsal relative to medial aspect intermediate cuneiform.
- Homolateral-1<sup>st</sup> to 5<sup>th</sup> metatarsal dislocated laterally
- Divergent- 1<sup>st</sup> metatarsal medially dislocated

# Lisfranc Fracture-Dislocation

• 67% related to car accidents

Initial evaluation - 20% missed

 Delayed treatment- chronic instability

Injury. 2004 Sep;35 Suppl 2:71-6.

# Lisfranc fracture-dislocation

#### Two basic types

- Homolateral
  - All of the metatarsals are dislocated to the same side
  - More common than divergent
  - Usually involves the 2nd through 5th dislocated laterally
  - May involve all 5 metatarsals
- Divergent
  - Usually more severe than homolateral
  - May be associated with a fracture of the 1st cuneiform
  - Usually involves medial displacement of the 1st metatarsal and lateral displacement of 2nd-5th metatarsals
  - Occasionally may involve only medial displacement of only the 1st metatarsal

#### **Fractures associated with Lisfranc dislocations**

- Base of 2nd metatarsal
- Cuboid
- Fractures of shafts of metatarsals
- Dislocations of the 1st (medial) and 2nd (middle) and cuneonavicular joints
- Fractures of the tarsal navicular

- Usually in hands>feet. Long bones, skull, jaw.
- Ages-20-30s
- Grows rapidly and has aggressive features on imaging and pathology.
- Related myositis ossificans, reactive periostitis, and subungual exostosis.

 Radiographs: bony mass with well defined margins applied to the cortex of bone.

• CT: No medullary involvement or cartilage cap.

• MRI: dark on T1 and bright on T2

#### • DDX:

- Osteochondroma
- Exostosis
- Myositis ossificans
- Low or high grade surface osteosarcoma
- Periosteal chondroma

• Lesion is benign but may recur locally in as many as 50% of cases.

• Tx: complete excision with clear margins.

• Case report of adjacent intermediate grade fibrosarcoma.