54F with masses in the feet

Left Foot

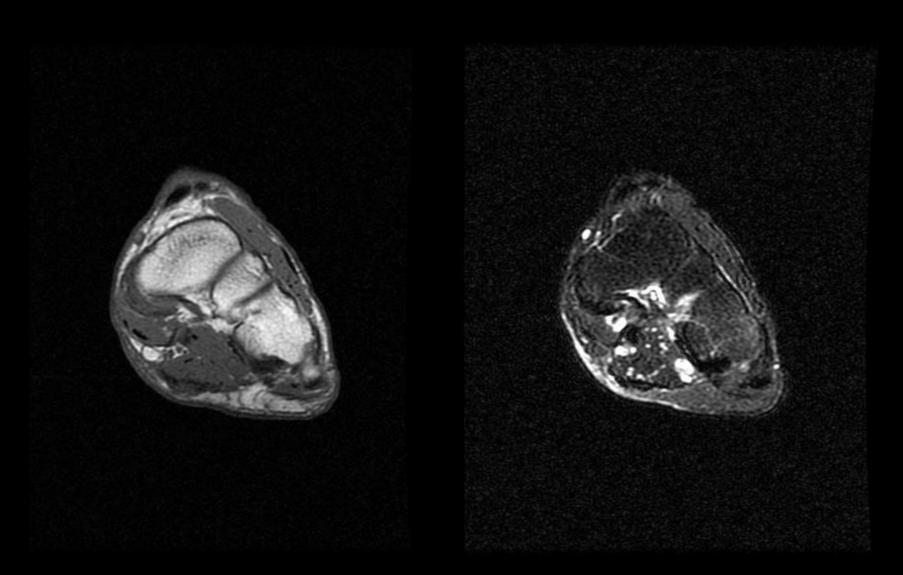

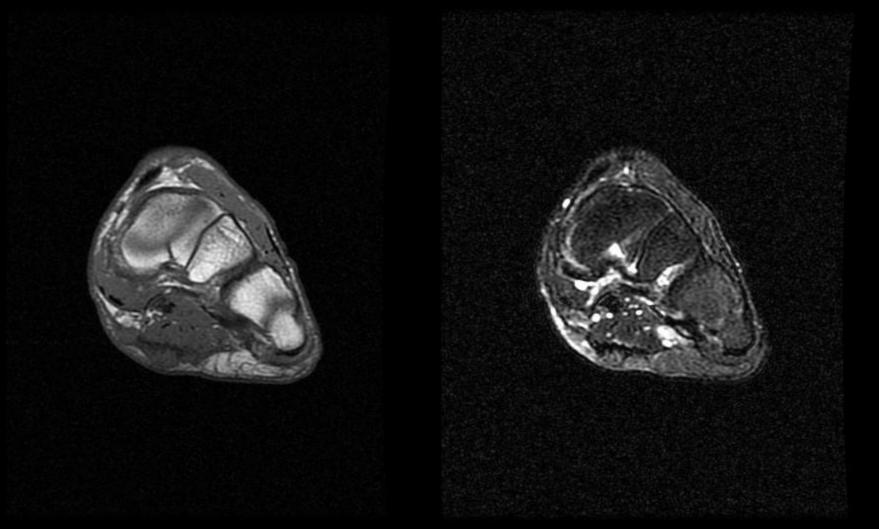

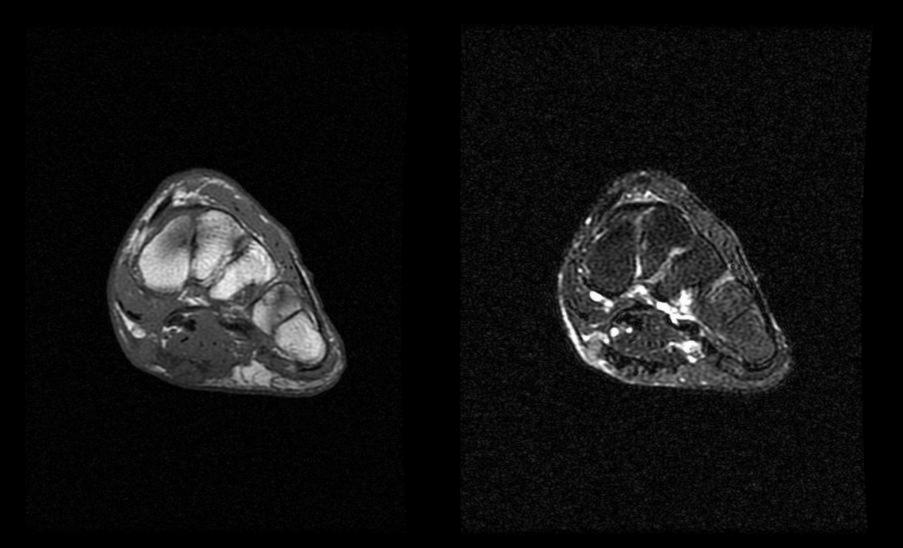

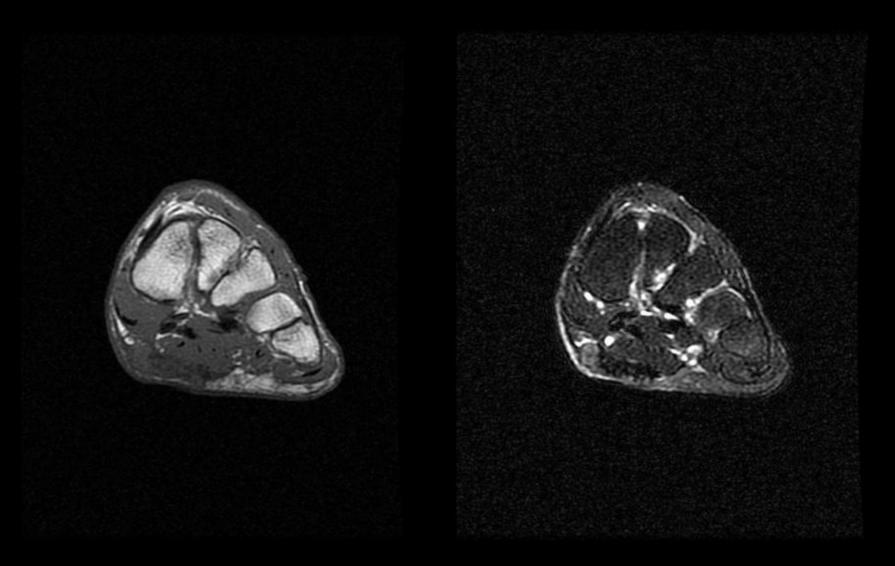

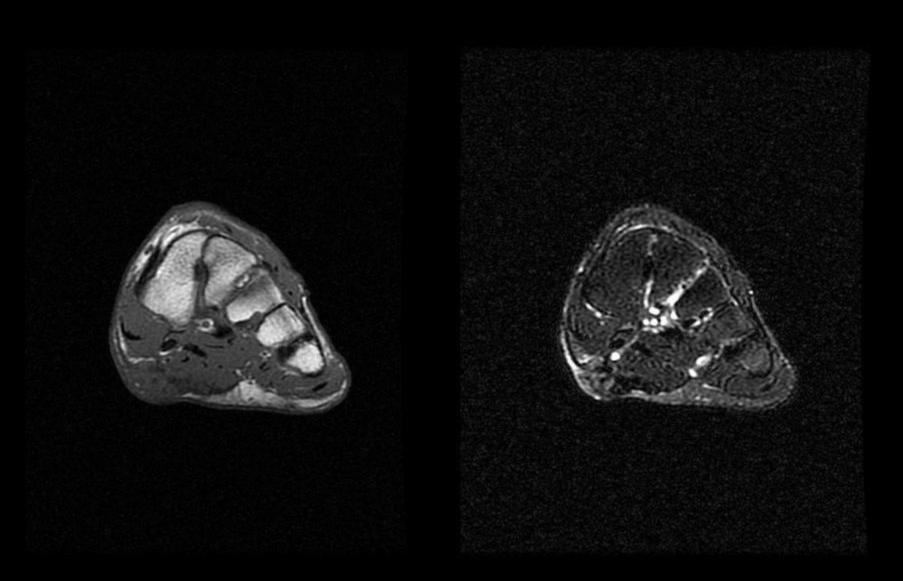

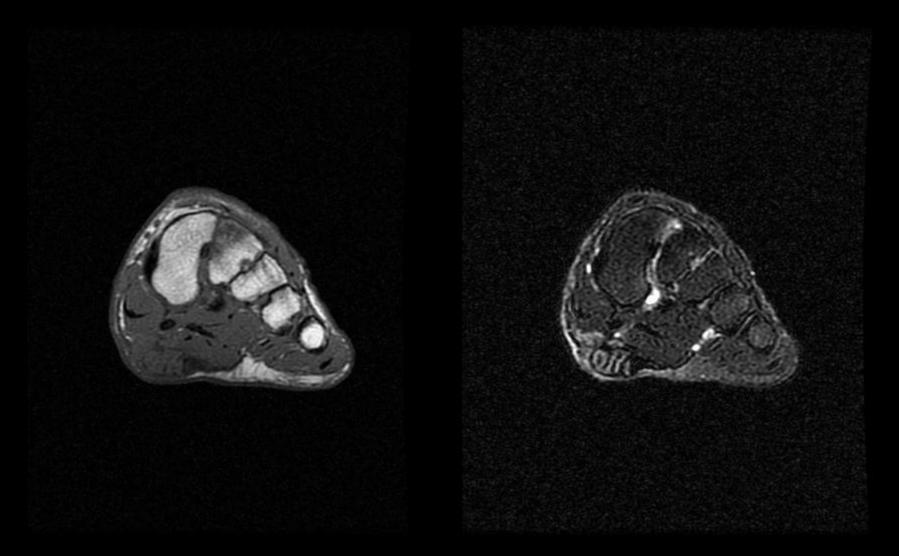

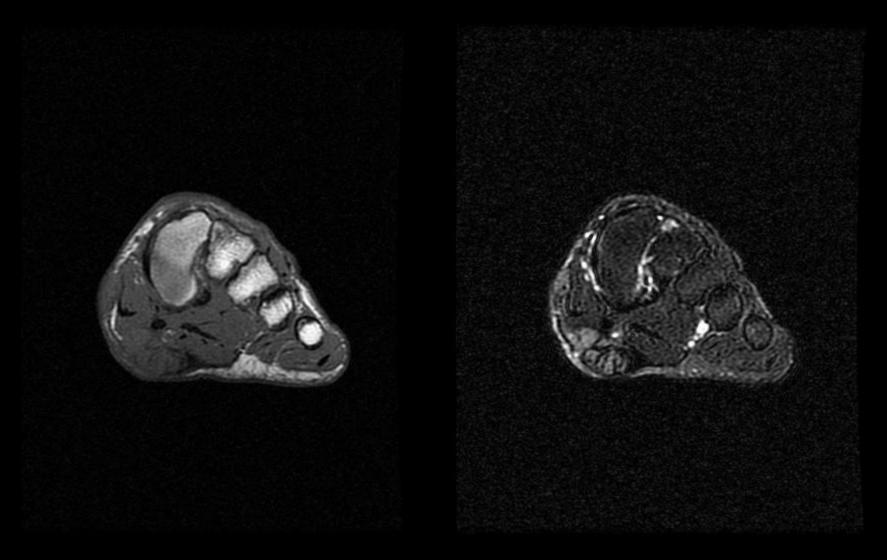

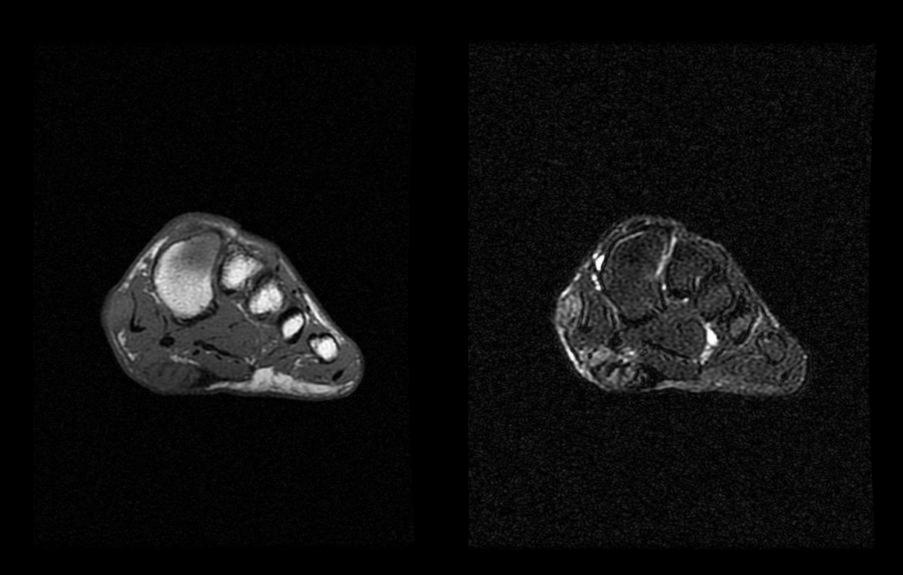

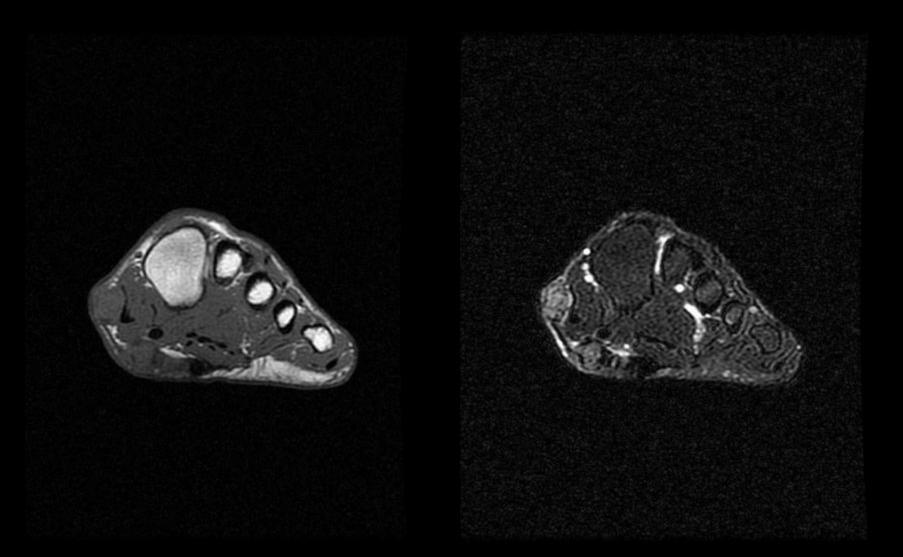

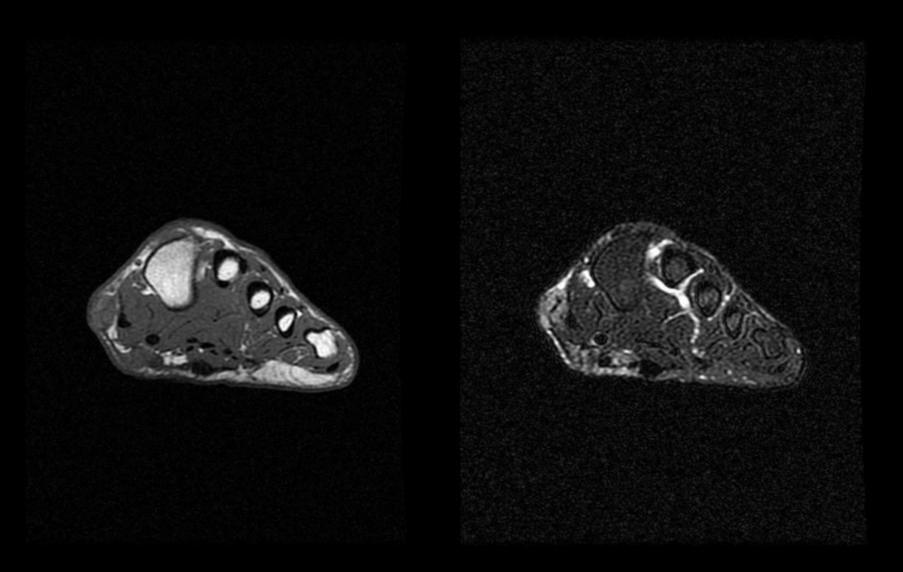

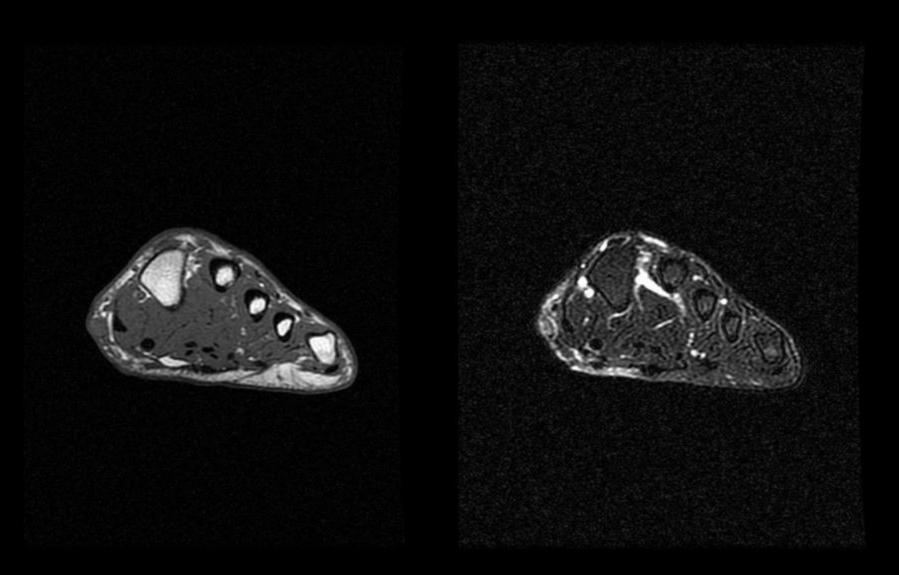

Right Foot

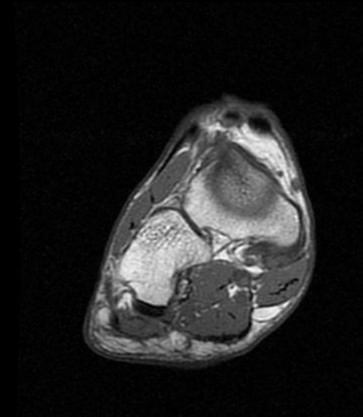

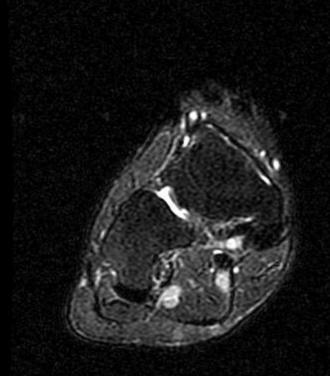

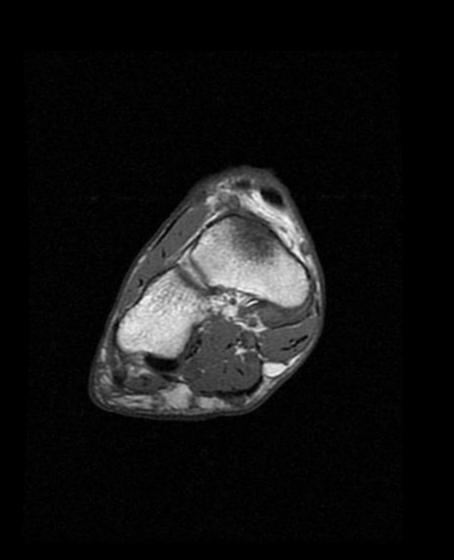

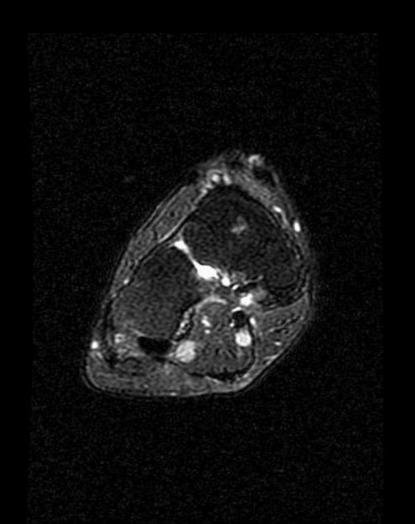

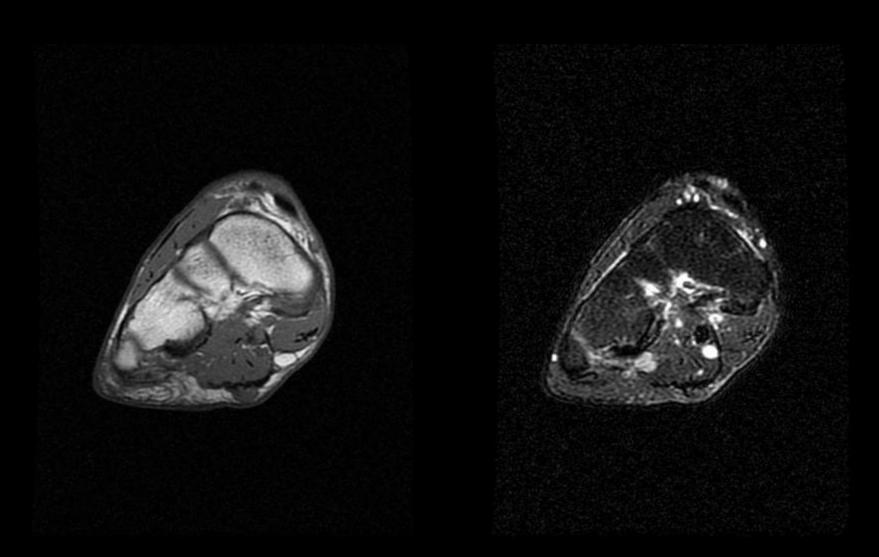

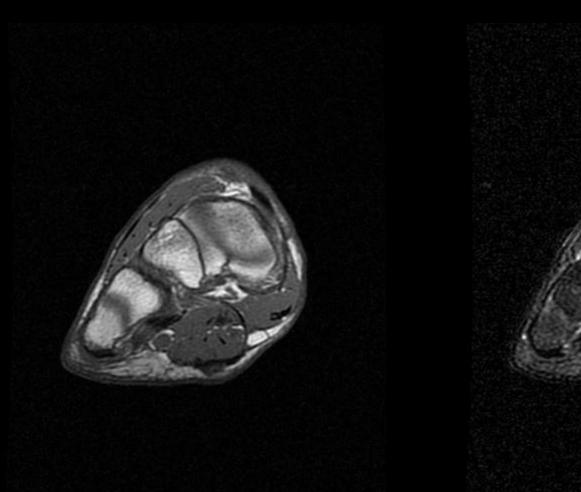

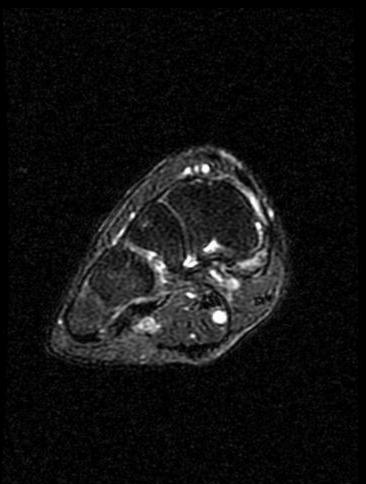

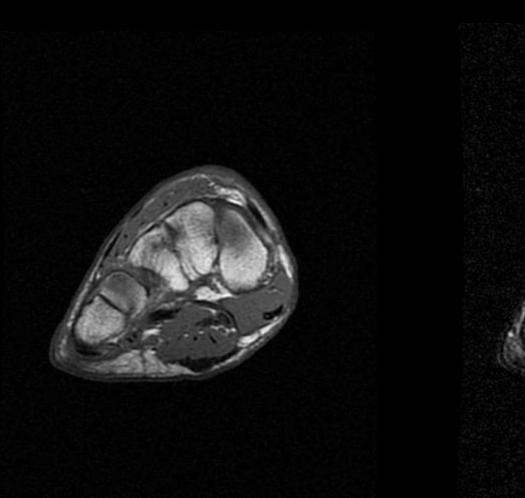

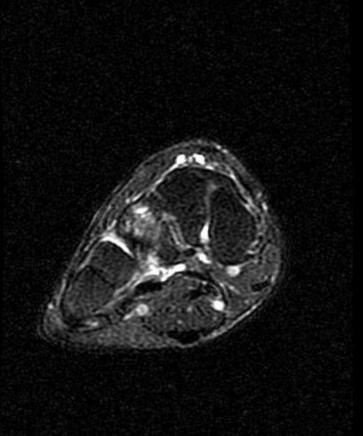

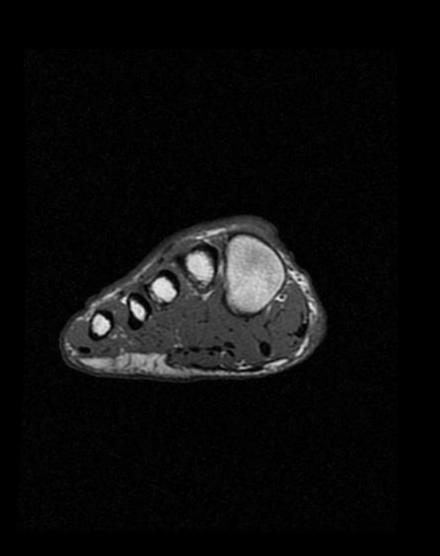

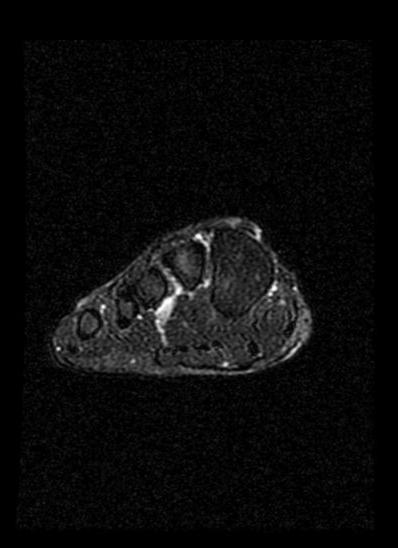

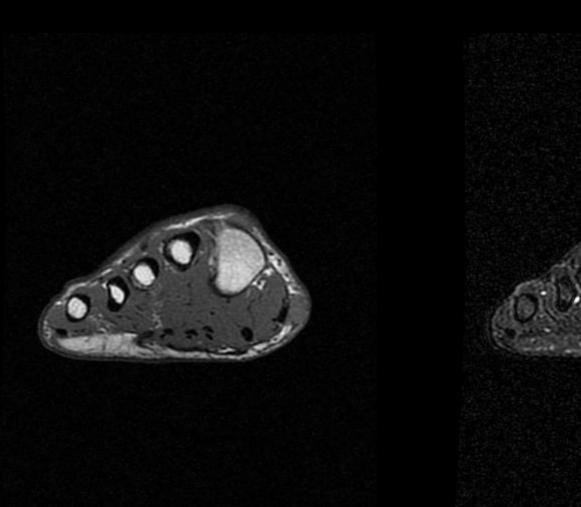

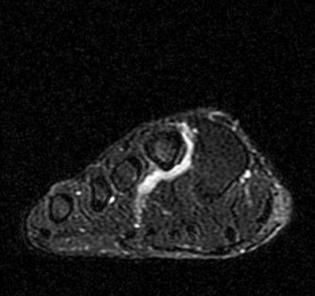

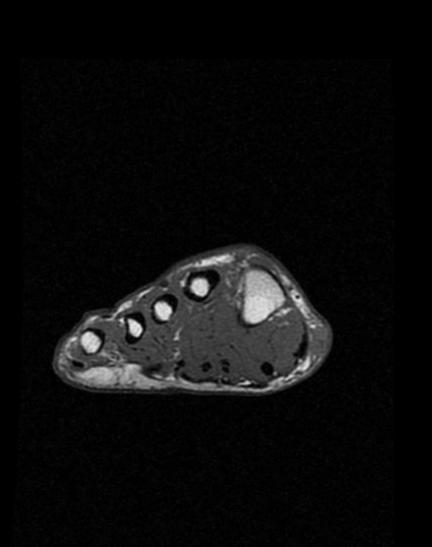

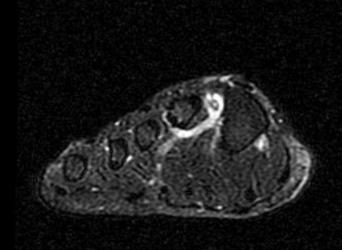

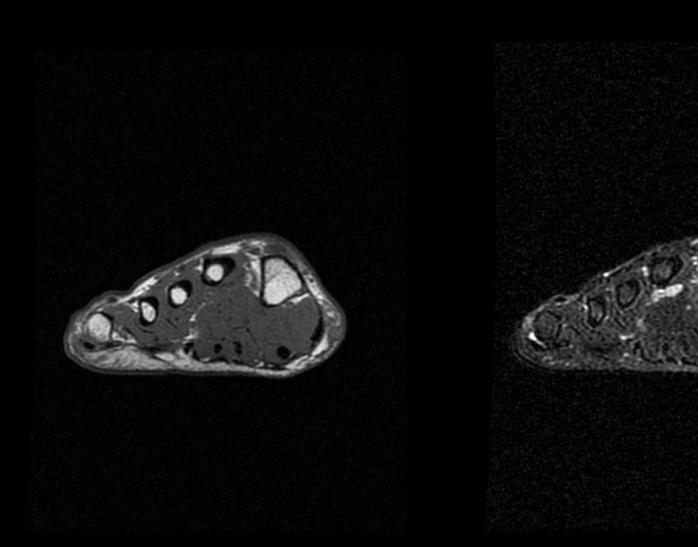

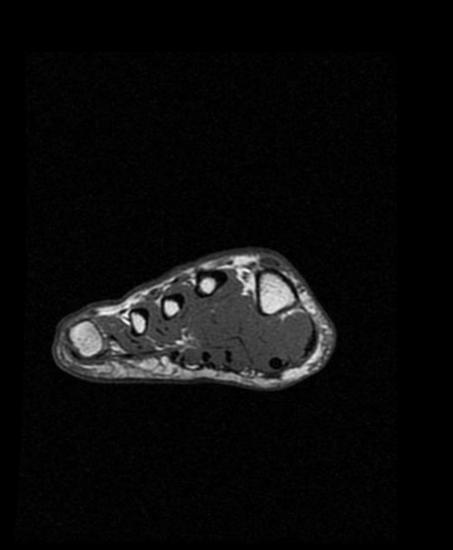

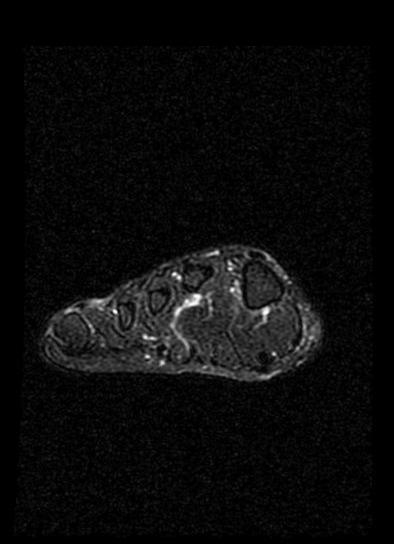

Second Patient

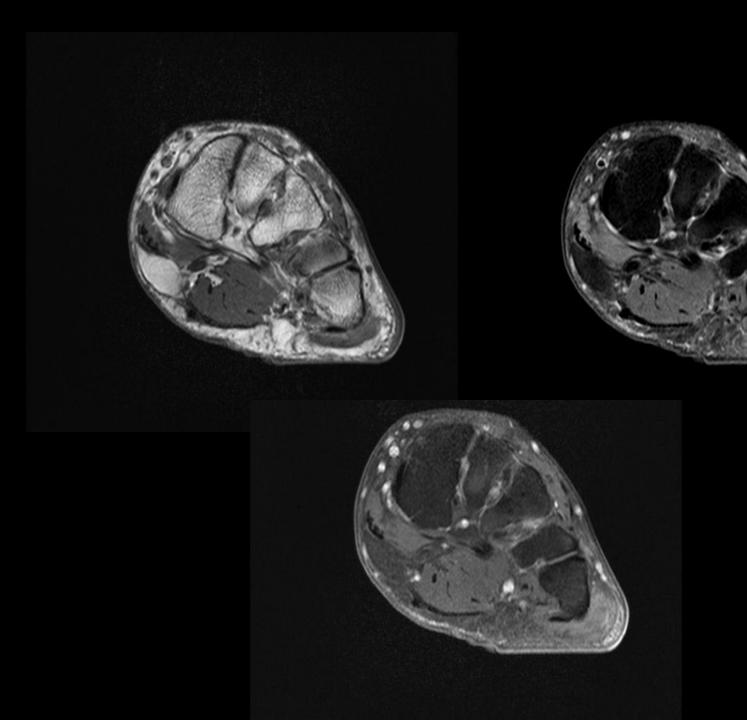

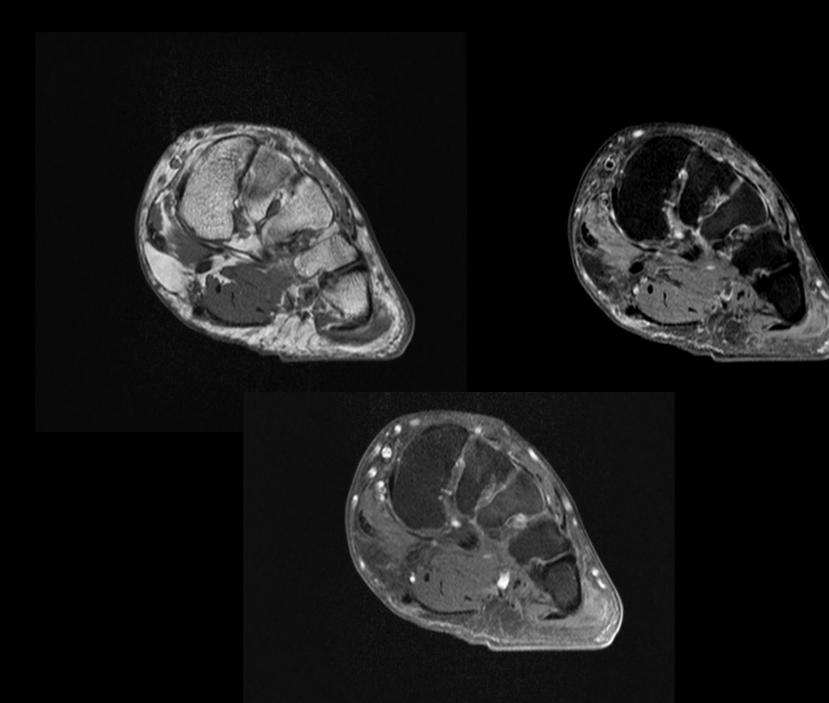

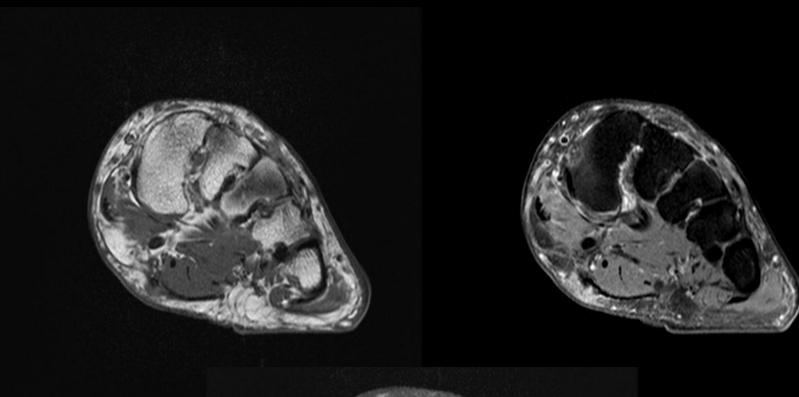

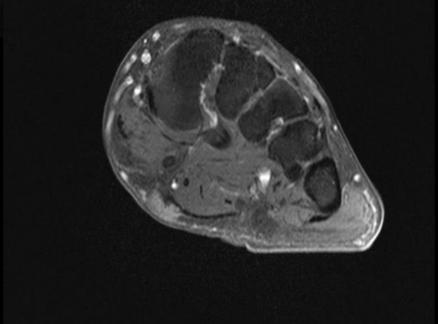

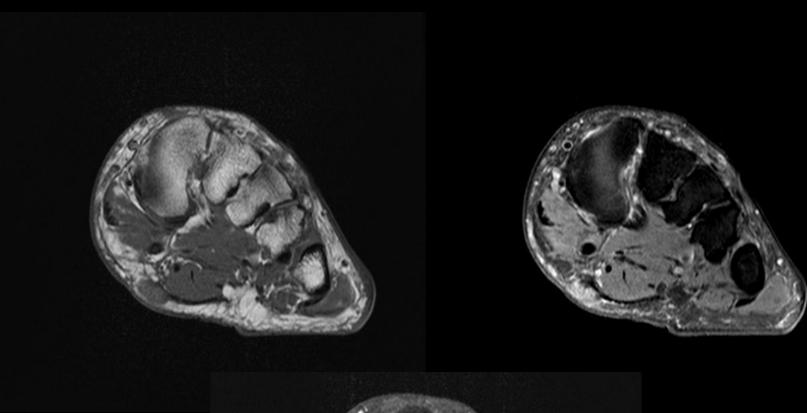

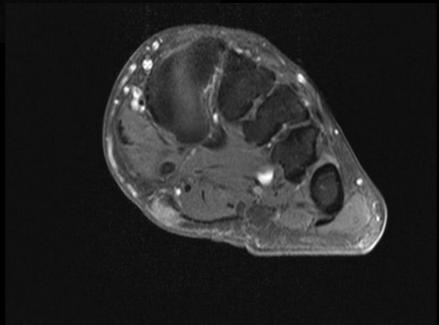

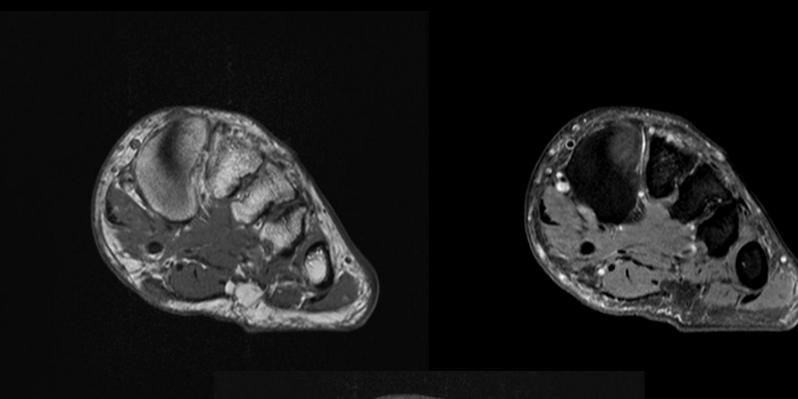

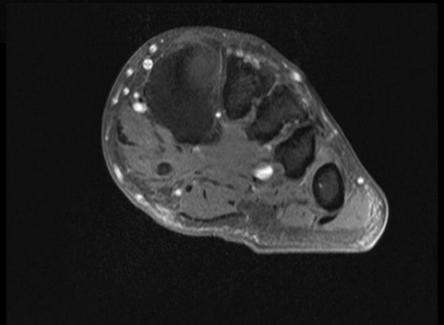

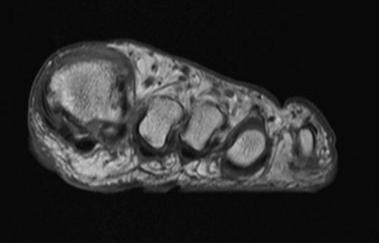

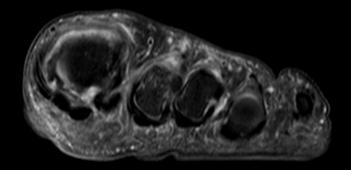

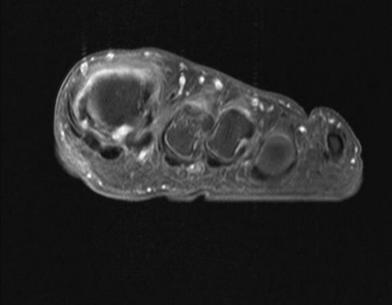

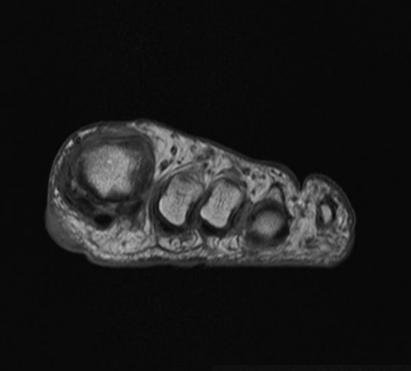

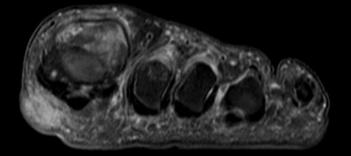

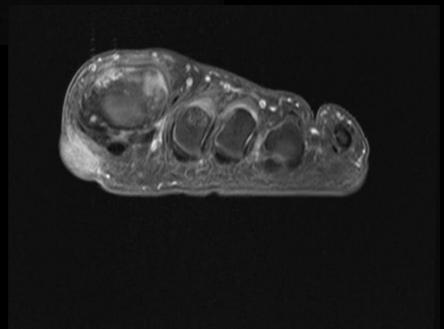

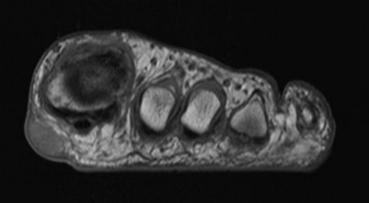

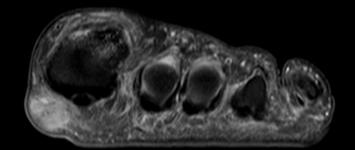

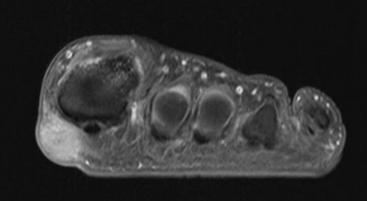

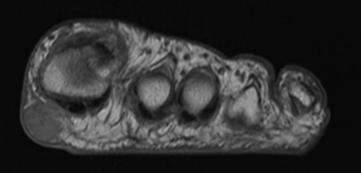

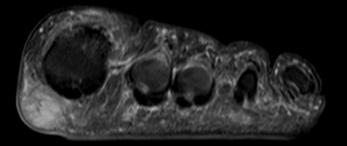

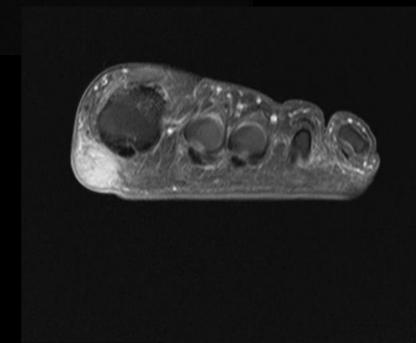

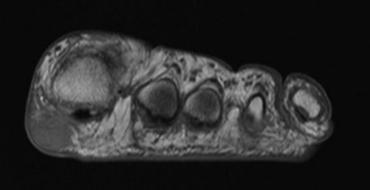

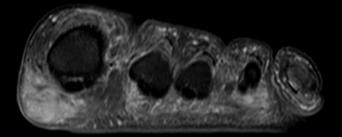

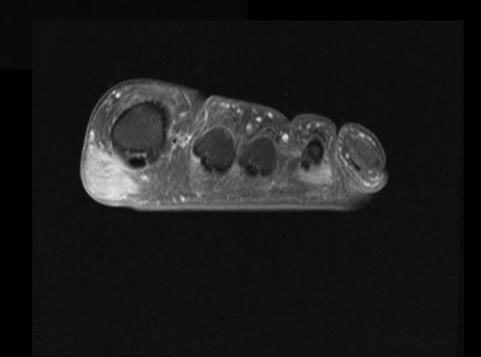

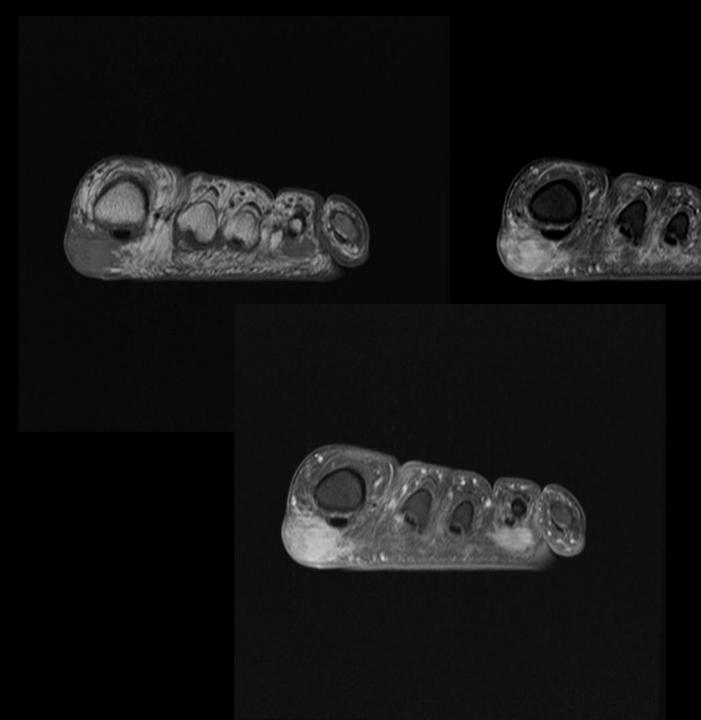

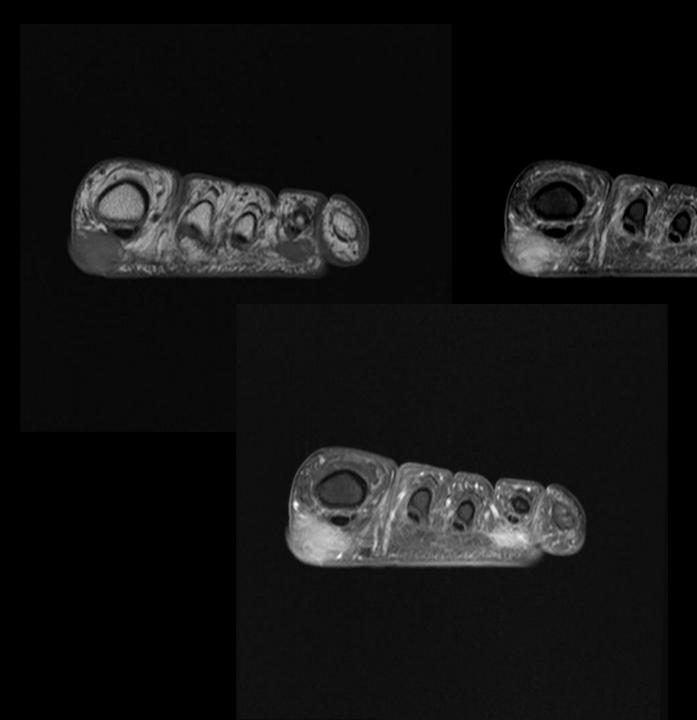

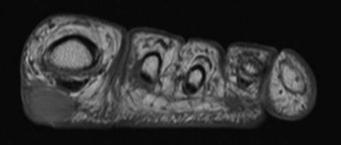

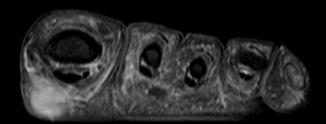

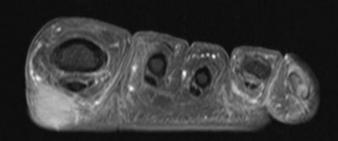

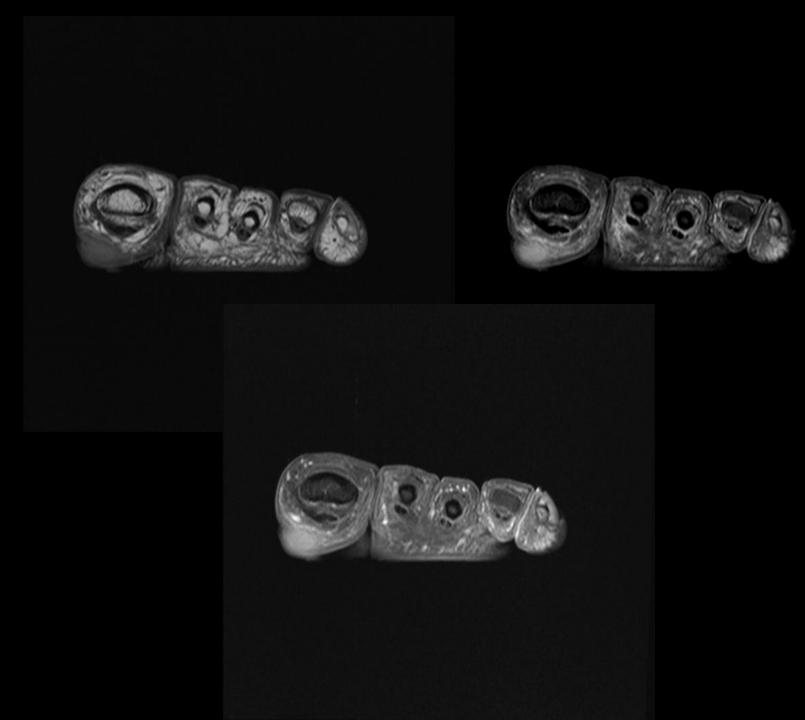

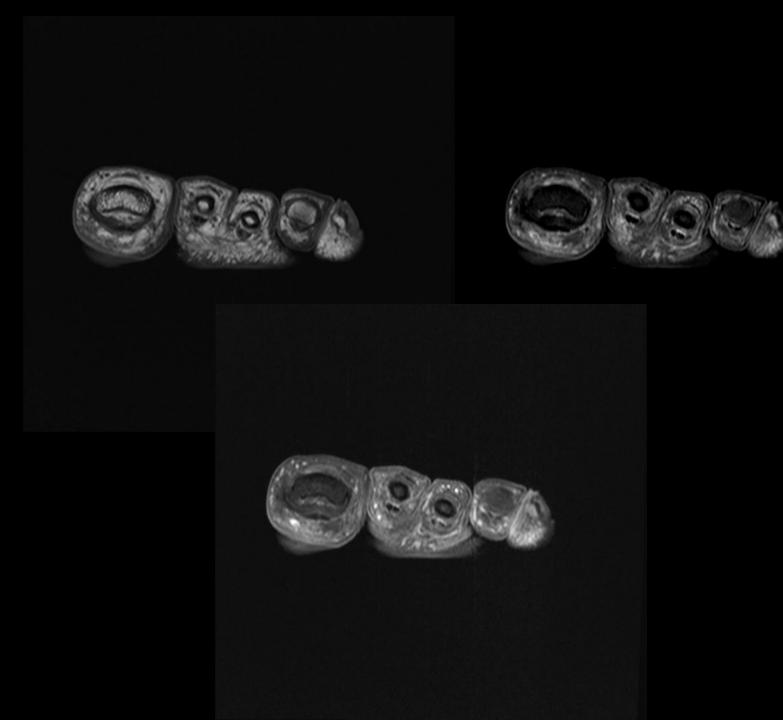

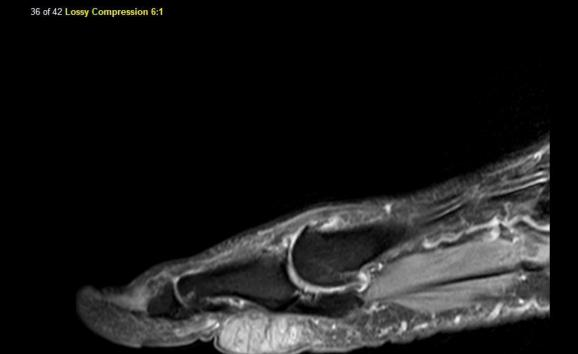

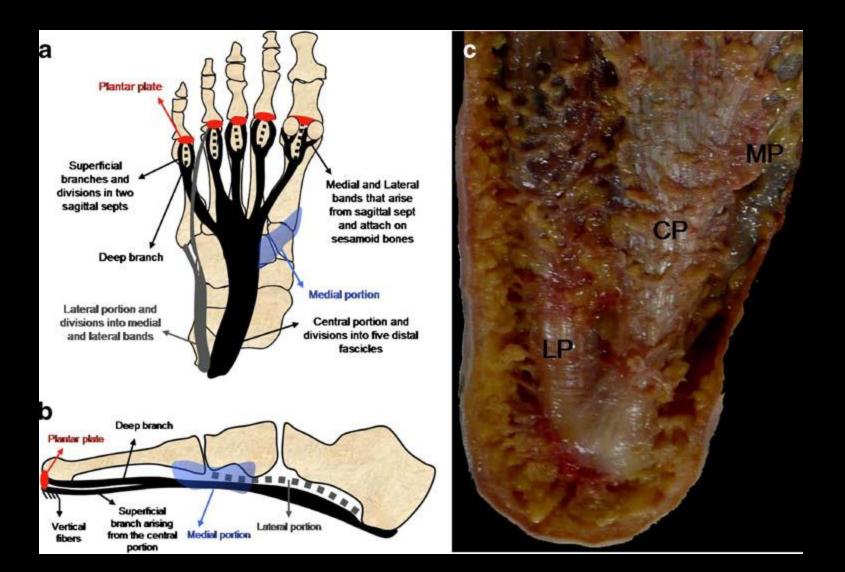

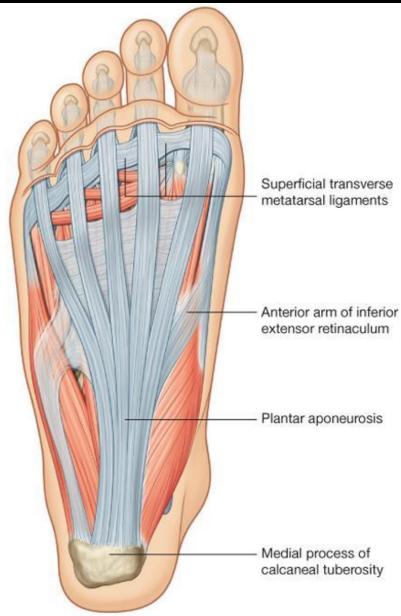

Drake: Gray's Anatomy for Students, 2nd Edition. Copyright © 2009 by Churchill Livingstone, an imprint of Elsevier, Inc. All rights reserved.

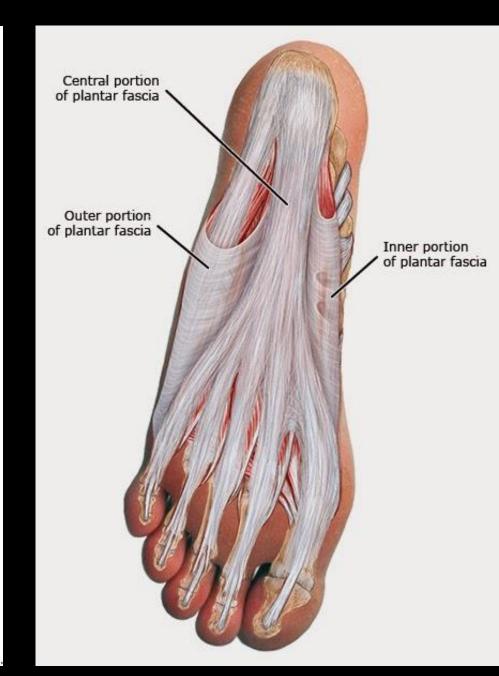

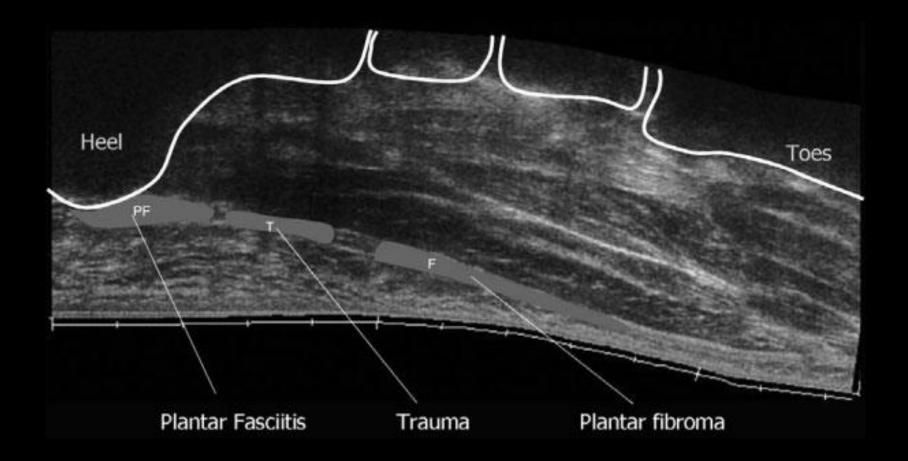

Plantar Fibroma

 Nodular lesion that blends with plantar aponeurosis usually at the central aspect of the medial plantar fascia

- Isointense to hypointense relative to skeletal muscle on T1WI and T2WI
- Variable, heterogeneous enhancement relates to degree of maturity of lesion
- \uparrow enhancement = \downarrow maturity = \uparrow recurrence rate
- Can invade muscles or neurovascular bundles

Ledderhose disease

- The precise etiology is unclear
- Trauma
- Infection
- Neuropathy
- Epilepsy?
- Biochemical and metabolic imbalance such as DM and alcoholism
 - Frozen shoulder, Dupuytren disease, and penile fibromatosis

Phenobarbital & Plantar fibroma

- Dupuytren's contracture, Ledderhose syndrome, and "frozen shoulder" attributed to chronic phenobarbital use (Schmidt, 1983).
- Development of Dupuytren's contracture
 - May occur from 3 months up to 20 years after introduction of phenobarbital therapy
 - Dose dependent
 - Will disappear in half of the cases when phenobarbital is withdrawn
- Dupuytren's disease predominantly affects older men of northern European descent with a M/F of 6/1

Plantar Fibromatosis Surgical Staging

 Sammarco et al described a staging system(I-IV), which depends on the extent of plantar fascia involvement, the presence of skin adherence, and the depth of the tumor.

TUMOR STAGING SYSTEM FOR PLANTAR FIBROMATO	
umor	Grade Description
I	Focal disease isolated to a small area on the media and/or central aspect of the fascia No adherence to the skin No deep extension to the flexor sheath
II	Multifocal disease, with or without proximal or distal extension No adherence to the skin No deep extension to the flexor sheath
III	Multifocal disease, with or without proximal or distal extension Either adherence to the skin or deep extension to the flexor sheath
IV	Multifocal disease, with or without proximal or distal extension Adherence to the skin and deep extension to the flexor sheath

- Sammarco, G. James, and Peter G. Mangone. "Classification and treatment of plantar fibromatosis." Foot & Ankle International 21.7 (2000): 563-569.
- Strzelczyk, Adam, et al. "Continuous phenobarbital treatment leads to recurrent plantar fibromatosis." *Epilepsia* 49.11 (2008): 1965-1968.
- Schmidt, D. "Connective tissue disorders induced by antiepileptic drugs." Chronic Toxicity of Antiepileptic Drugs (1983): 115-124.
- Ralph DJ, Hughes TH, Lees WR, Pryor JP. Pre-operative Assessment of Peyronie's Disease Using Colour Doppler Sonography. British Journal of Urology 1992;69:629-632. PMID: 1638347