

57 yo M with right shoulder pain and stiffness

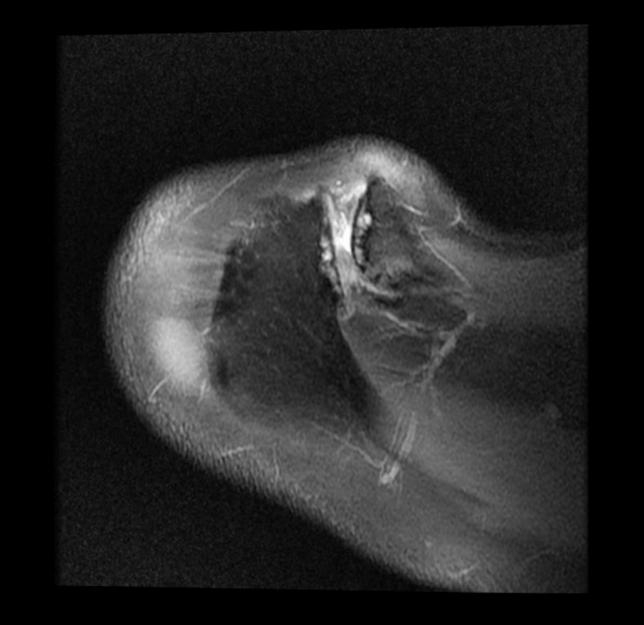

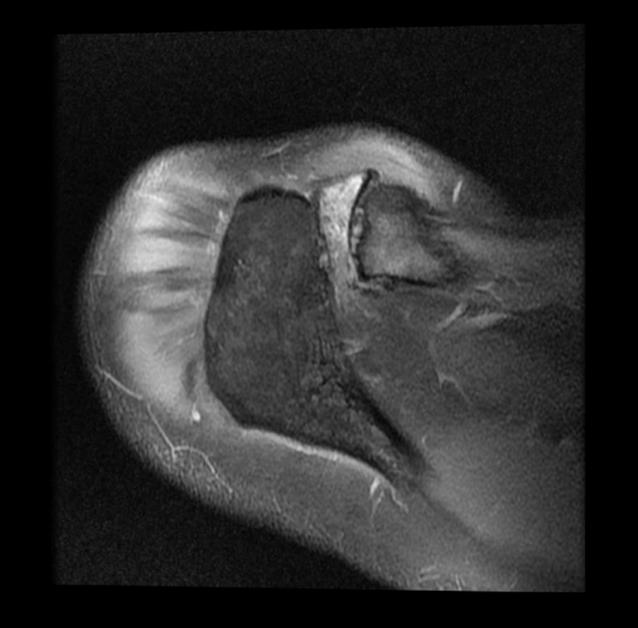

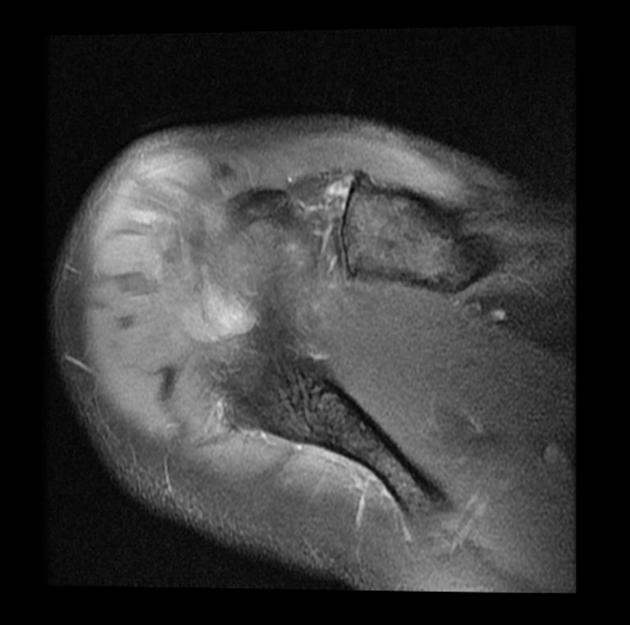

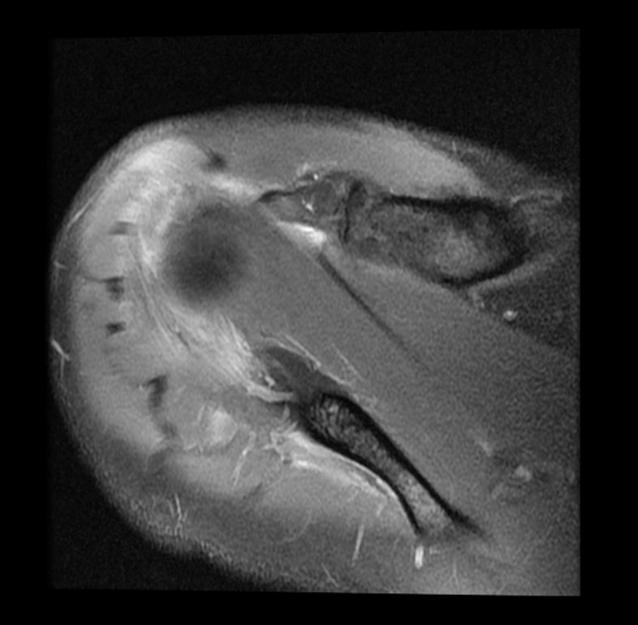

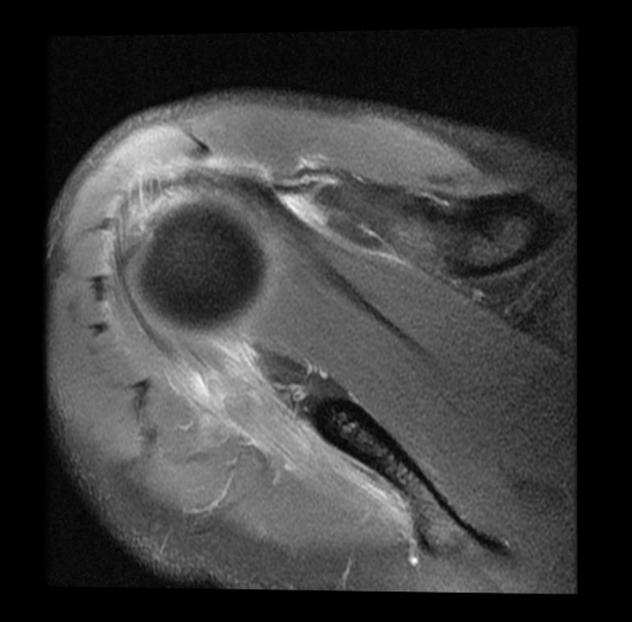

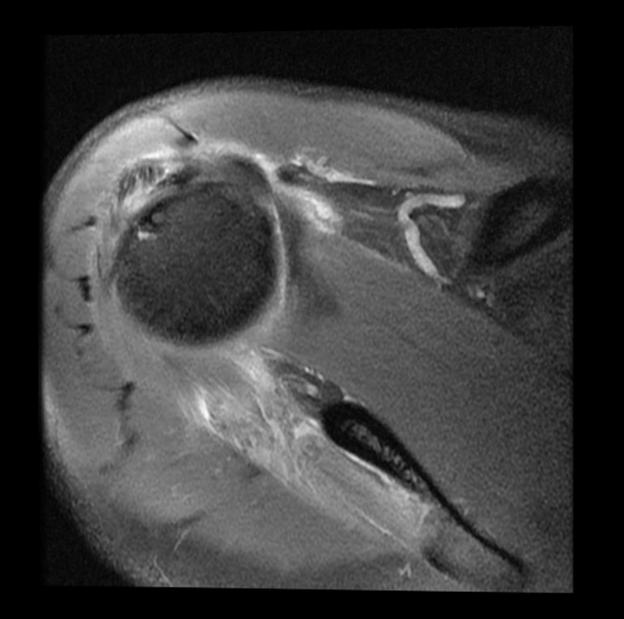

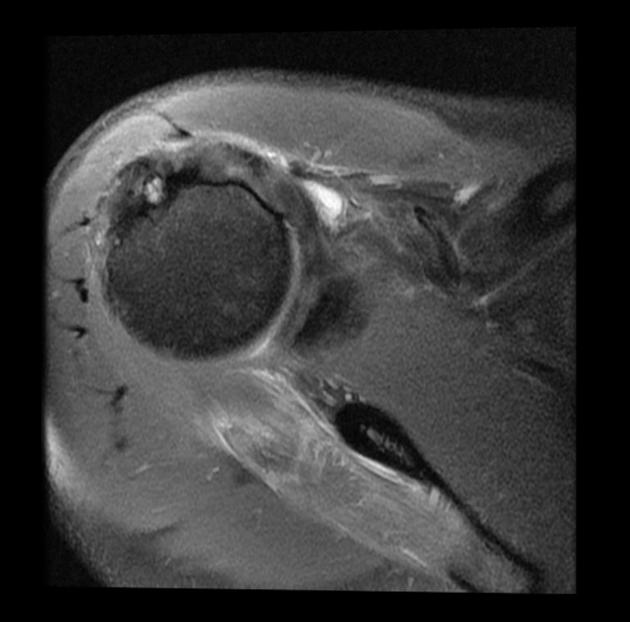

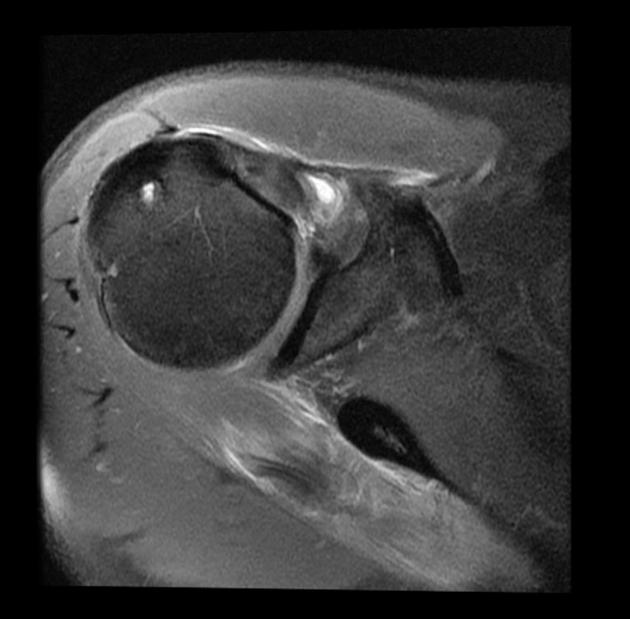

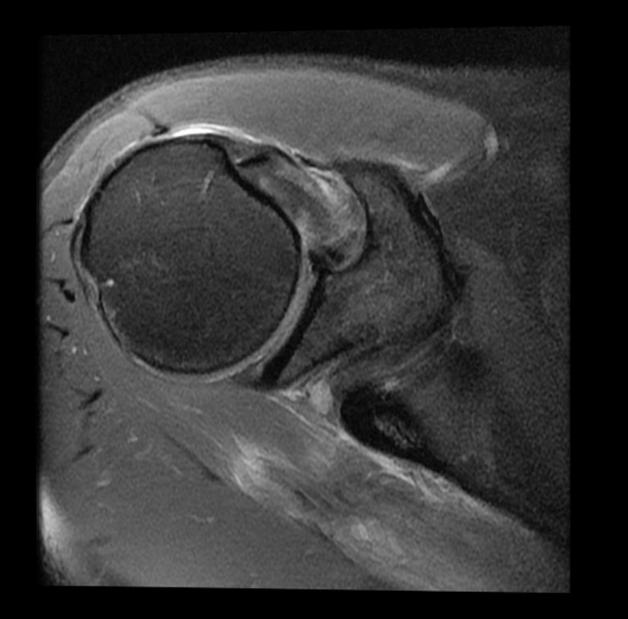

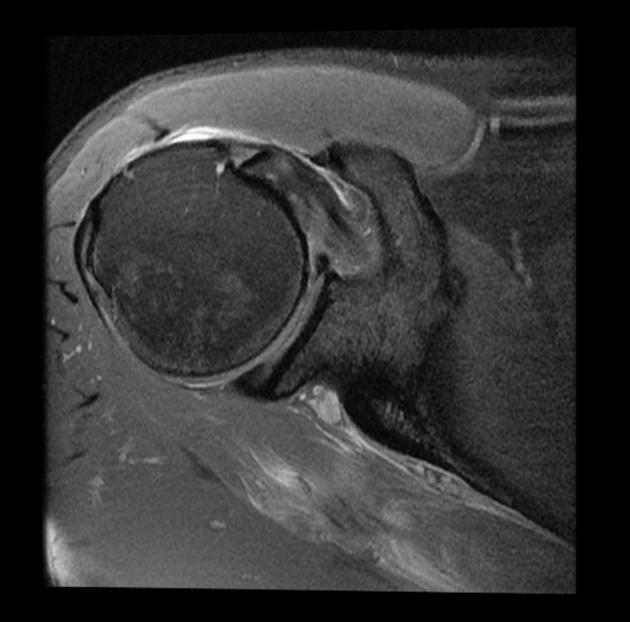

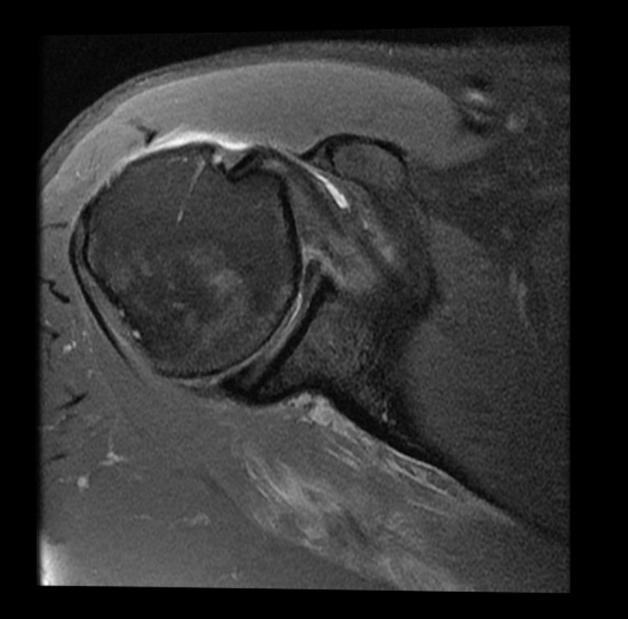

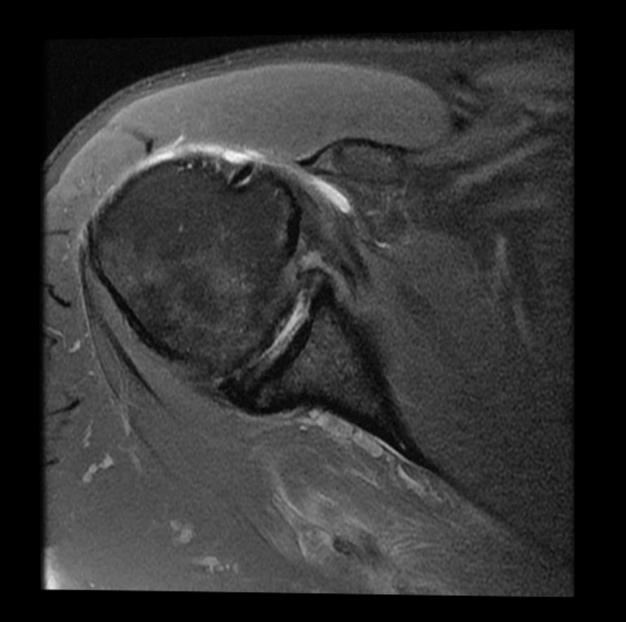

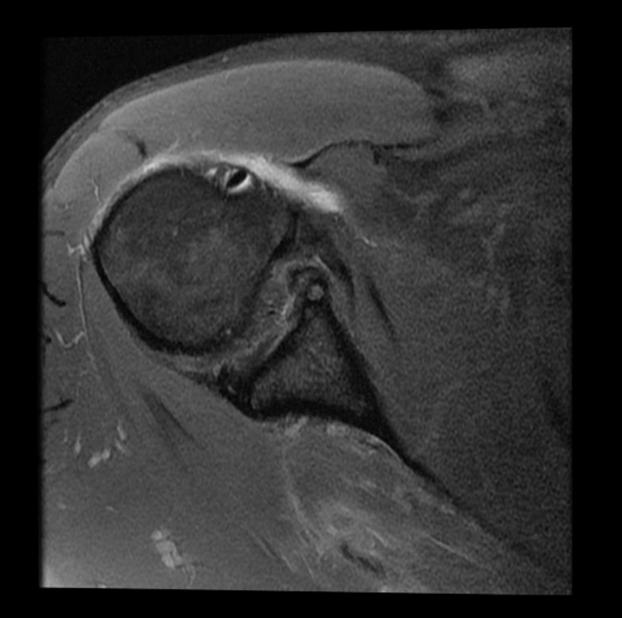

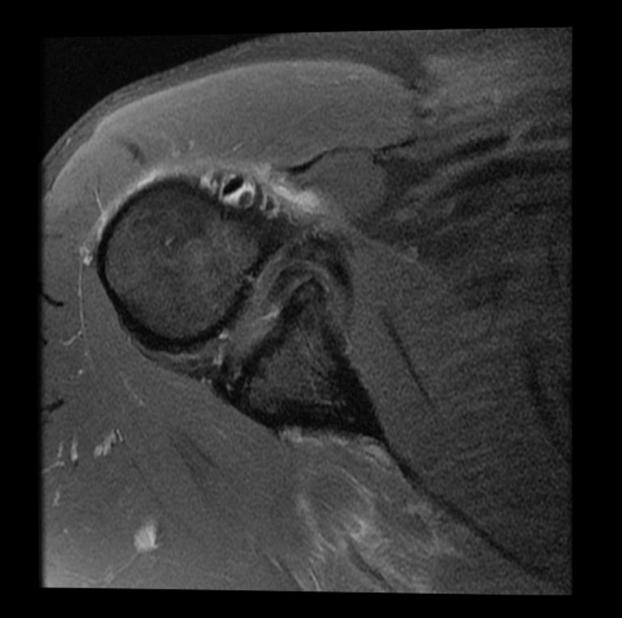

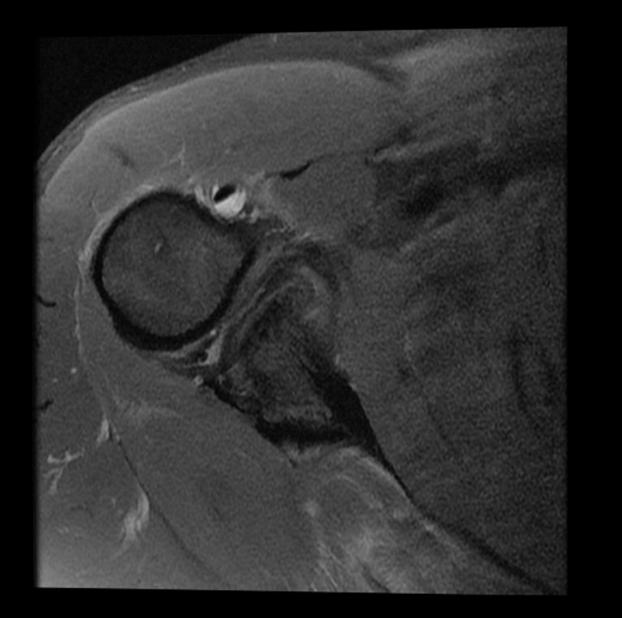

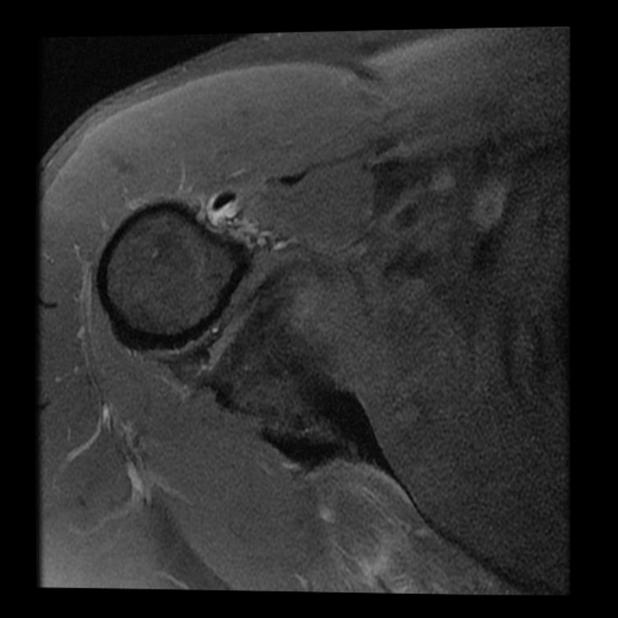

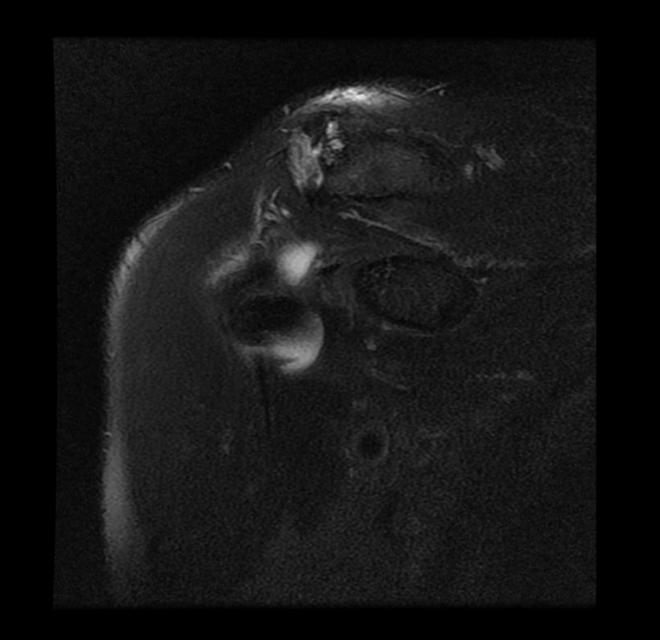

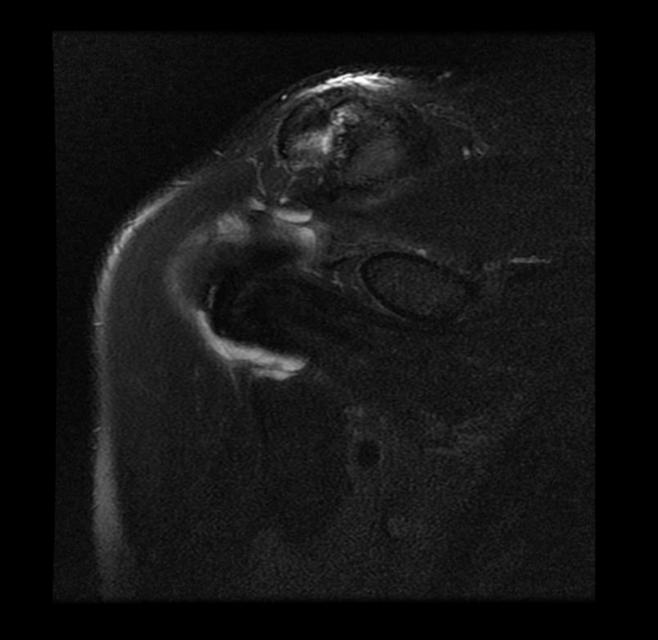

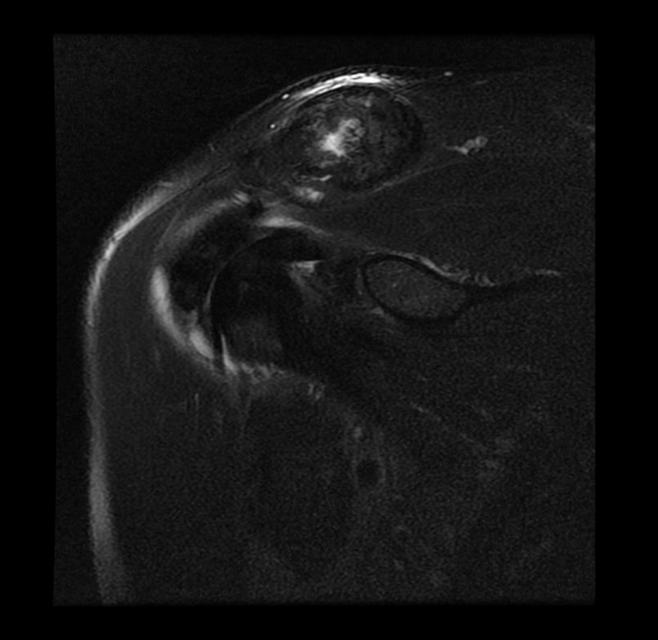

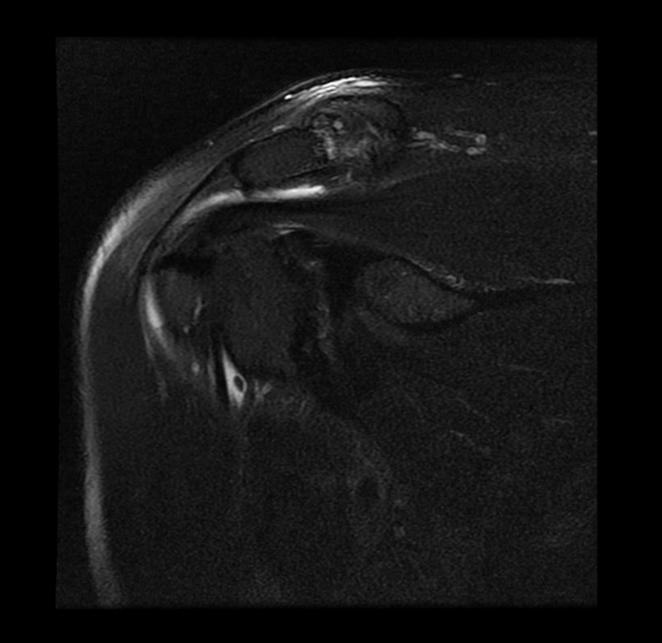

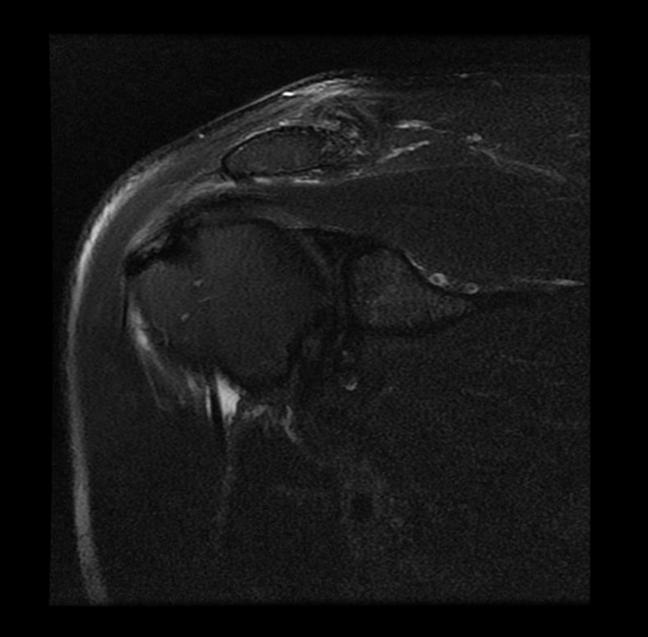

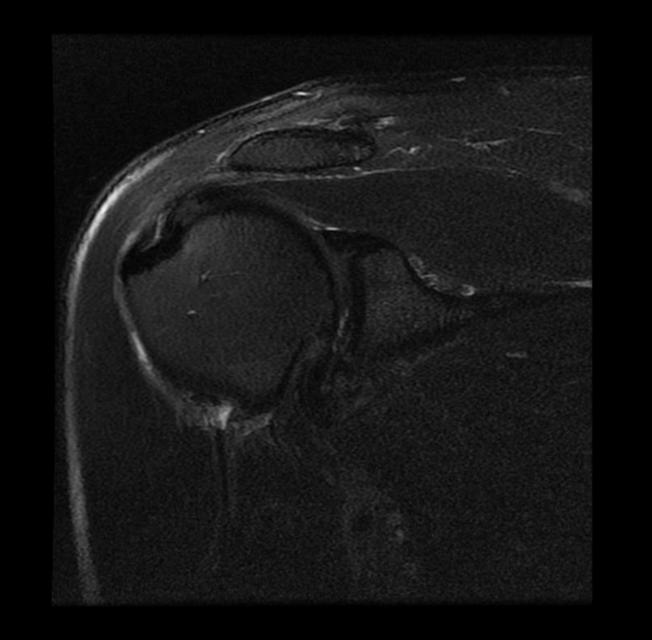

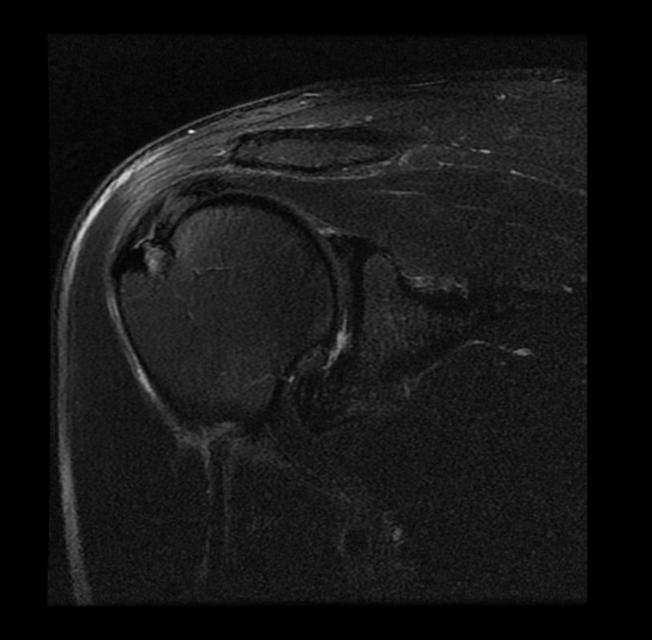

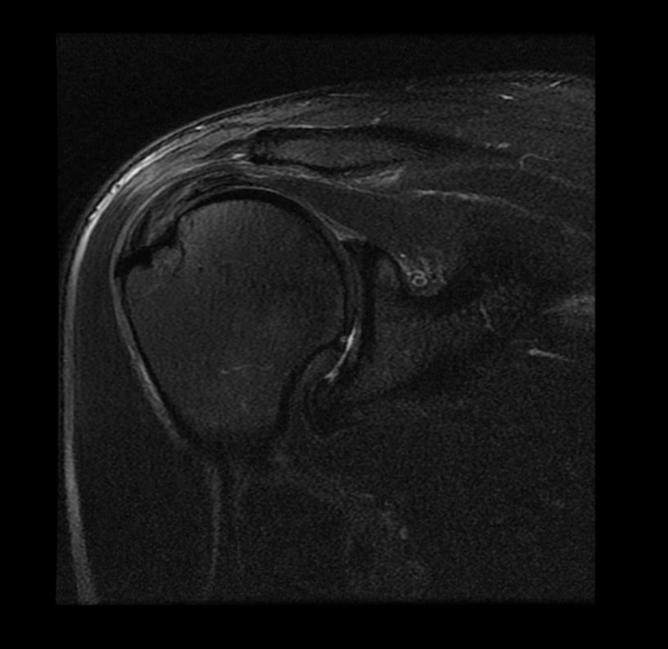

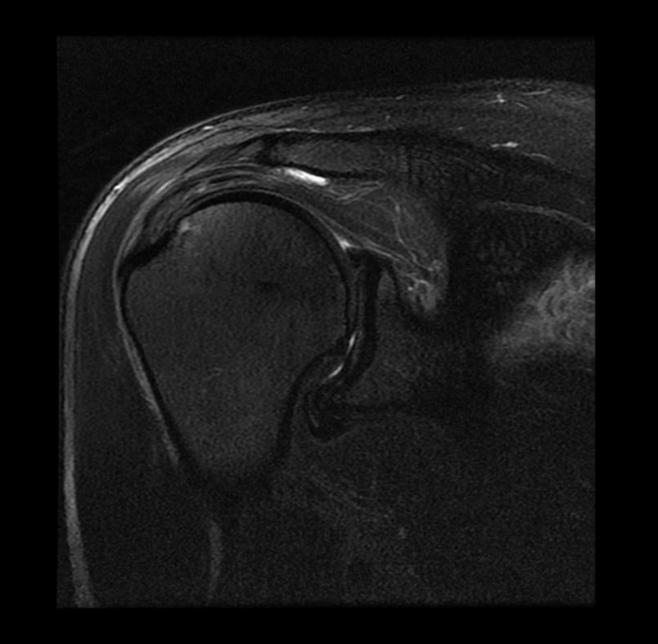

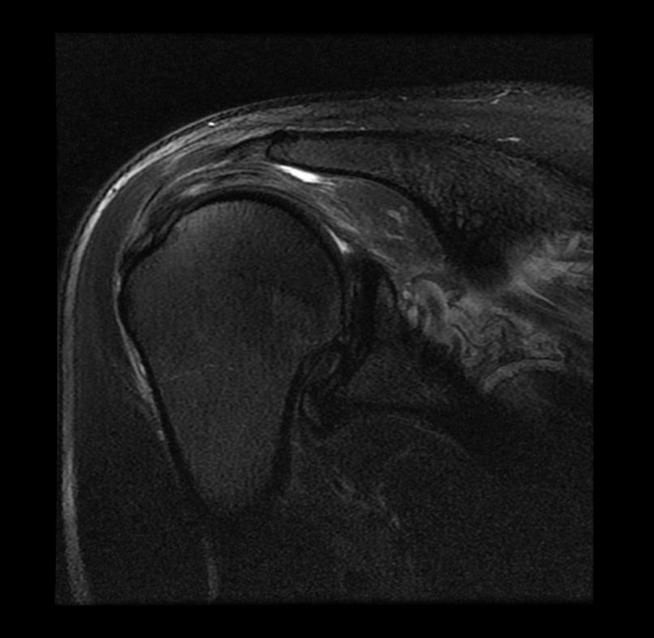

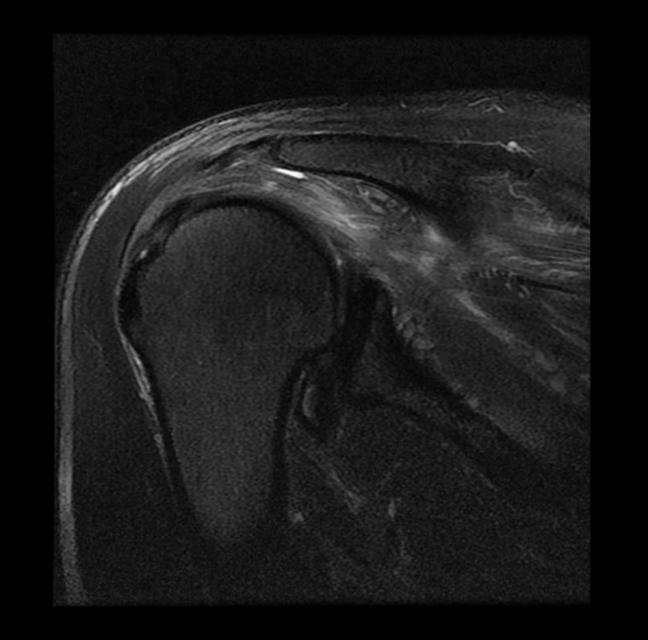

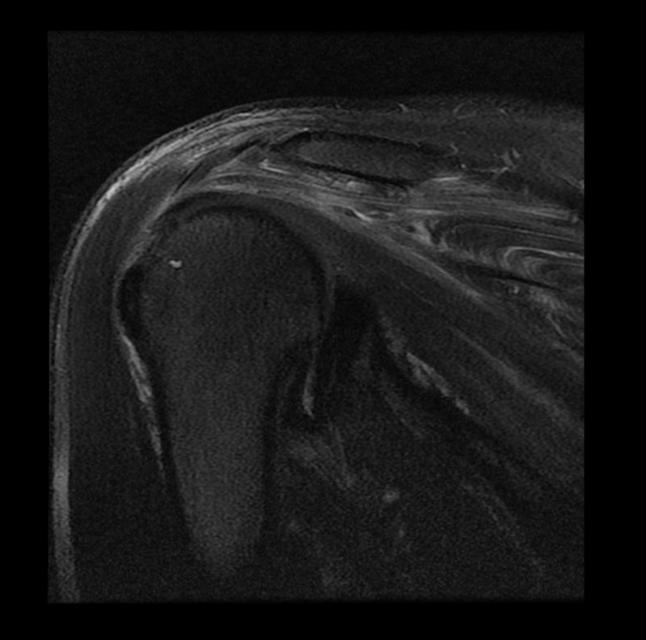

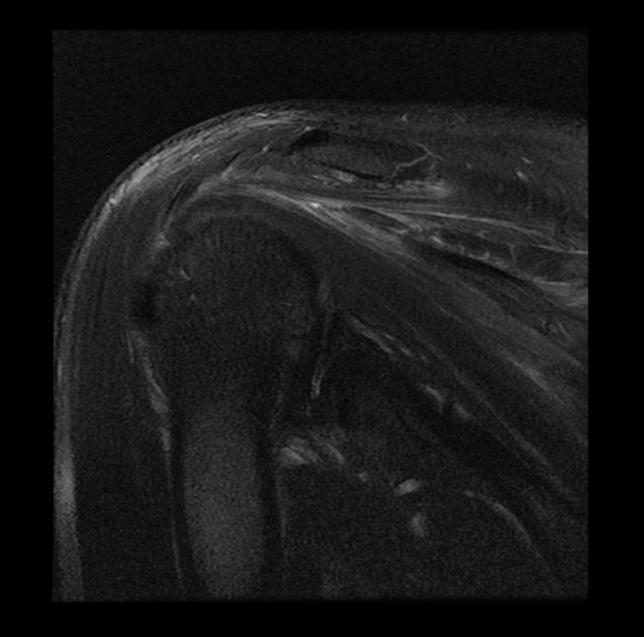

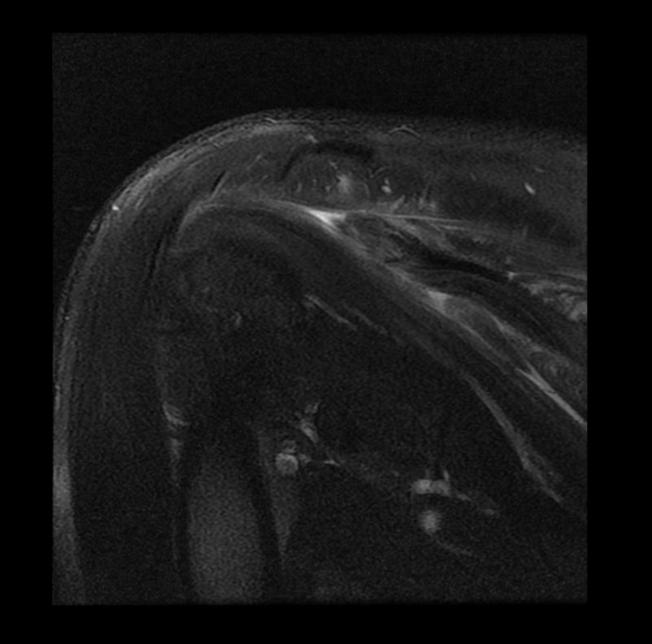

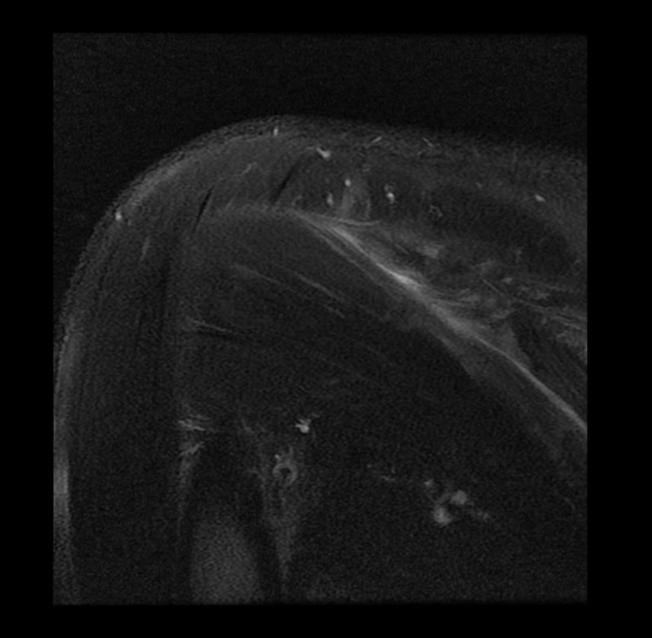

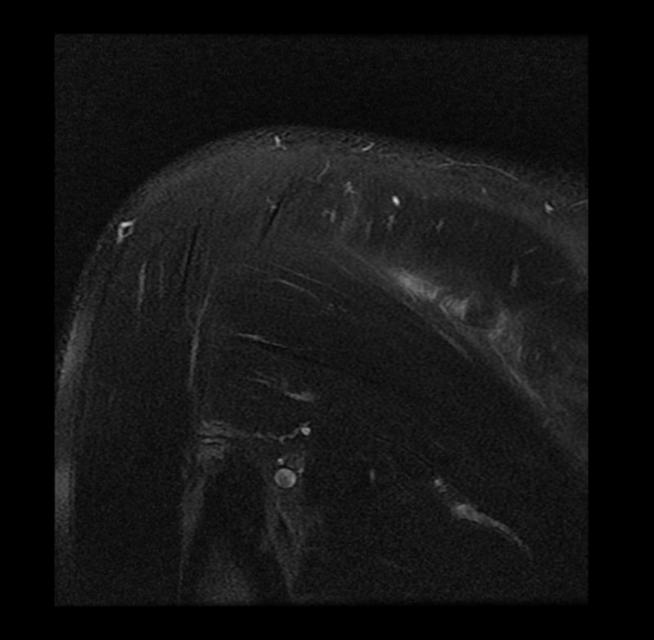

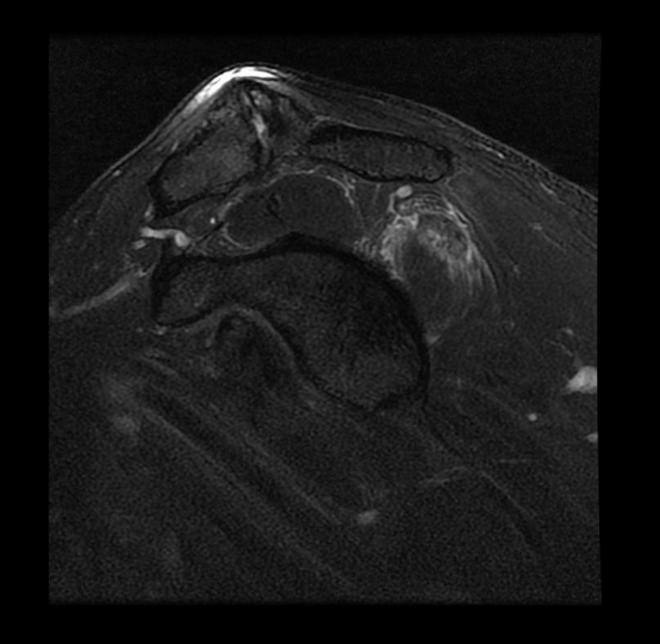

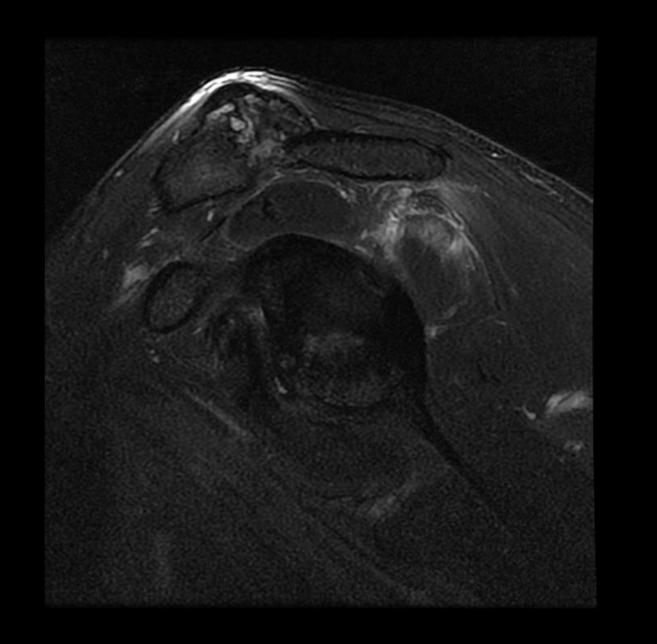

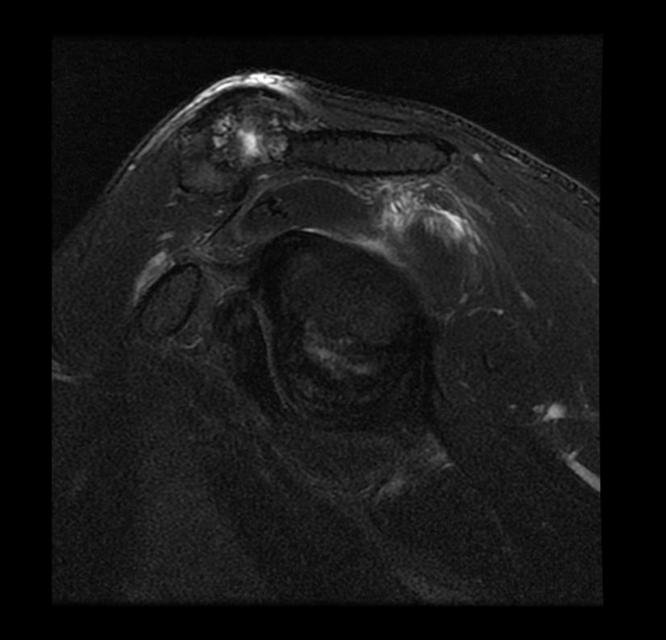

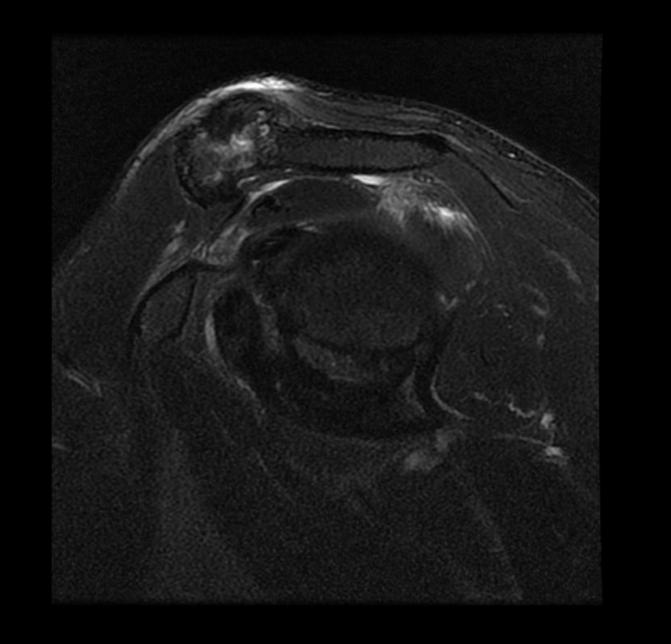

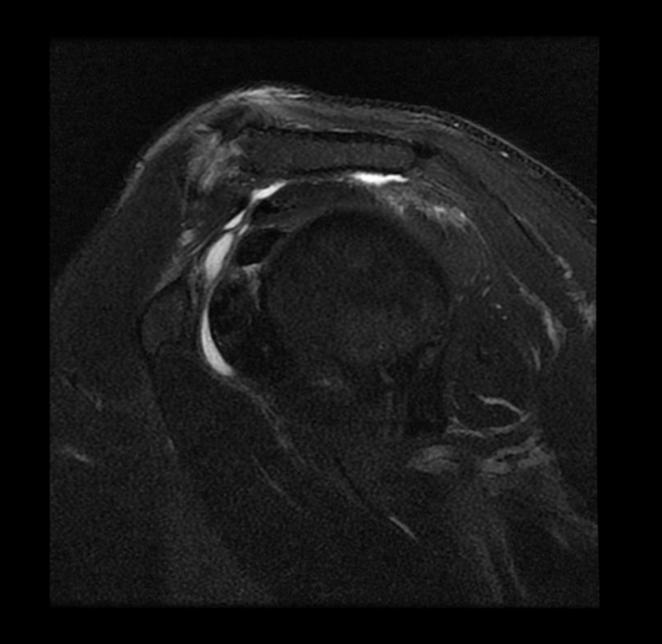

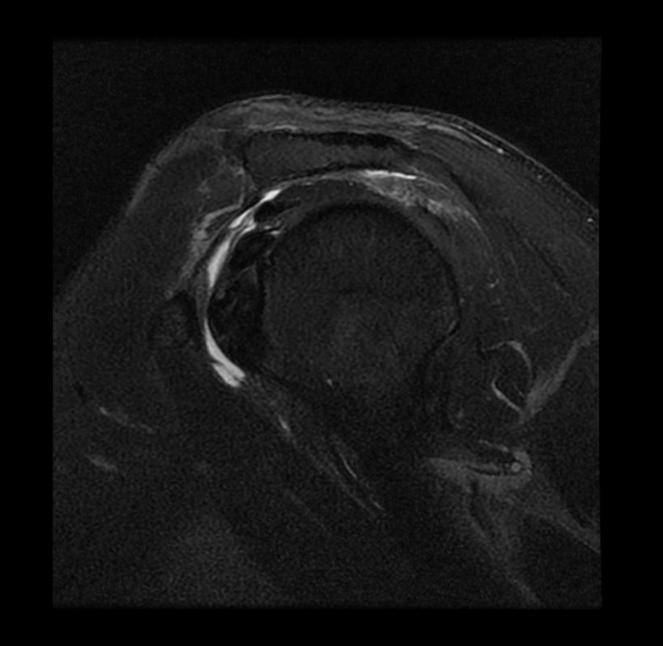

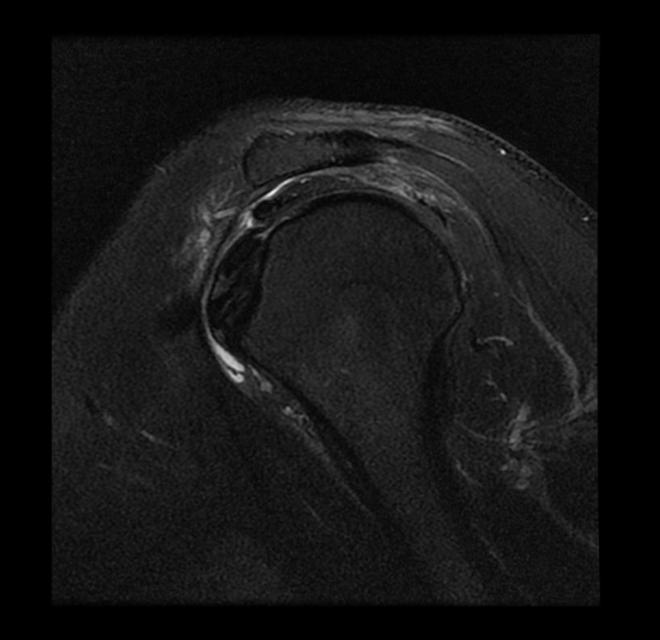

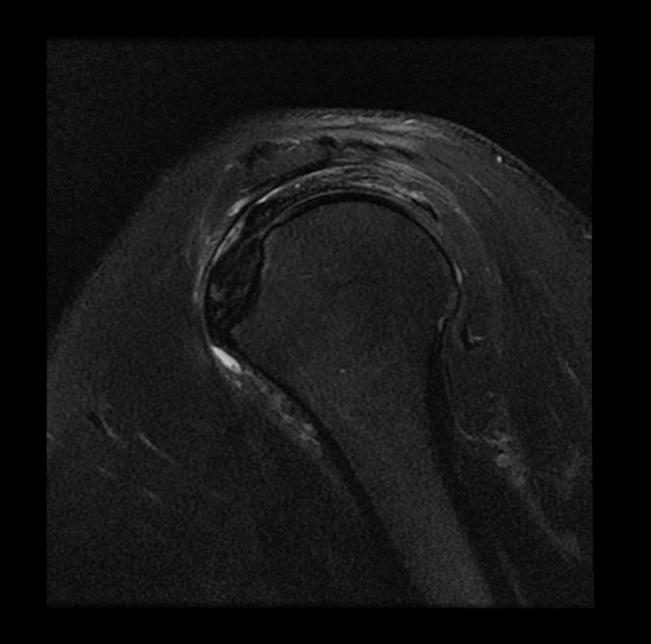

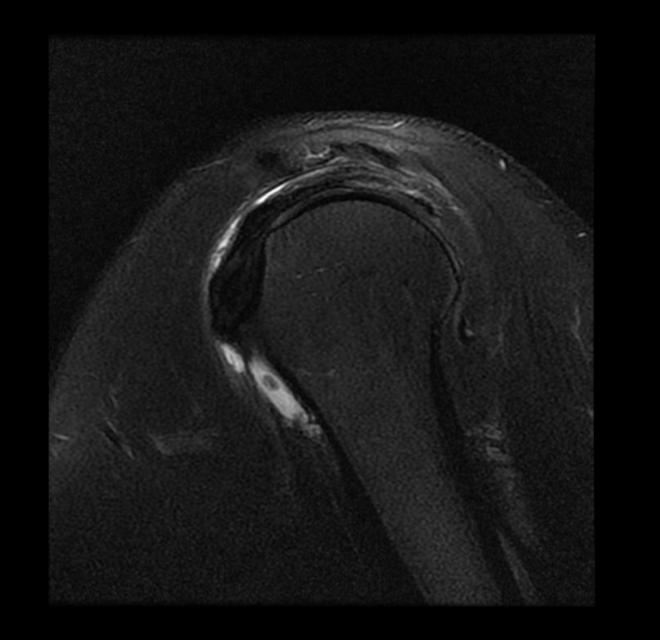

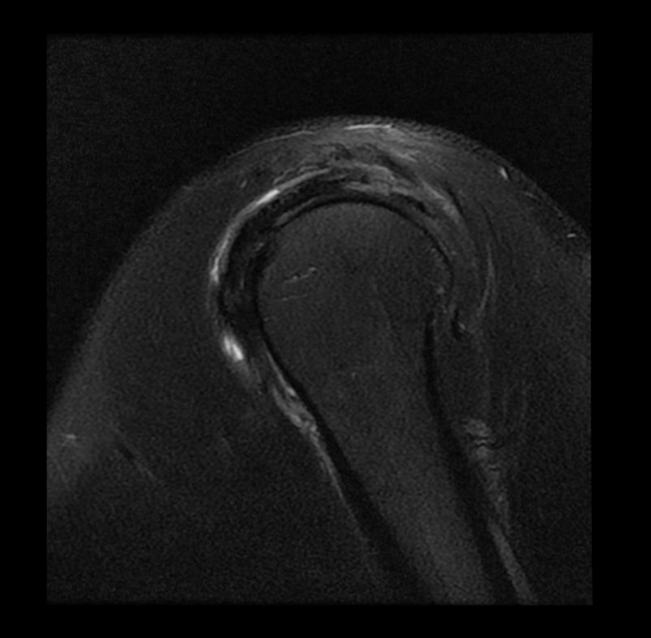

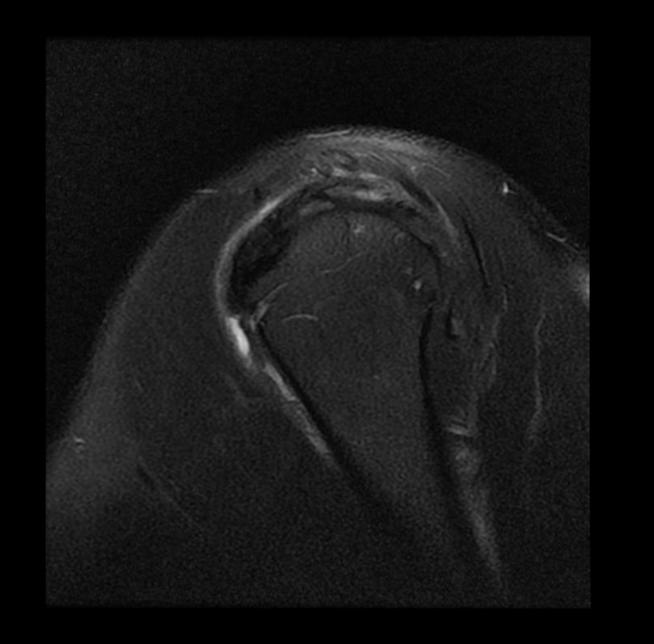

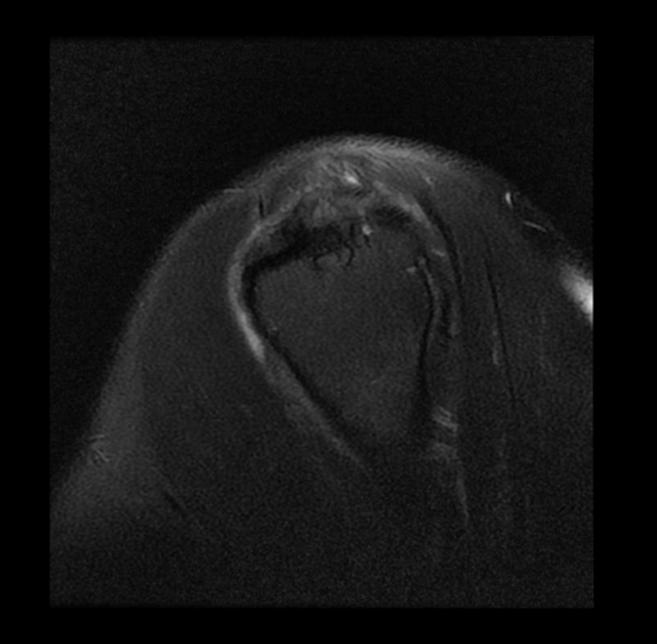

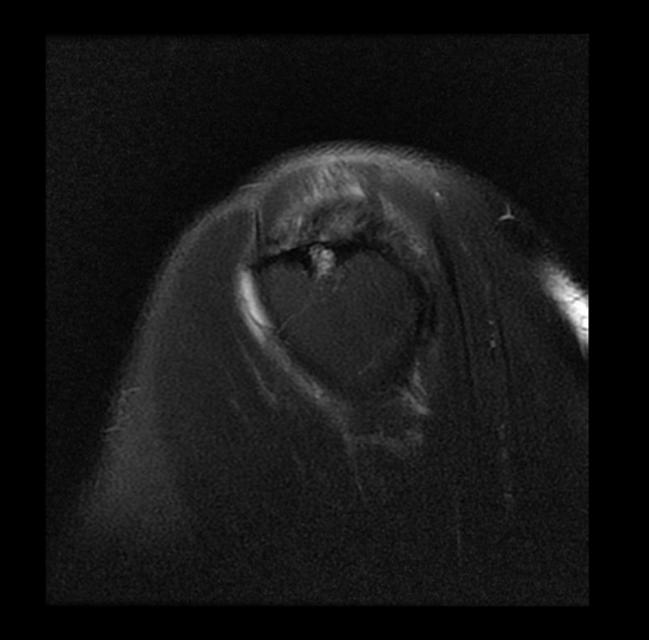

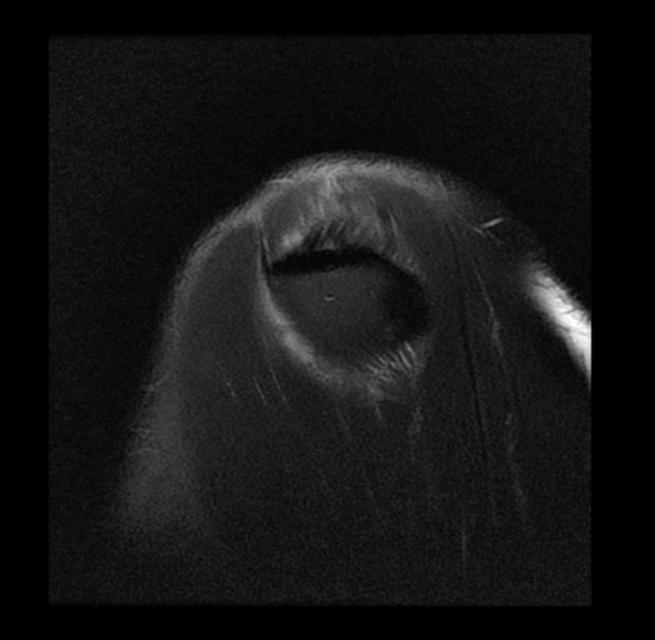

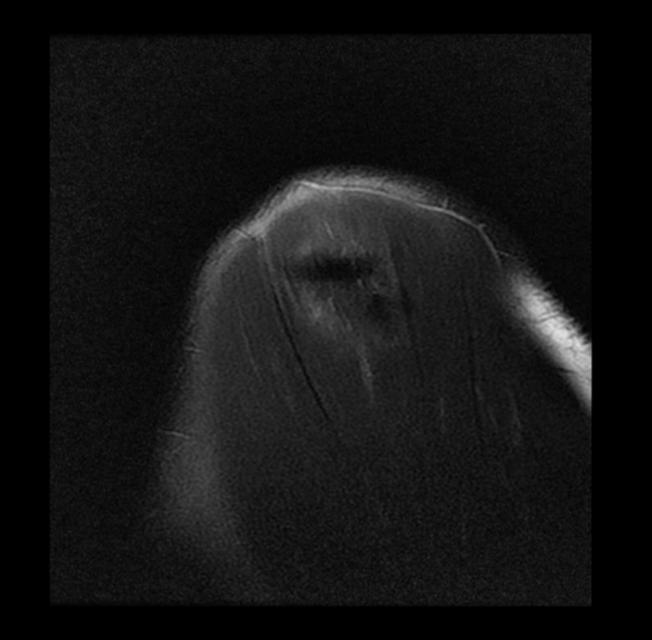

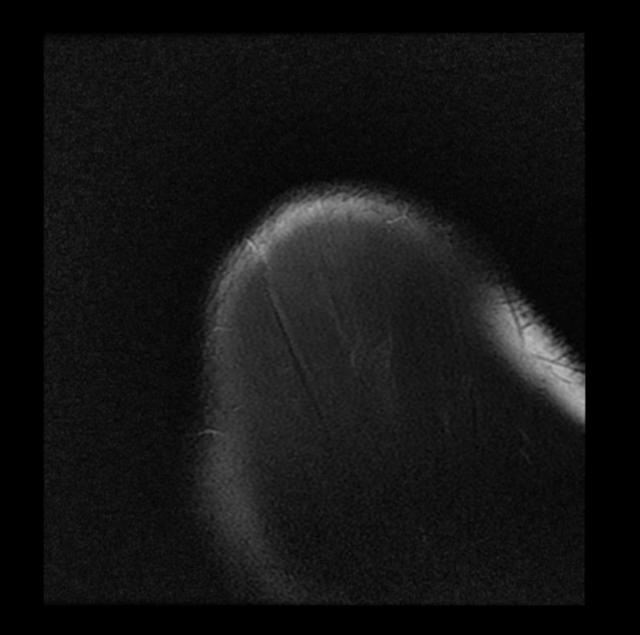

Pertinent observations

- Interstitial tear of infraspinatus at myotendinous junction with medial retraction of torn fibers.
- Extensive adjacent muscle edema.
- Intact infraspinatus footprint.
- Intact bursal and articular fibers.

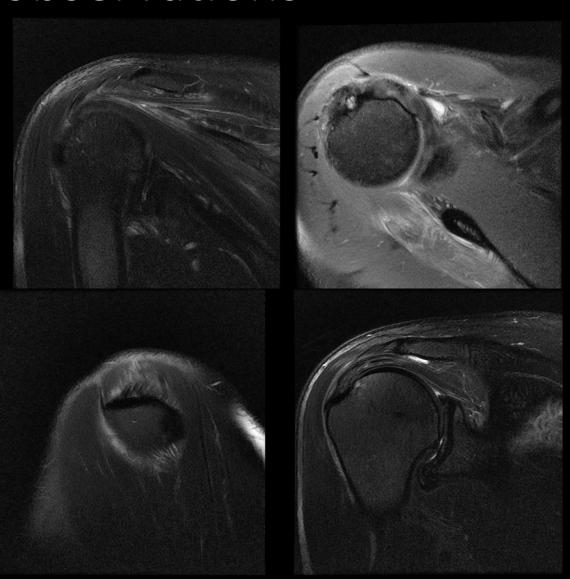

Novel lesion of the infraspinatus

Anatomy of the infraspinatus

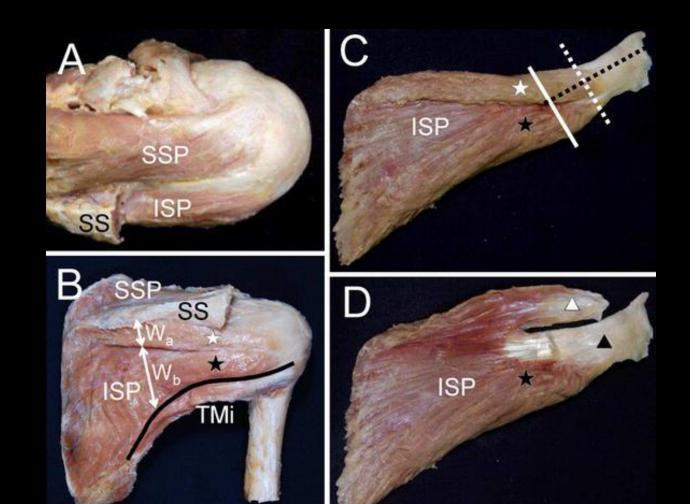

The infraspinatus is composed of the transverse part (white star) and the oblique part (black star).

The oblique part is made up of a thick and long tendinous portion (black triangle), which inserts on the greater tuberosity

The transverse part has only a thin and short tendinous membrane (white triangle), which attaches to the tendinous portion of the oblique part.

Innervation of the infraspinatus

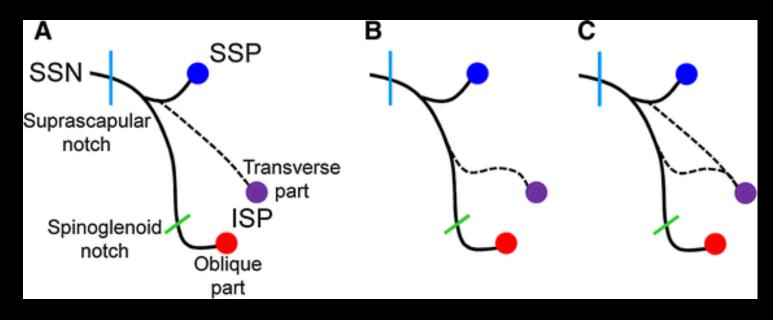

Innervation by branches of the suprascapular nerve

- A. Branches arose from branches to the supraspinatus muscle (type 1).
- B. Branches arose from branches to the infraspinatus muscle (type 2).
- C. Branches arose from branches to the supraspinatus muscle and infraspinatus muscle (type 3).

Novel lesion of the infraspinatus

- Myotendinous junction tears frequently occur in the setting of pre-existing structural abnormality as a result of an indirect mechanism such as sudden muscular contraction against resistance, rather than being the consequence of direct trauma.
- Infraspinatus is more prone to delaminating-type tears due to bipennate anatomy.
- Majority of cases will progress to atrophy of the infraspinatus.
- Surgical repair not shown to prevent progression to fatty atrophy, but early diagnosis and tendon repair may restore muscle tension and prevent complete functional muscle loss.

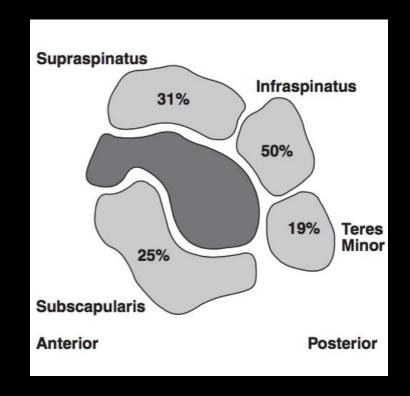

Novel lesion of the infraspinatus

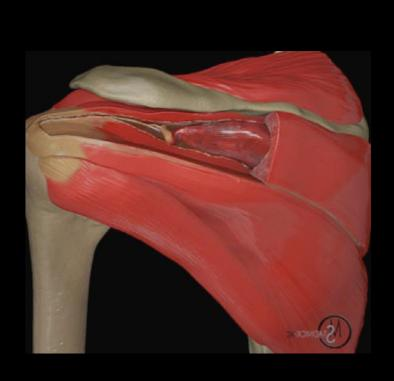

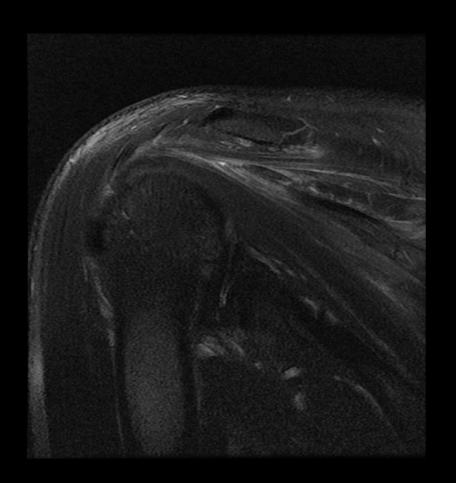

References

- Lunn JV, et al. A novel lesion of the infraspinatus, characterized by musculotendinous disruption, edema, and late fatty infiltration. J Shoulder Elbow Surg. 2008;17(4):546-553.
- Walch G, et al. Musculotendinous infraspinatus ruptures: an overview. Orthopaedics & Traumatology: Surgery & Research. 2009;95:463-470.
- Taneja, AK. MRI findings of rotator cuff myotendinous junction injury. AJR. 2014;203:406-411.
- Huang, B, Chang, E. Infraspinatus Tendon Tears with an Intact Footprint: Imaging Features and Anatomic and Clinical Relevance. Radiological Society of North America 2014 Scientific Assembly and Annual Meeting, Chicago IL. http://archive.rsna.org/2014/14010099.html Accessed October 13, 2016.
- http://radsource.us/rotator-cuff-pitfalls/ Accessed October 13, 2016.
- Kato A, Nimura A, Yamaguchi K, et al. An anatomical study of the transverse part of the infraspinatus that is closely related with the supraspinatus muscle. Surg Radiol Anat. 2012;34:257.