# Kienböck Disease (Lunatomalacia)

Orrin Franko, M.D.

R1 - Resident Physician
UC San Diego Medical Center

#### Kienböck Disease

- Avascular necrosis of lunate
- ► Unknown cause
  - Men; age 20-40
  - Dominant hand
  - Unilateral
  - Manual labor
  - 75% preceded by trauma

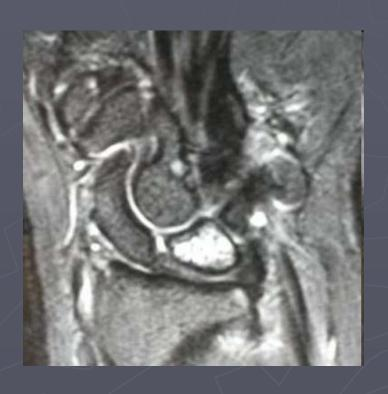

### Etiology

- ► Microfractures → vascular compromise
- Repetitive compressive loading
- Compression of lunate
  - Between capitate and distal radius

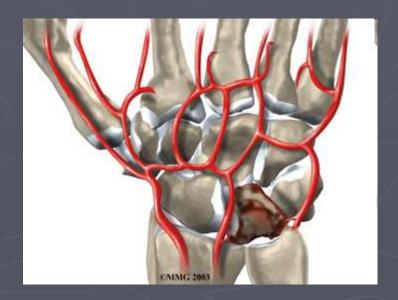

#### Risk Factors

► Negative ulnar variance

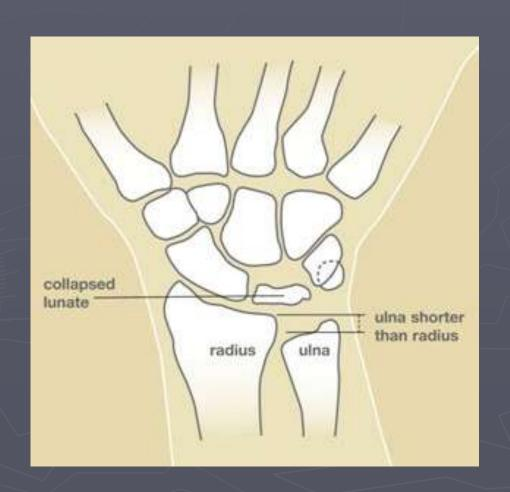

#### Clinical Manifestations

- ► Wrist pain → forearm
- Stiffness, tenderness, swelling over lunate
- Pain with passive dorsiflexion of middle finger

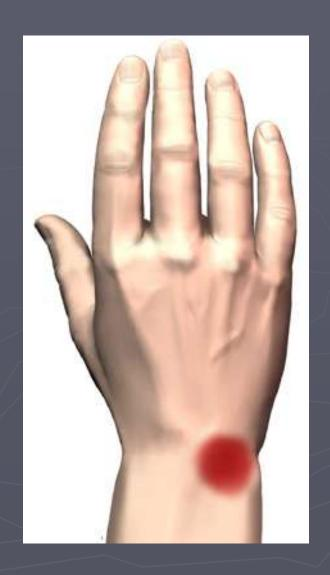

### Radiographic Findings

- Sclerosis of lunate
  - May include negative ulnar variance
- ▶ Loss of height → fragmentation
- ► Further collapse → carpal instability
  - Degenerative joint changes, lunate cysts
- ▶ Involvement of entire wrist

#### Classification

#### CLASSIFICATION OF KIENBOCK DISEASE

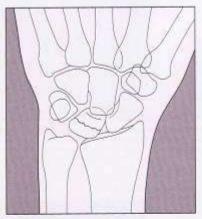

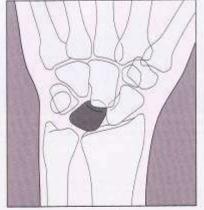

Stage I

Stage II

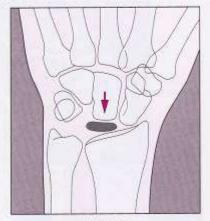

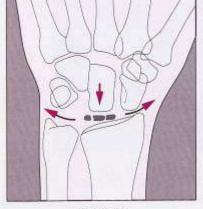

Stage III

Stage IV

- Lichtman's Radiographic Classification
  - Stage 1: Normal architecture, evidence of linear or compression fracture
  - Stage 2: Definite density changes in lunate
  - Stage 3: Collapse of lunate
    - ➤ 3A: Without fixed scaphoid rotation
    - ▶ 3B: With fixed scaphoid rotation
  - Stage 4: Generalized degenerative changes in carpus



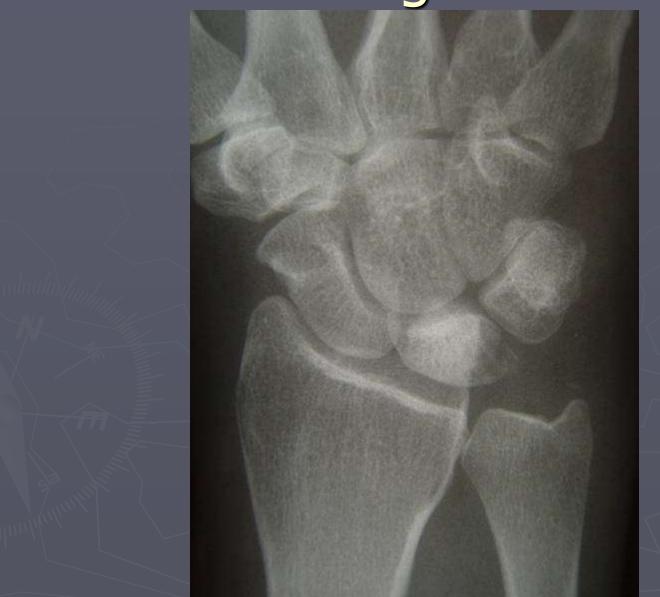

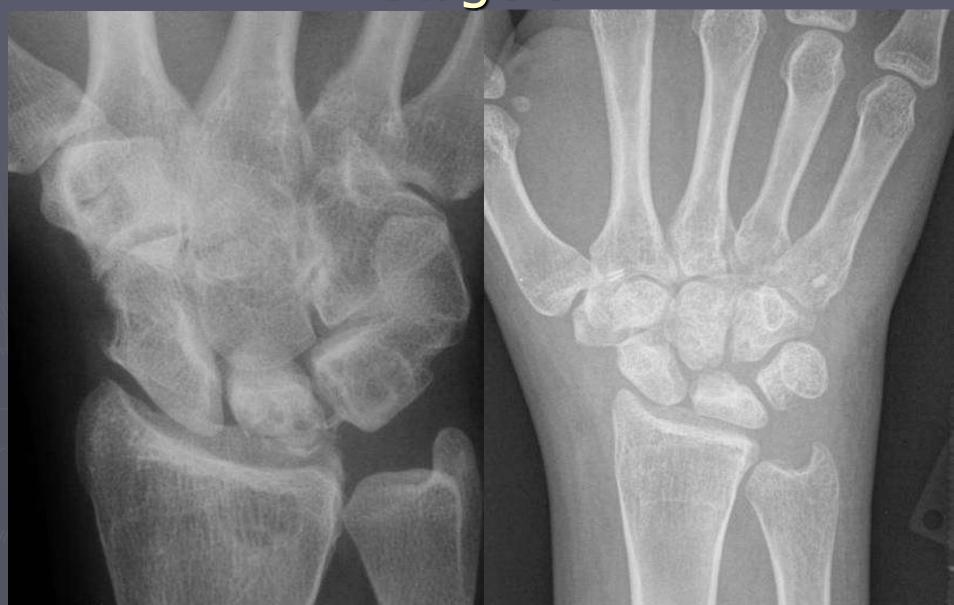

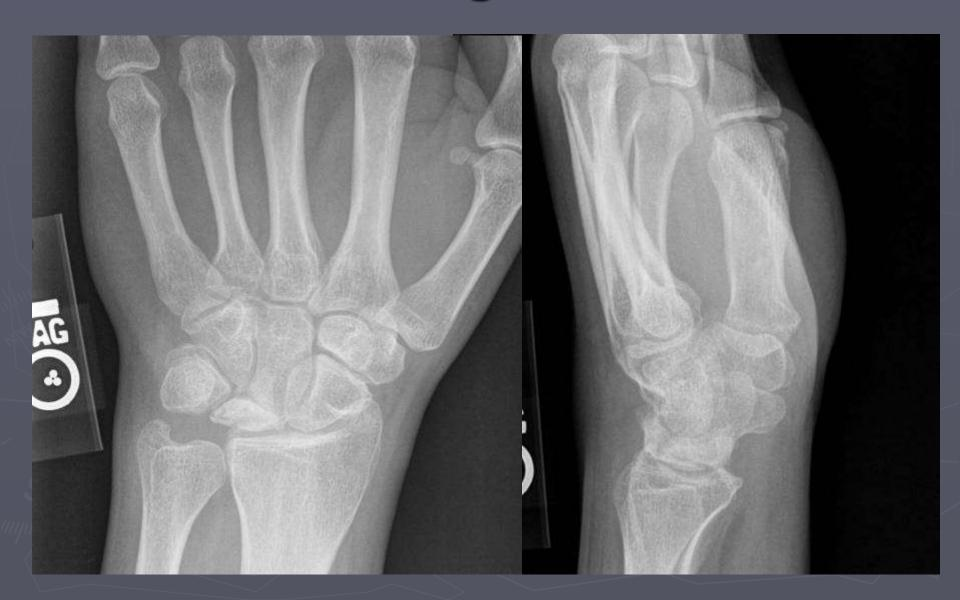

### "Broken Canoe" Sign

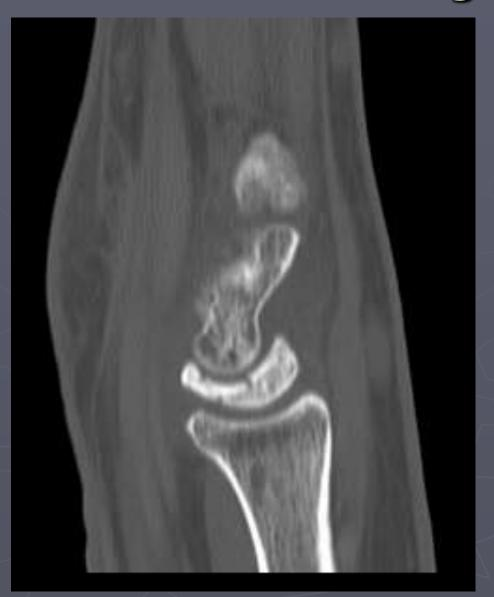

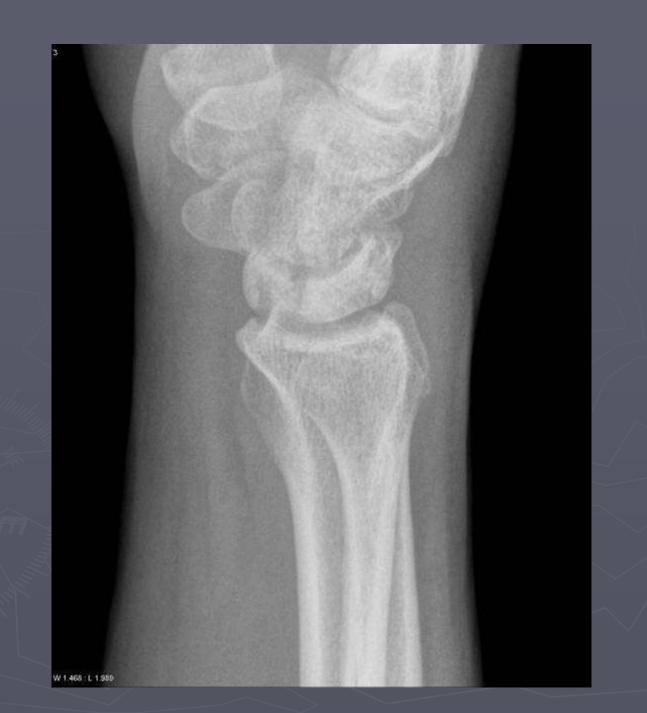

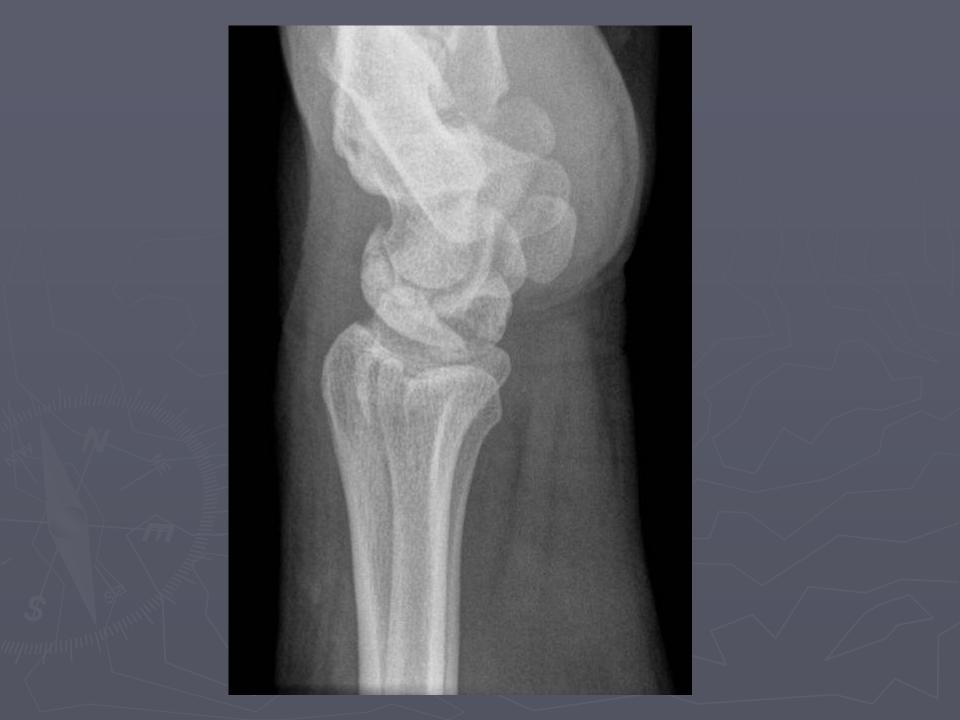

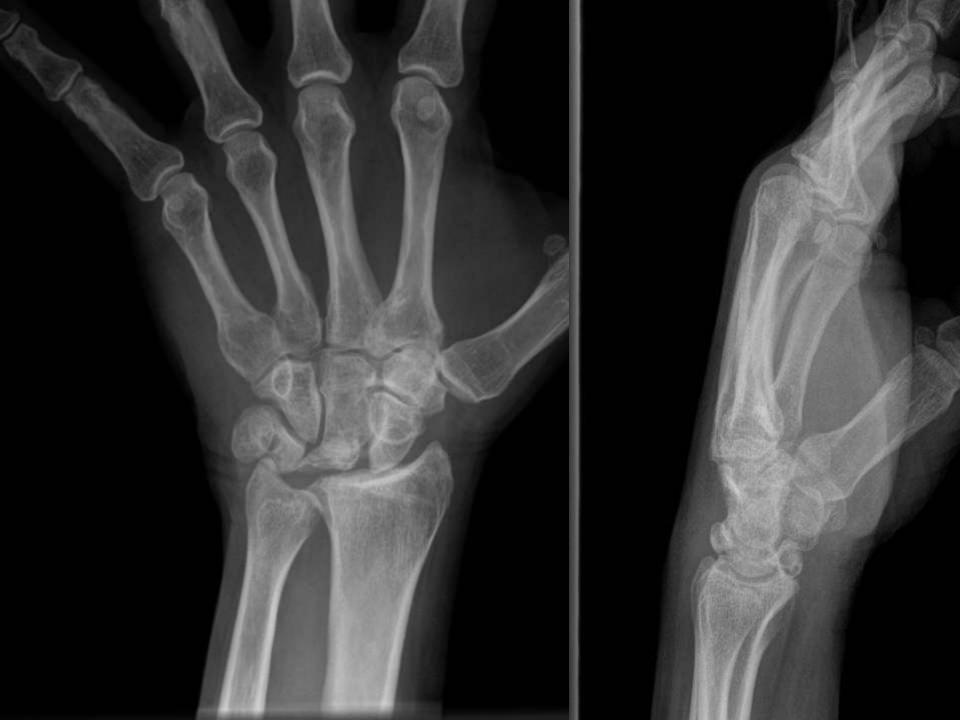

#### Radiographic Diagnosis

- Primary: plain film
- MR yet undefined role
  - Well-established for osteonecrosis
  - Coronal slices
  - Classify pattern and extent of damage
  - T1 spin echo
    - ► Focal loss of signal involving radial half of lunate
    - ▶ Diffuse loss of signal over entire lunate
  - T2 spin echo
    - ▶ Variable

### Unknown Age/Sex

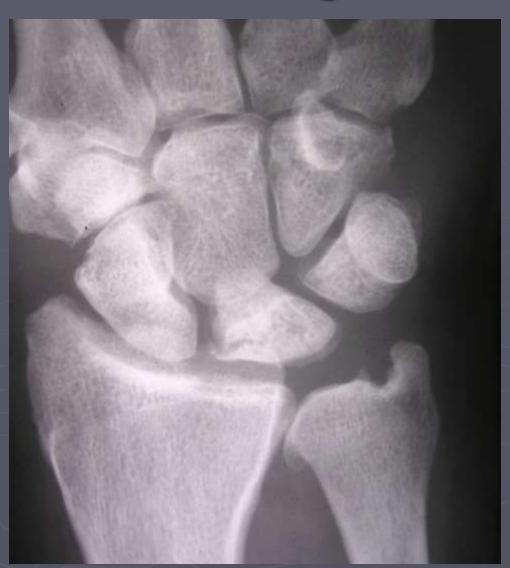

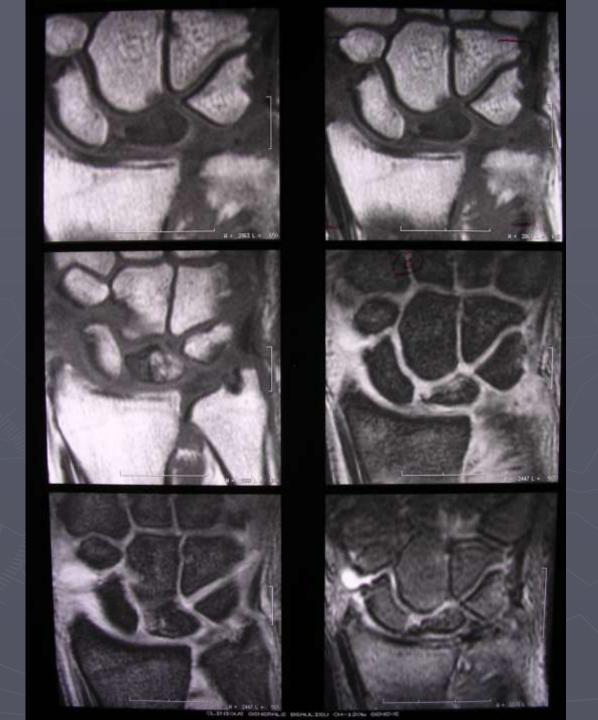

## 21 yo M

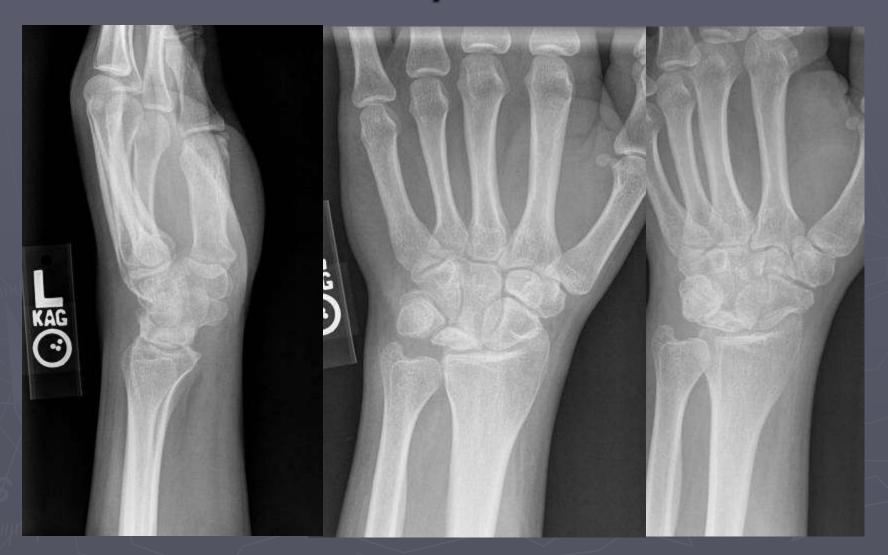

### 46 yo F

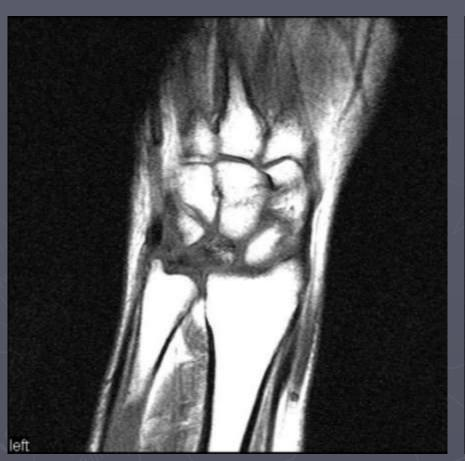

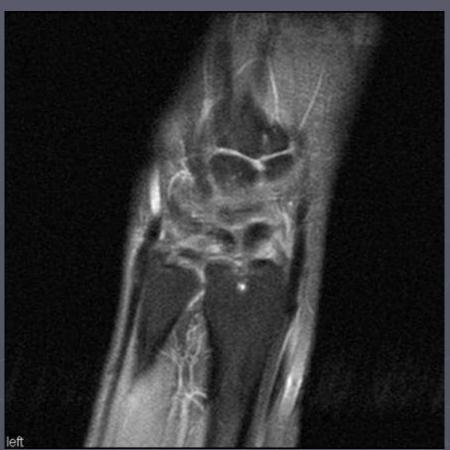

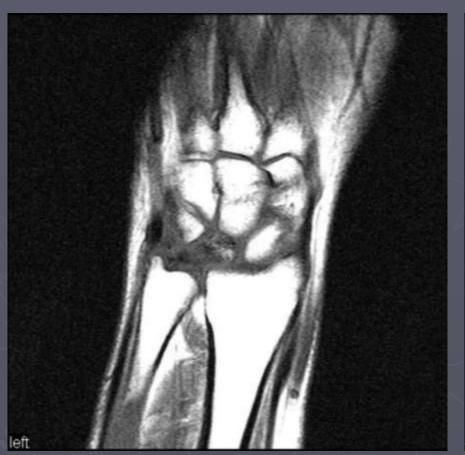

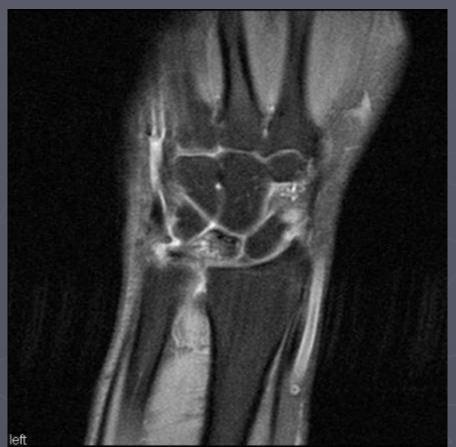

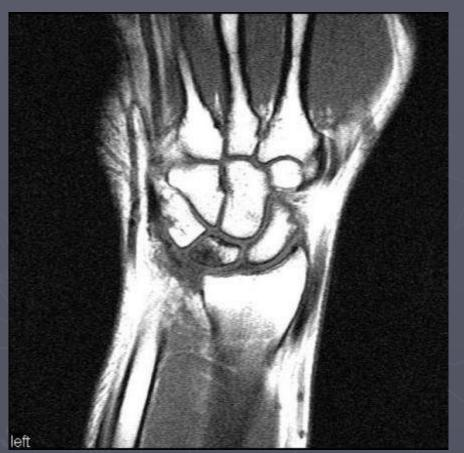

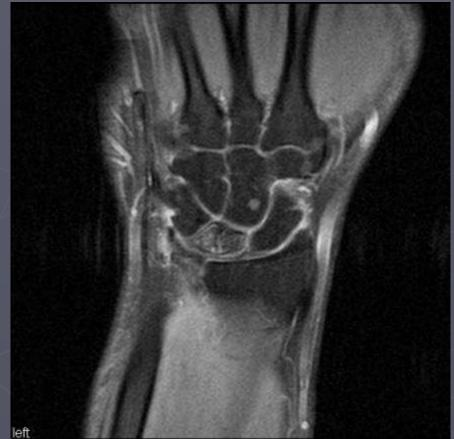

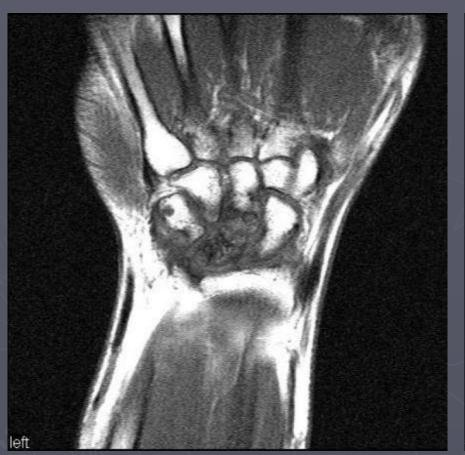

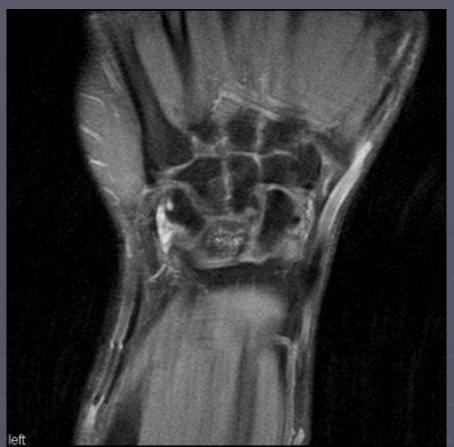

#### Operative Treatment

- Ulnar lengthening / radial shortening
- Proximal row carpectomy
- Lunate replacement
- Lunate revascularization
- Arthrodesis

### Acknowledgements

Dr. Tudor Hughes