31 year old male, direct lateral blow to the knee playing soccer.

2nd Look (the "go back"): Stener-like lesion of the MCL:

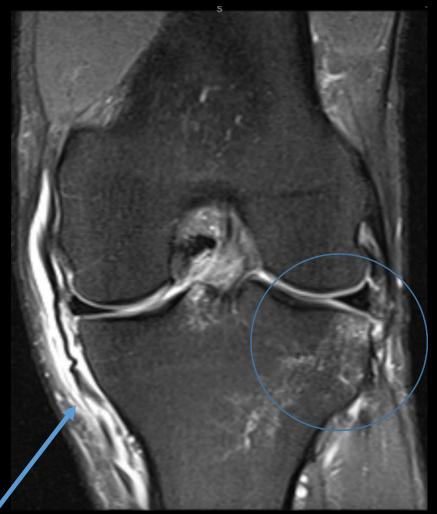

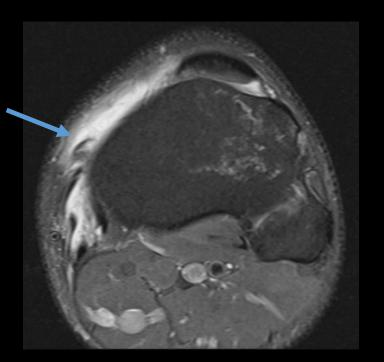

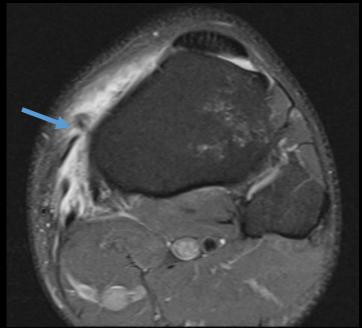

Companion Case

Distal MCL tear with physeal entrapment:

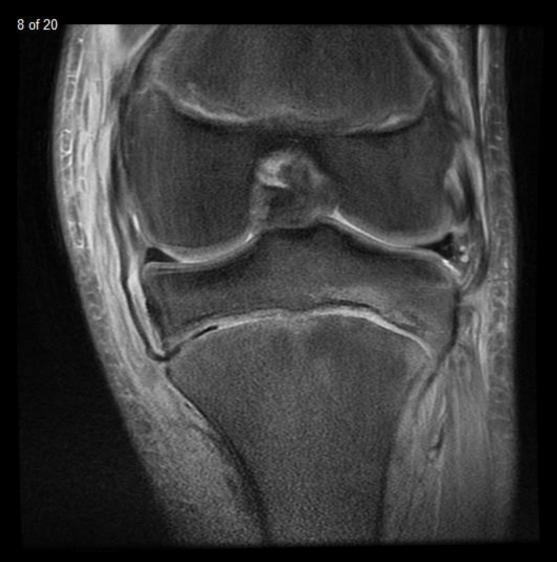

Companion Case

Distal MCL tear with Intra-articular entrapment:





