Patient A:

71yo female with left knee pain for > 3 weeks.

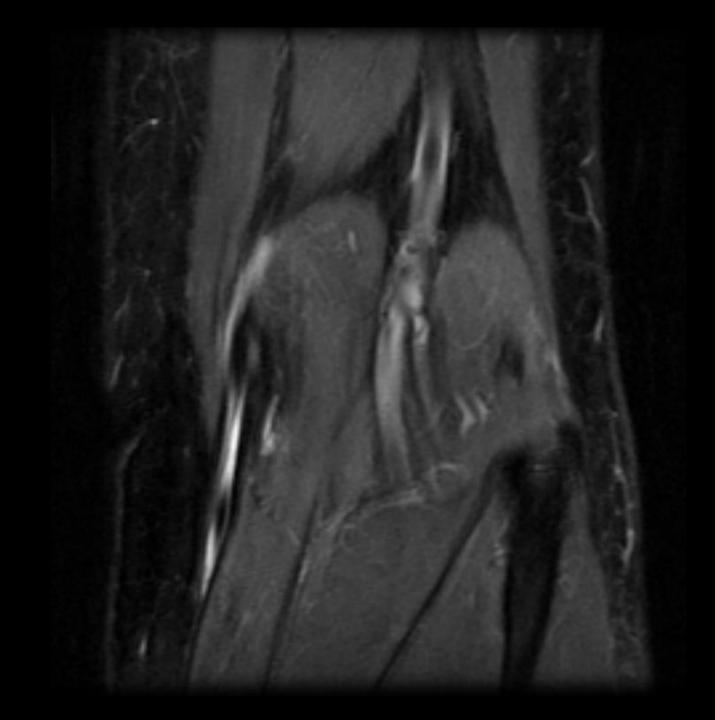

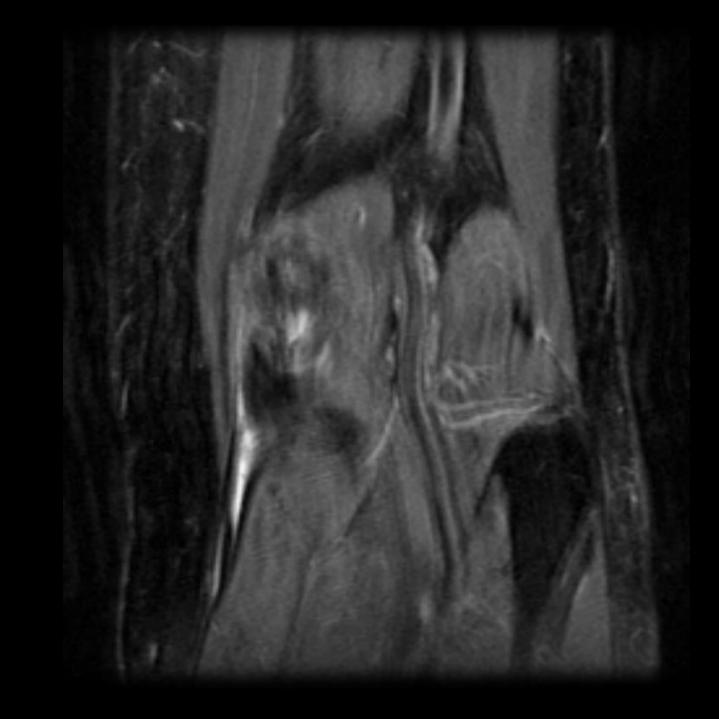

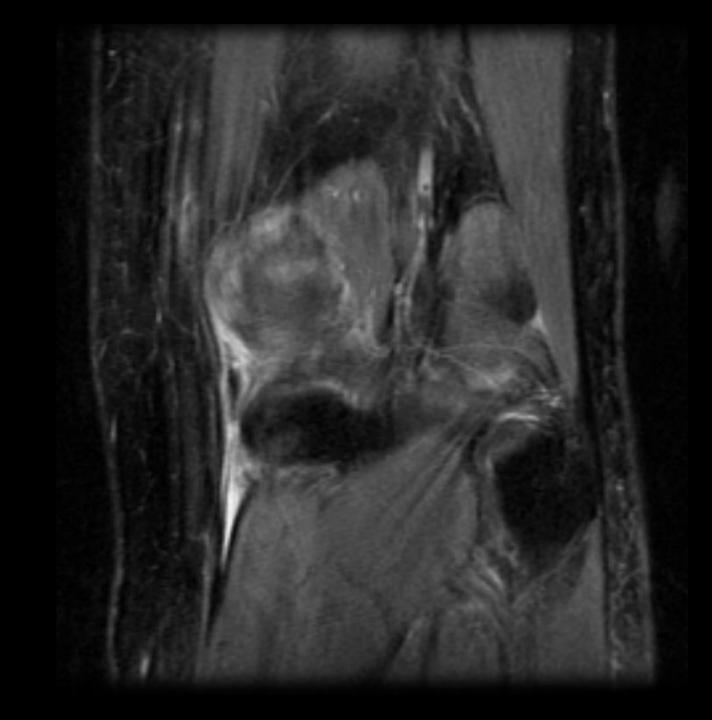

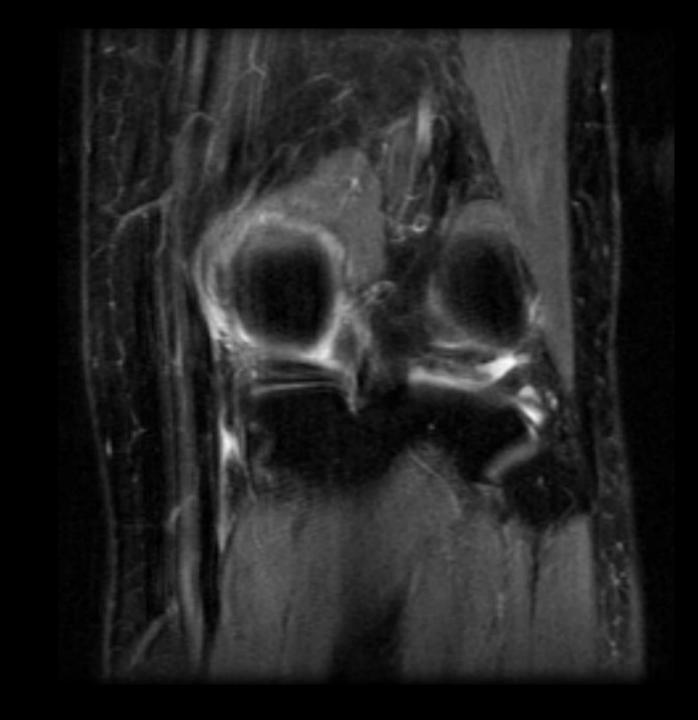

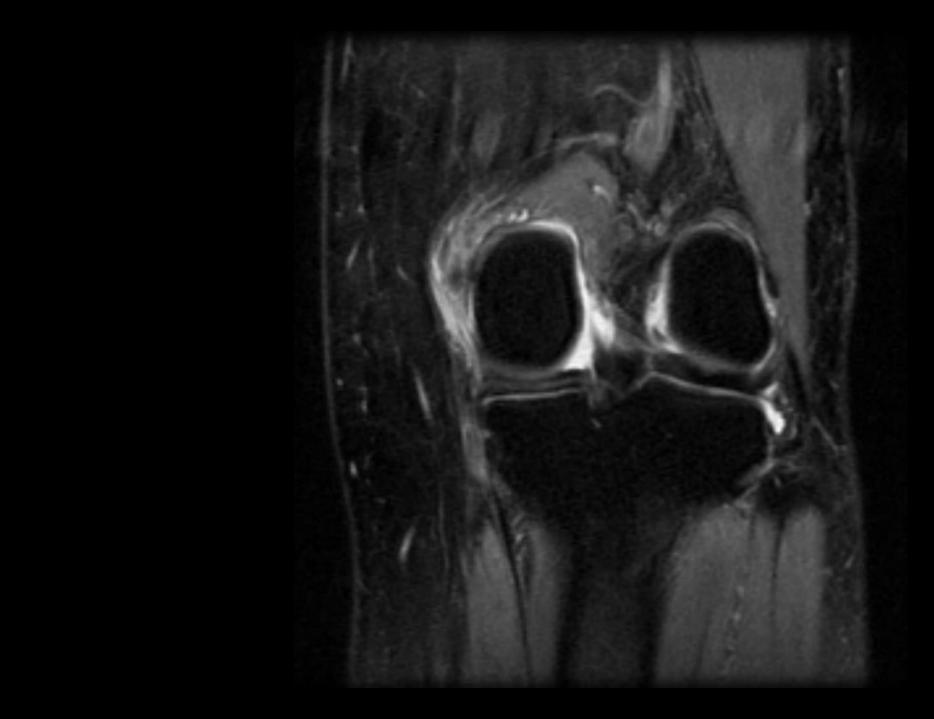

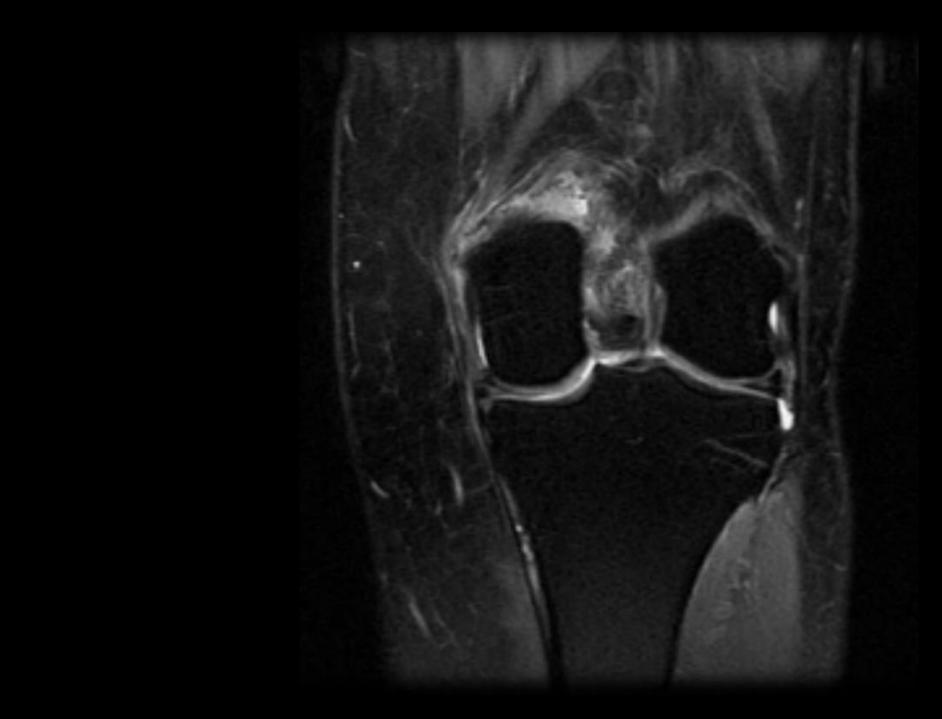

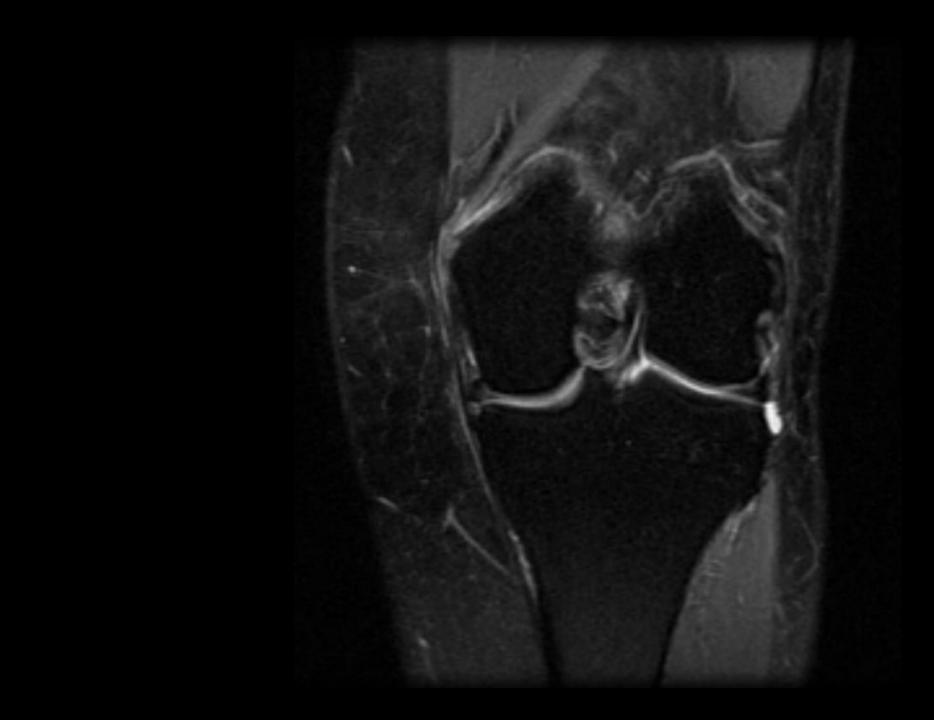

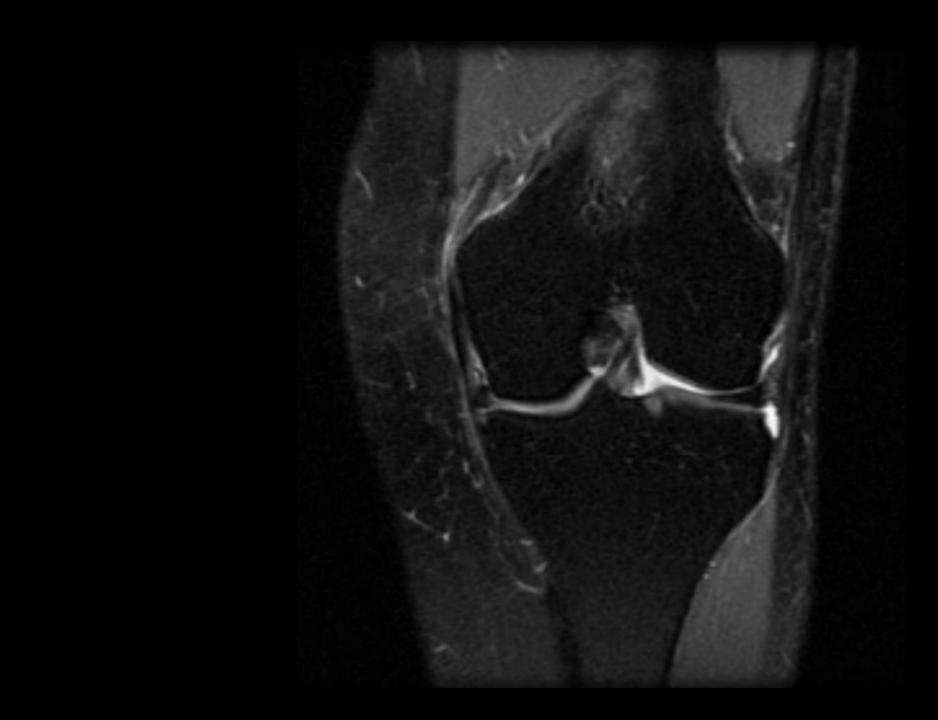

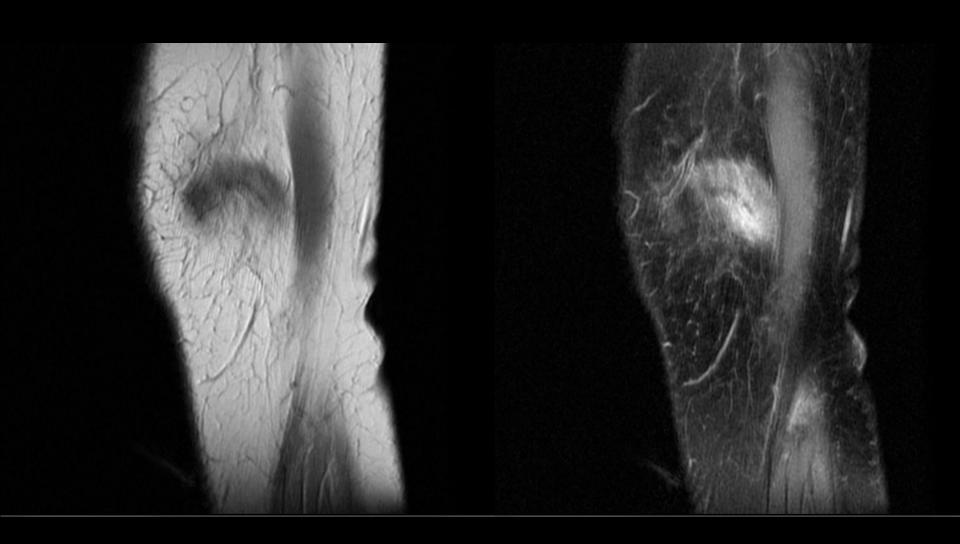



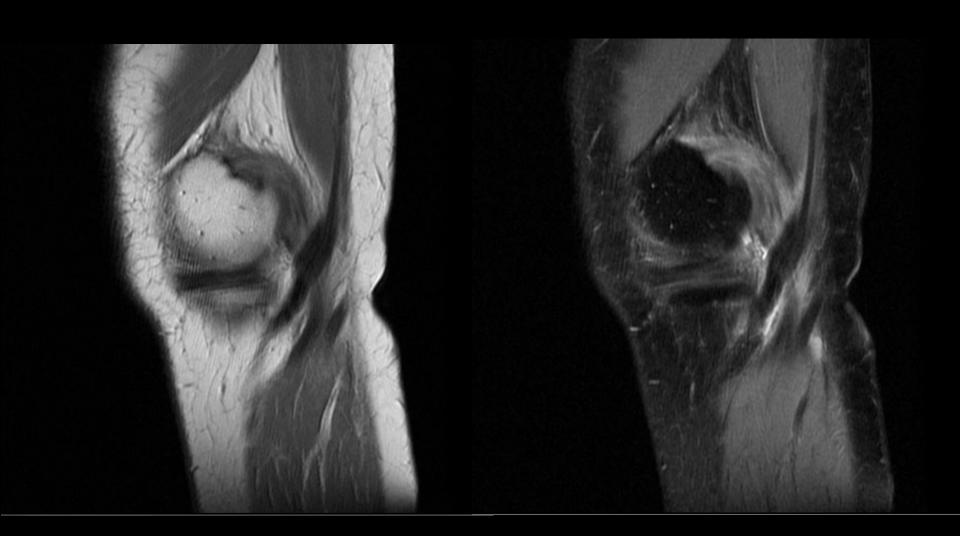

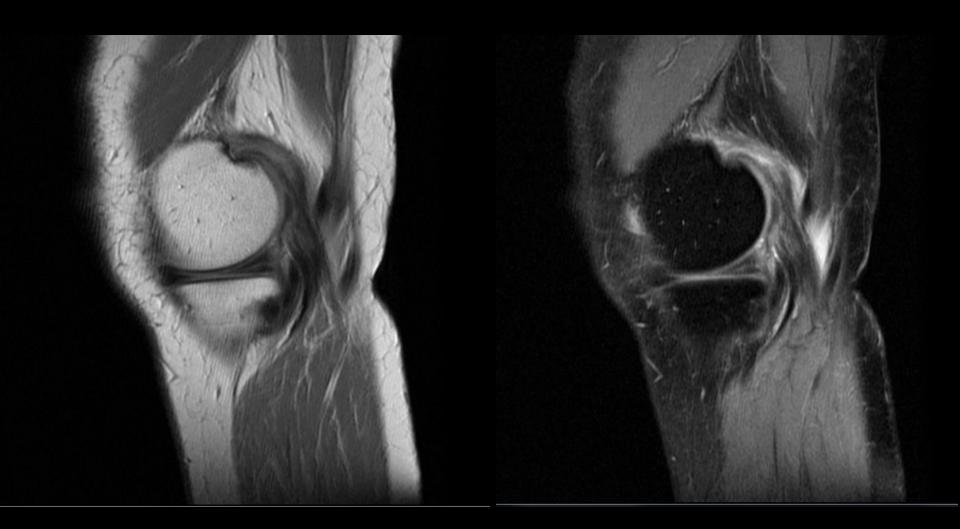

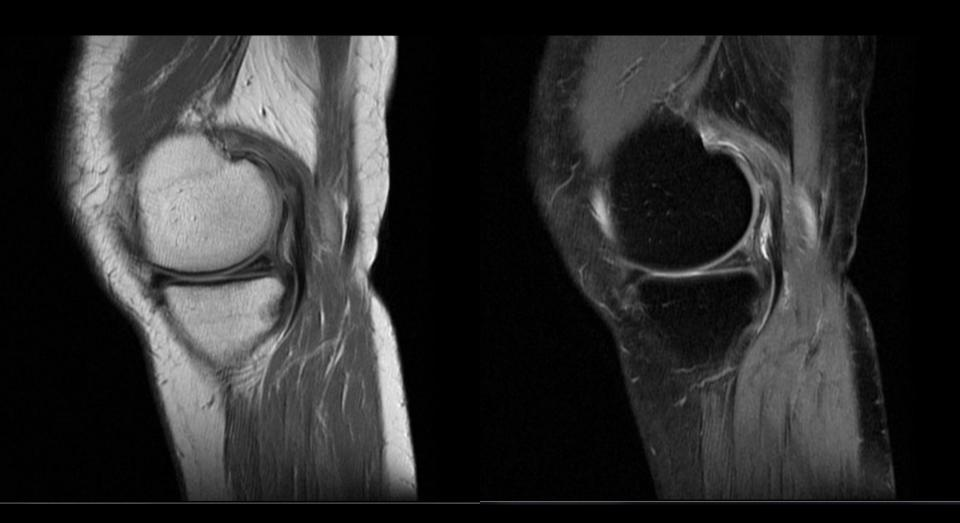

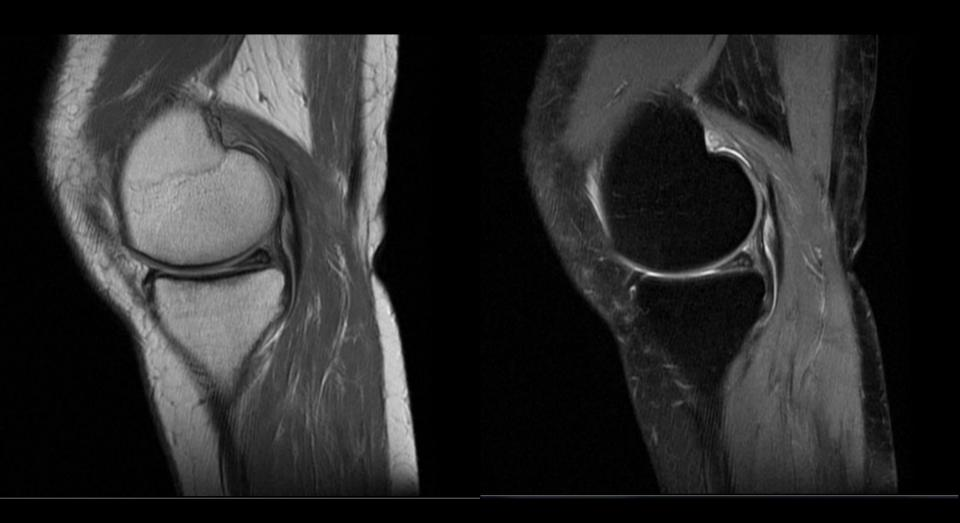

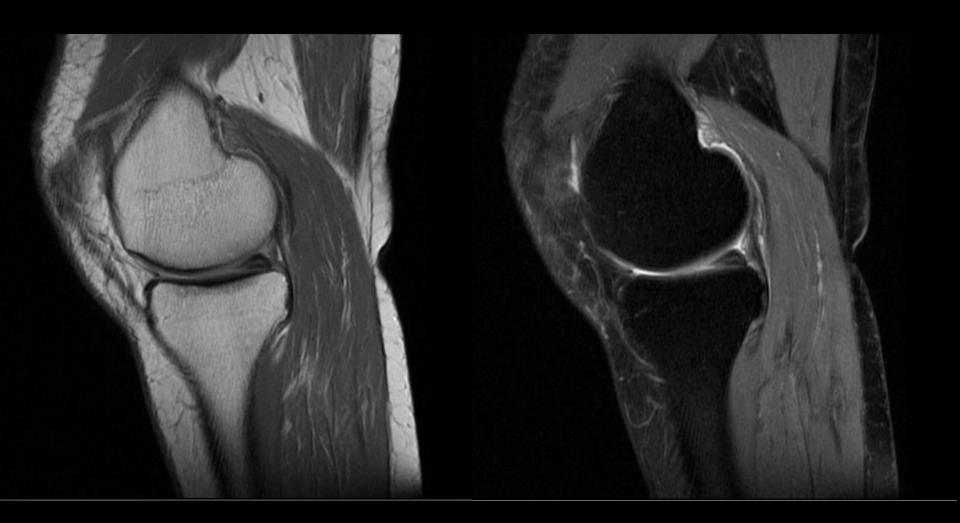

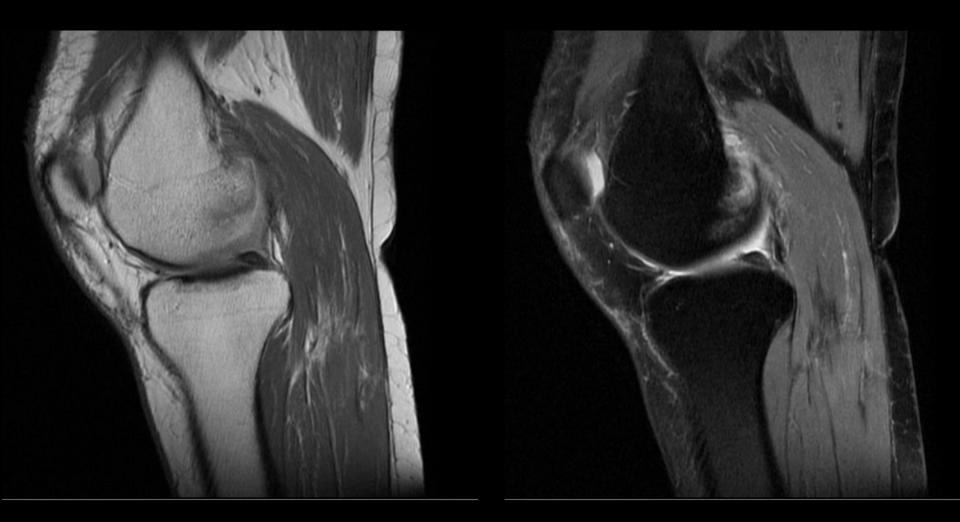

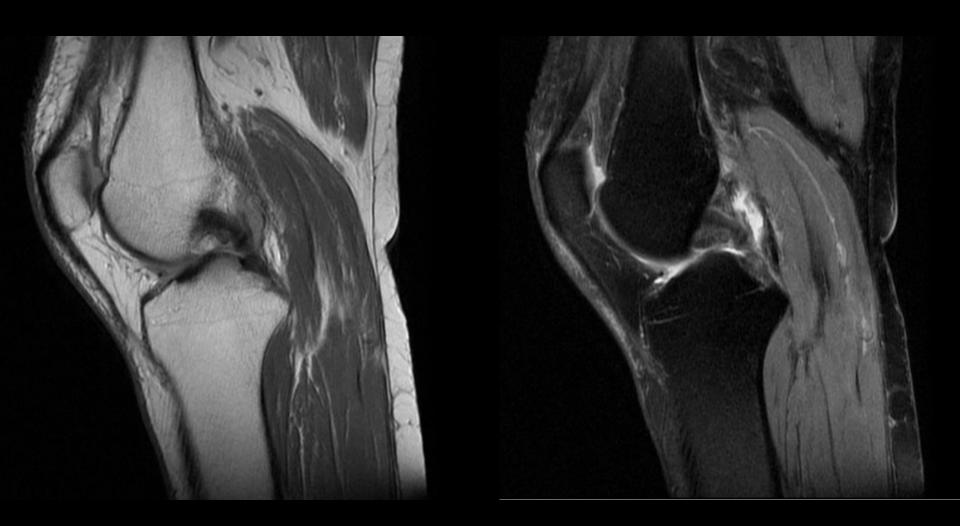

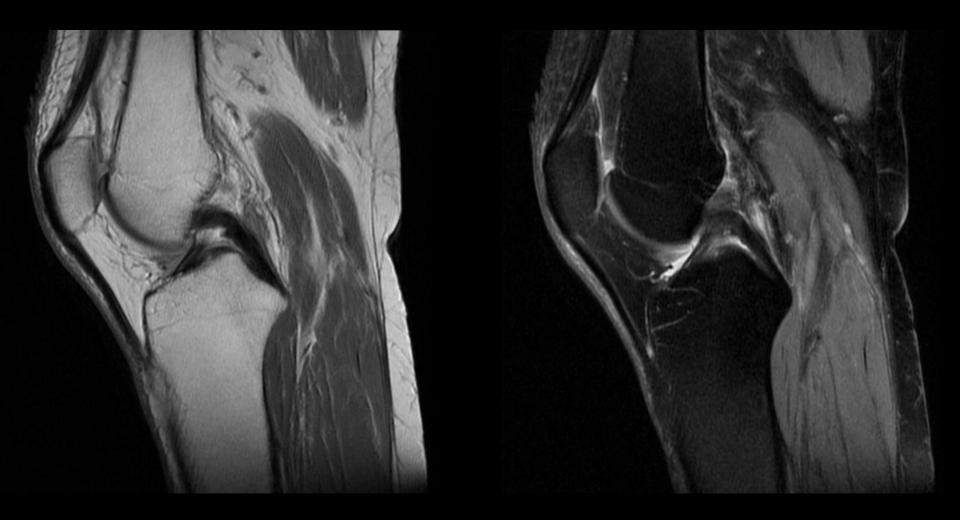

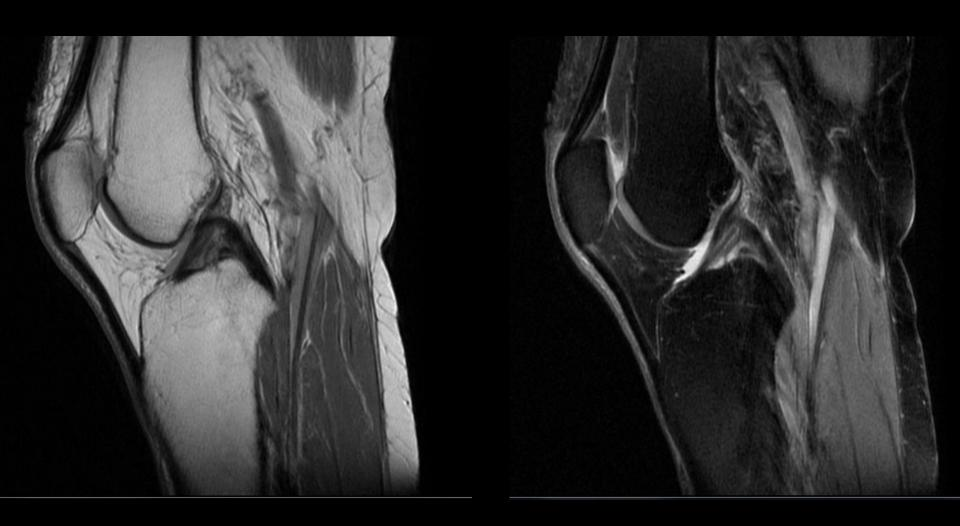

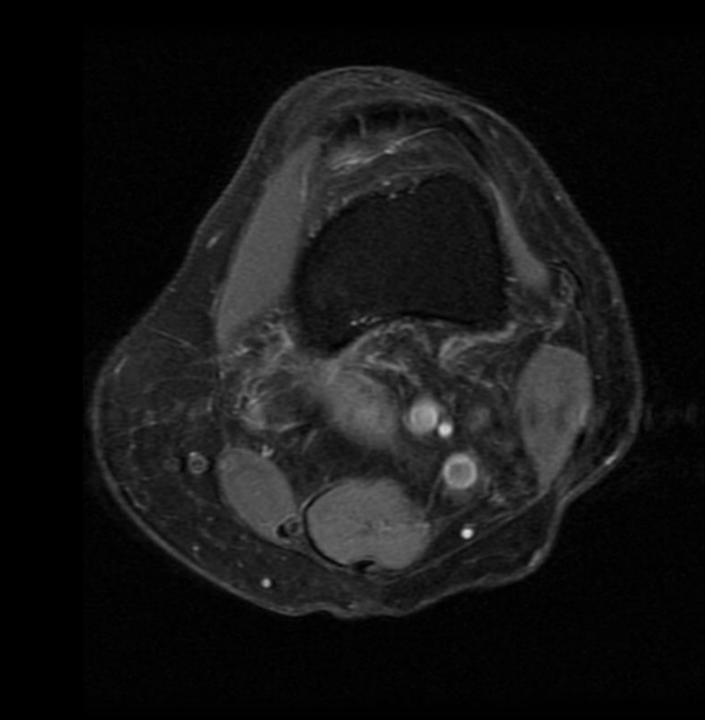

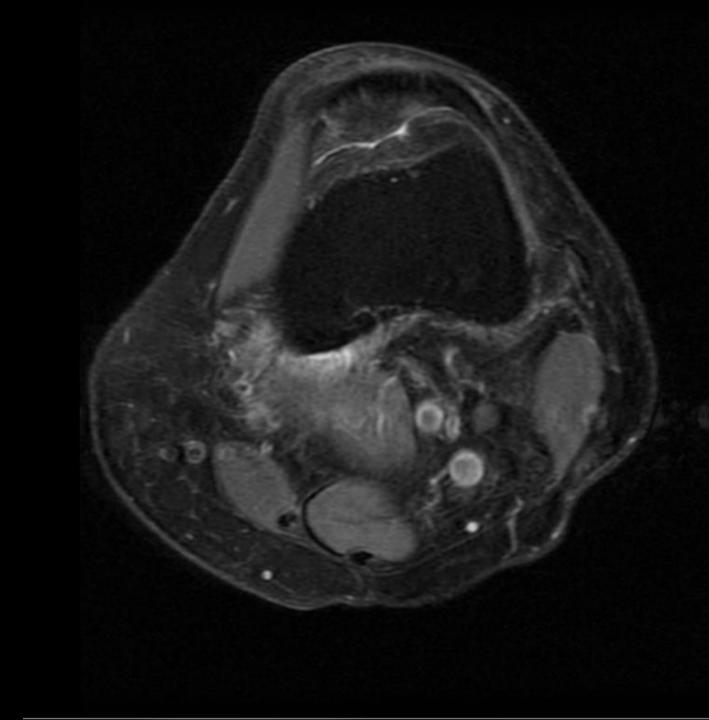

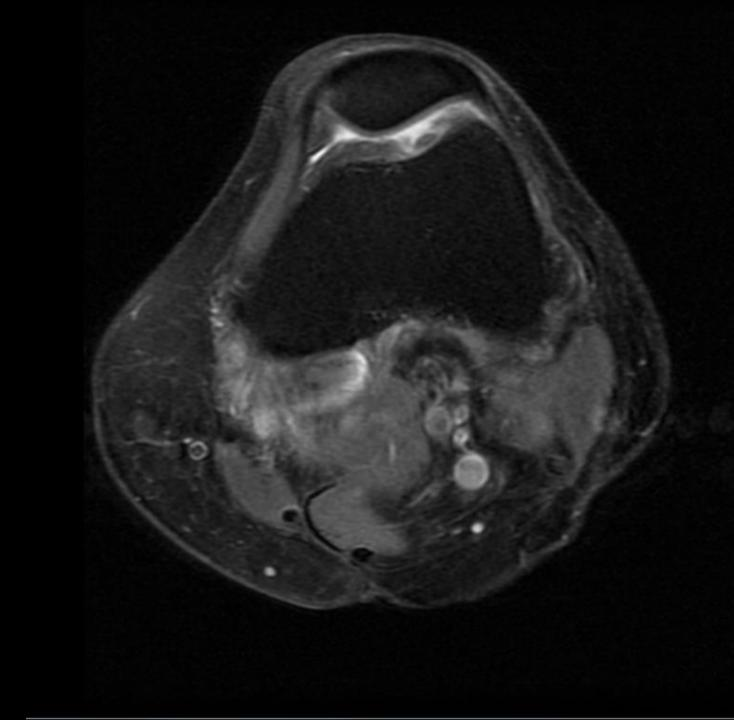

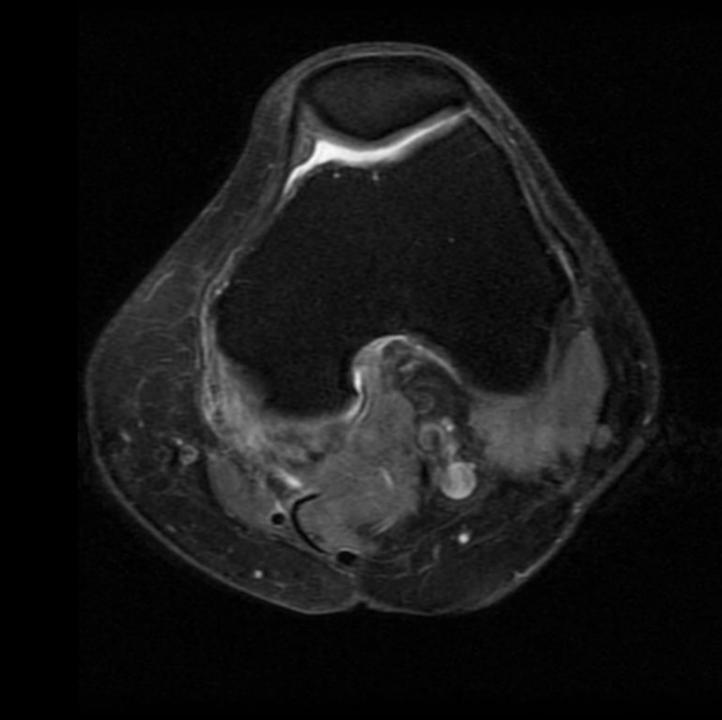

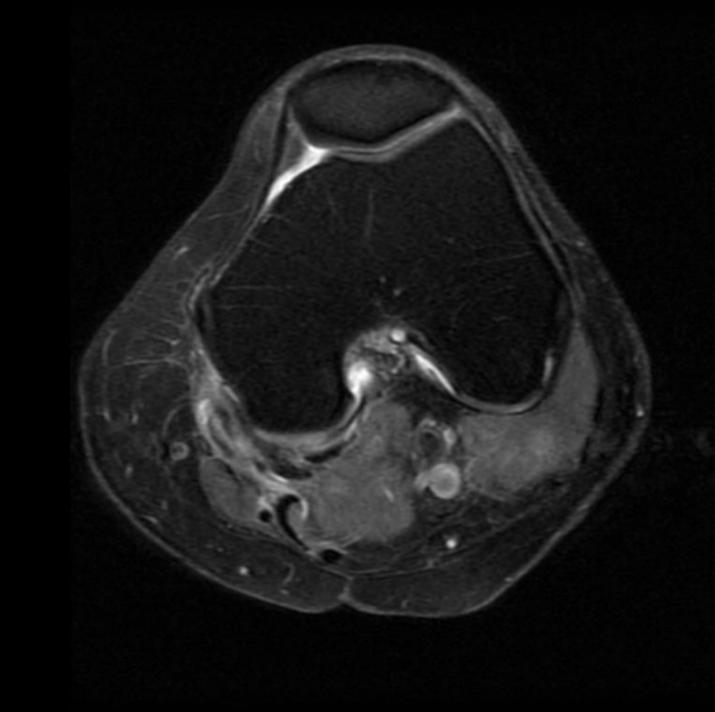

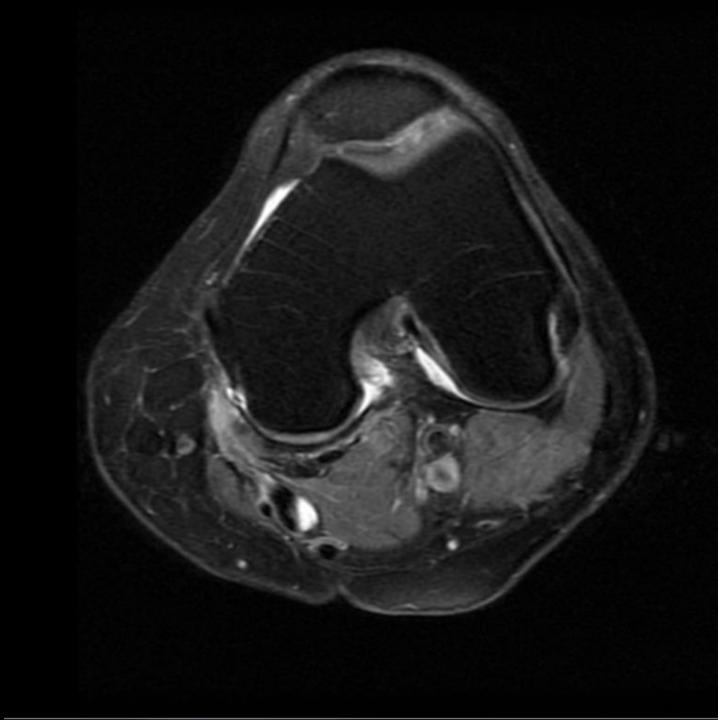

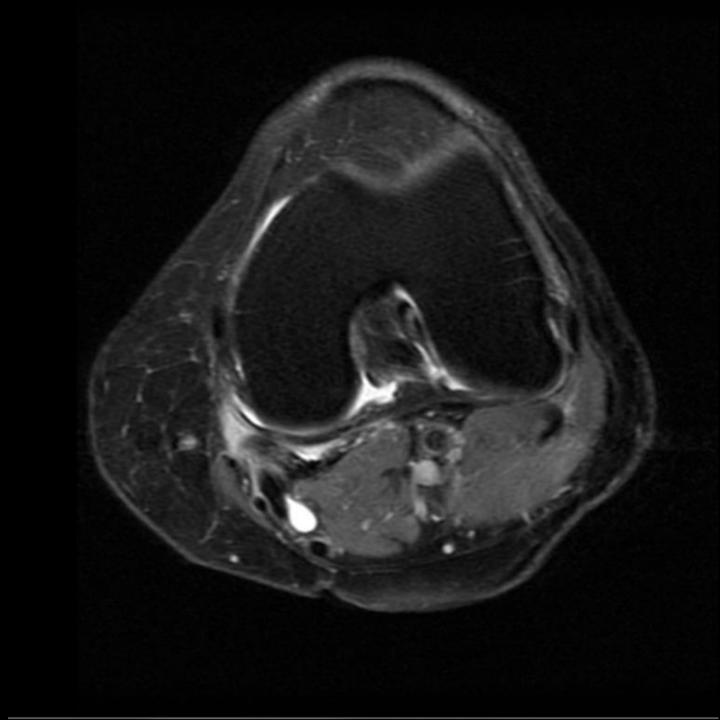

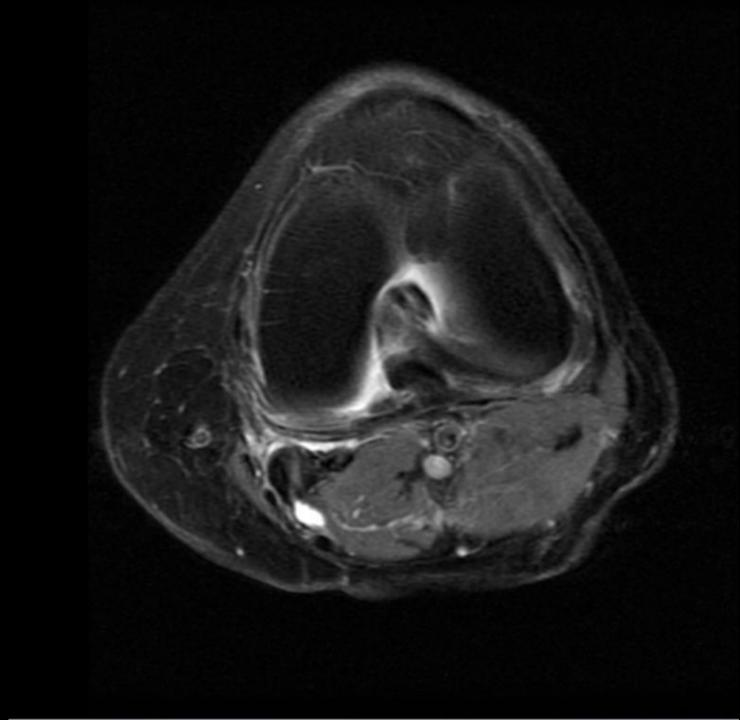

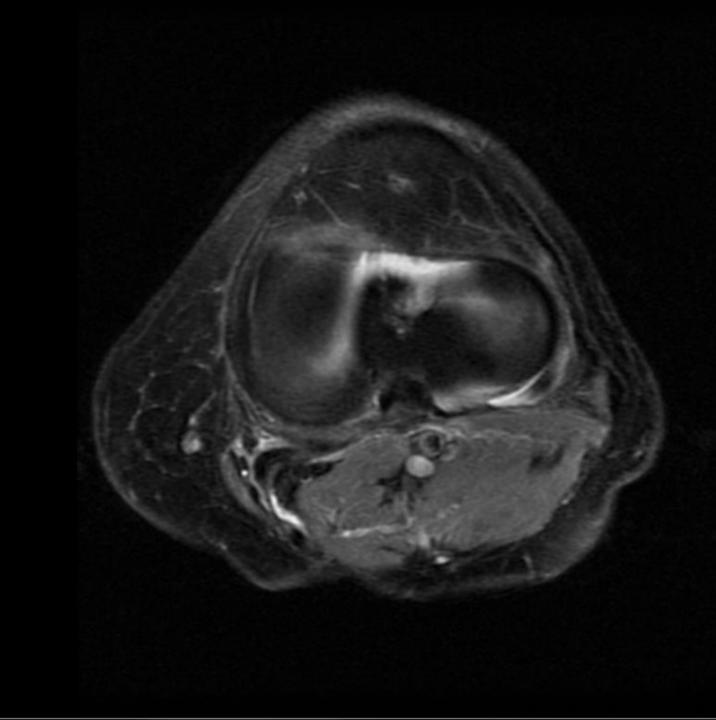

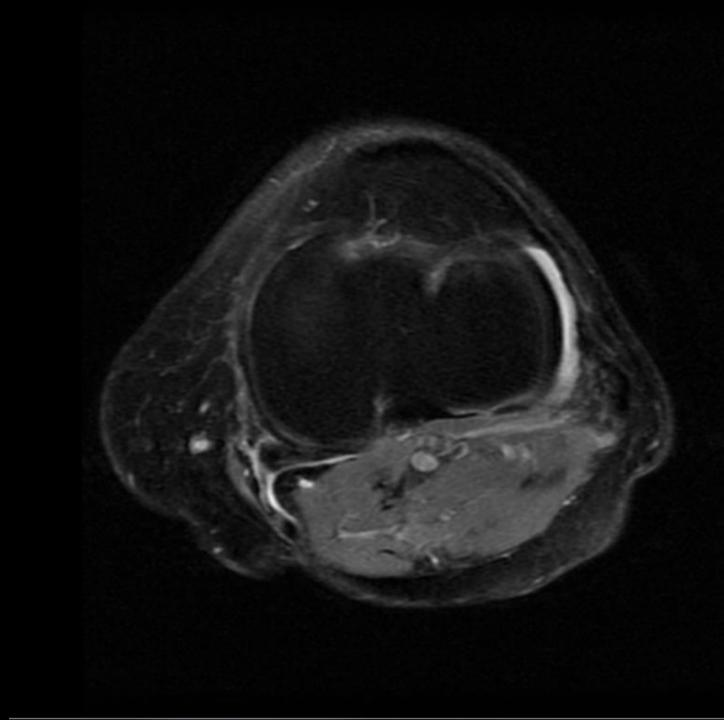

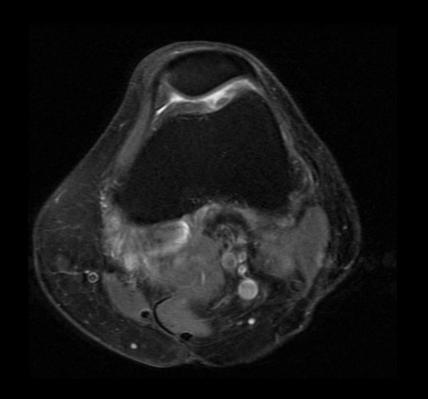

Diagnosis:

Moderate-to-high grade, partial-thickness tear of the origin of the medial head of the gastrocnemius, particularly involving the medial tendinous origin

