

61 year-old male with 3 weeks of right knee pain and feelings of knee instability.

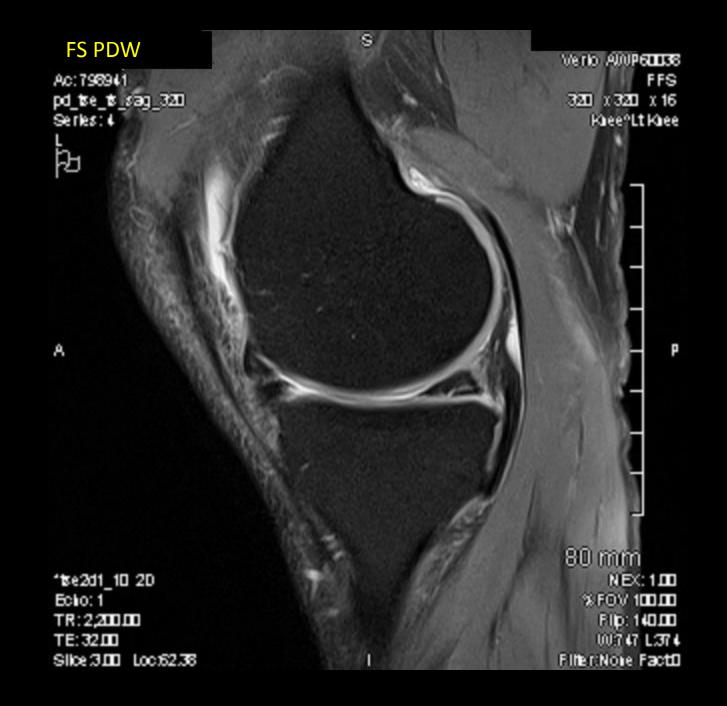

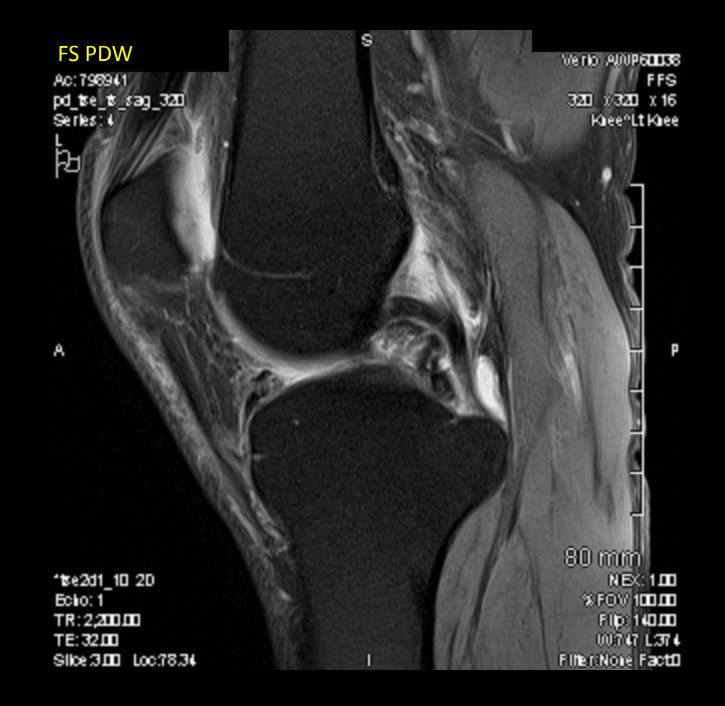

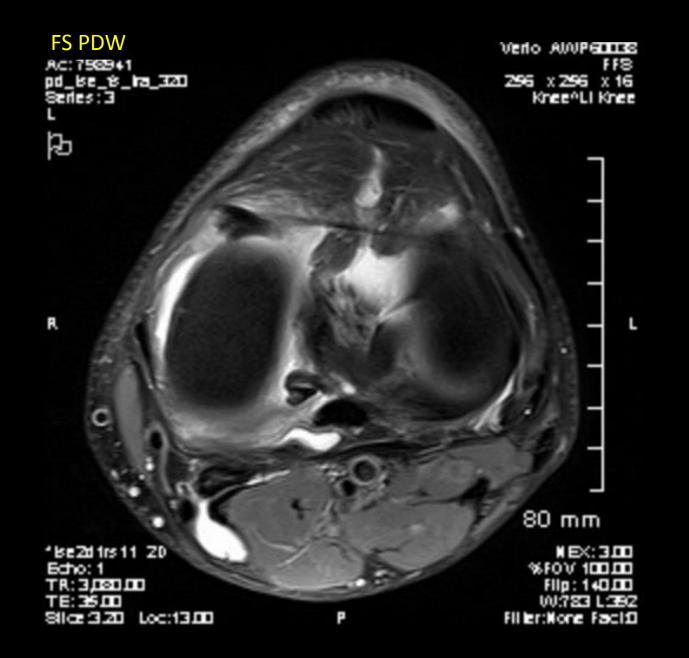

"Broken" bucket handle meniscal tear

- bucket handle tears are longitudinal vertical tears with a displaced fragment
- represent ~10% of meniscal tears
- "broken" bucket handle tears are uncommon injuries, refer to a bucket handle tear with an additional rupture of displaced meniscal fragment
- case demonstrates a bucket handle tear with rupture of the fragment centrally resulting into both anteriorly and posteriorly based segments



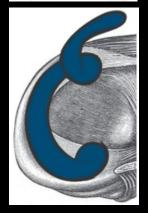



Jang N, Giuffre B. Broken bucket handle meniscal tears of the knee - review of anatomy and MRI appearance.

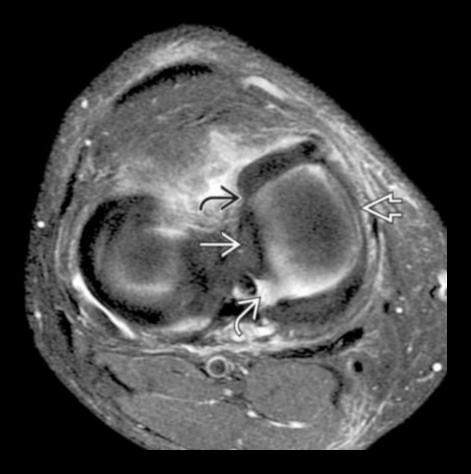

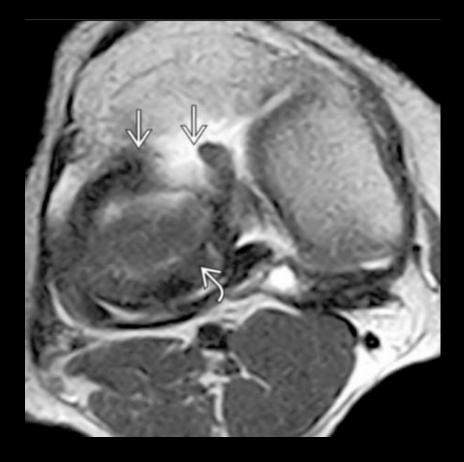

https://app.statdx.com

References

- Jang N, Giuffre B. Broken bucket handle meniscal tears of the knee - review of anatomy and MRI appearance. www.ranzcr.edu.au.
- Dorsay TA, Helms CA. Bucket-handle meniscal tears of the knee: sensitivity and specificity of MRI signs. *Skeletal Radiol*. 2003; 32(5):266-272.
- 3. McKnight A, Southgate J, Price A, Ostlere S. Meniscal tears with displaced fragments: common patterns on magnetic resonance imaging. *Skeletal Radiol*. 2010; 39(3): 279-283.
- 4. https://app.statdx.com