History

 23-year-old male with right medial knee pain for the past 3-4 weeks. The patient volunteers as a wrestling coach and two kids ran into his knee from the medial side 3 to 4 weeks ago. Now his knee is giving way and he has pain.

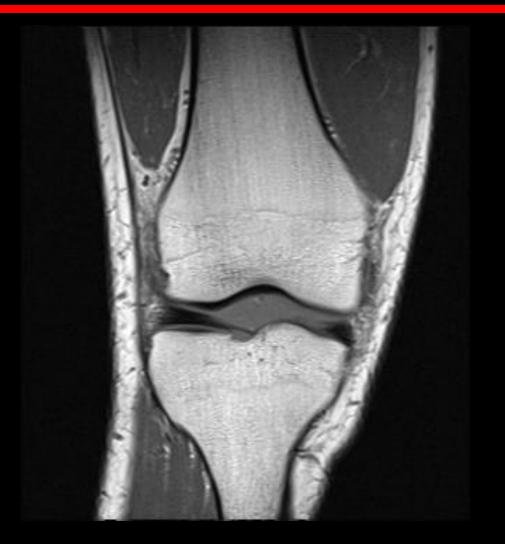

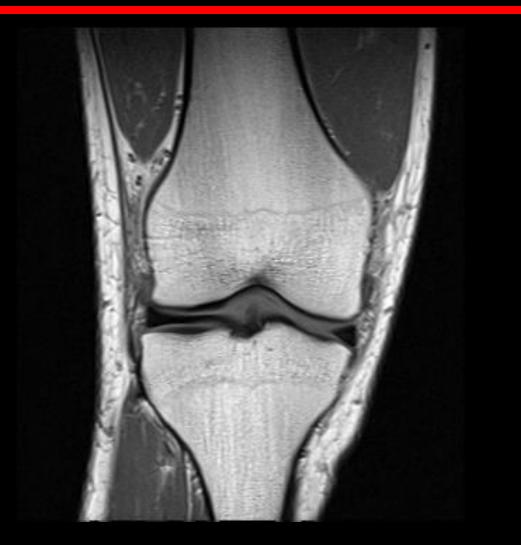

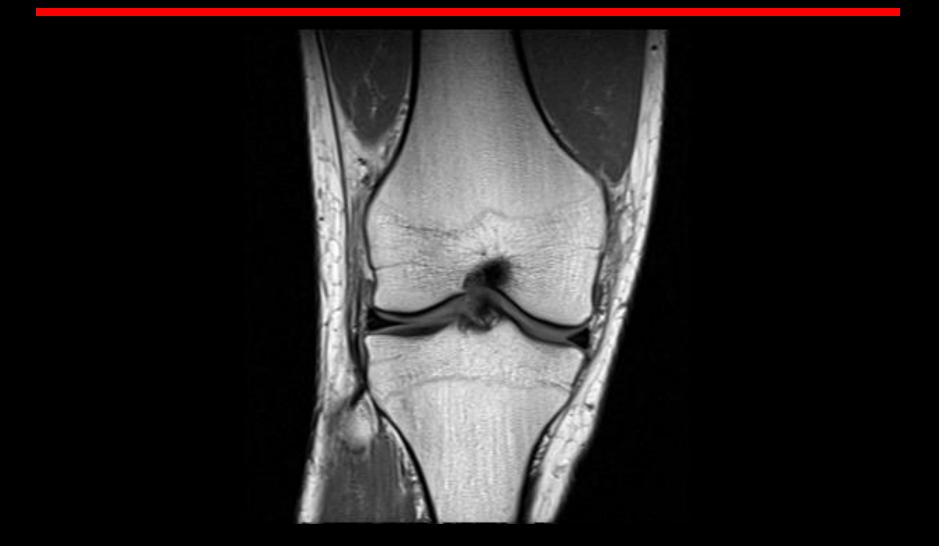

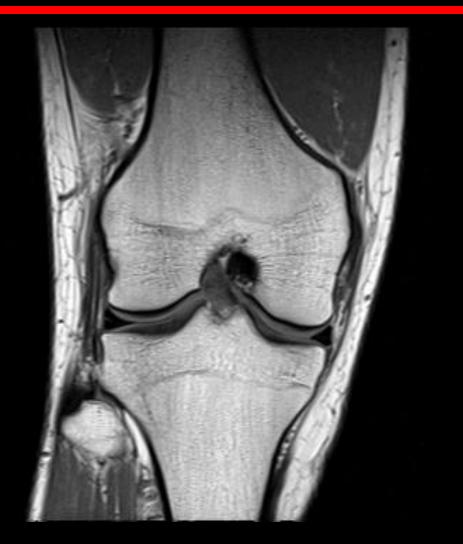

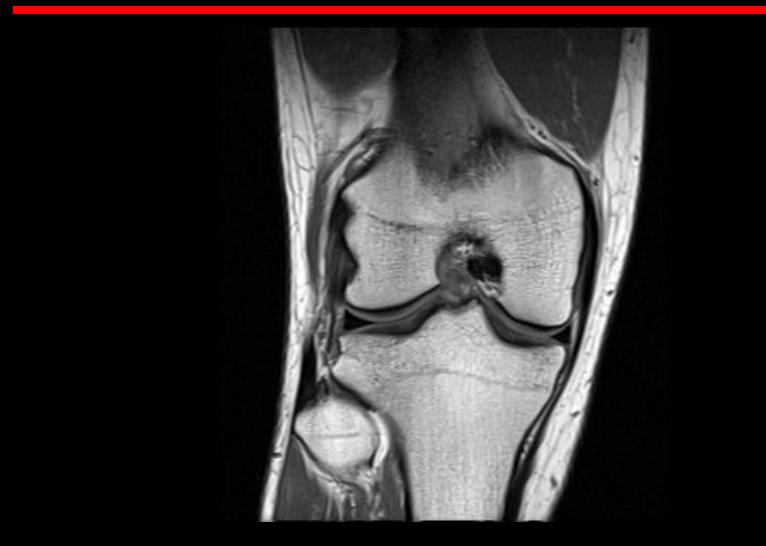

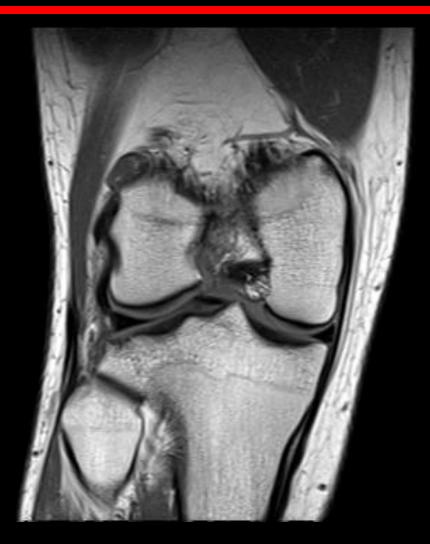

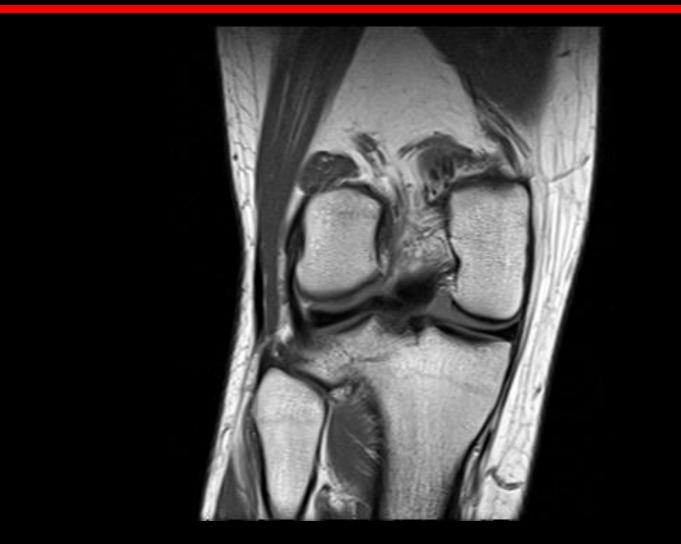

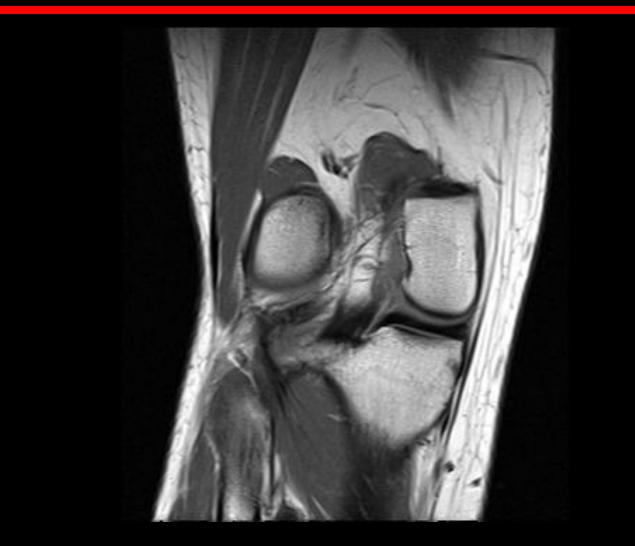

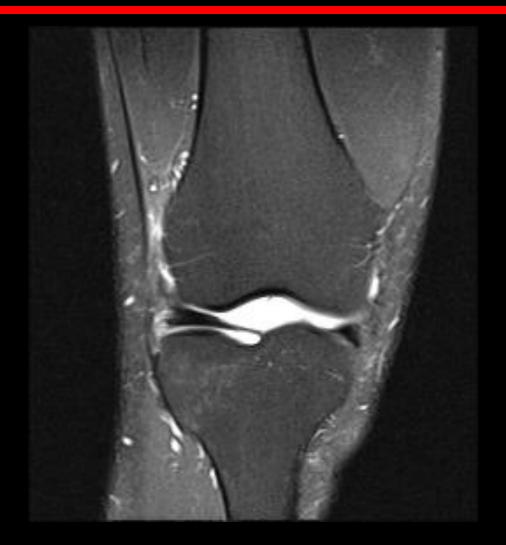

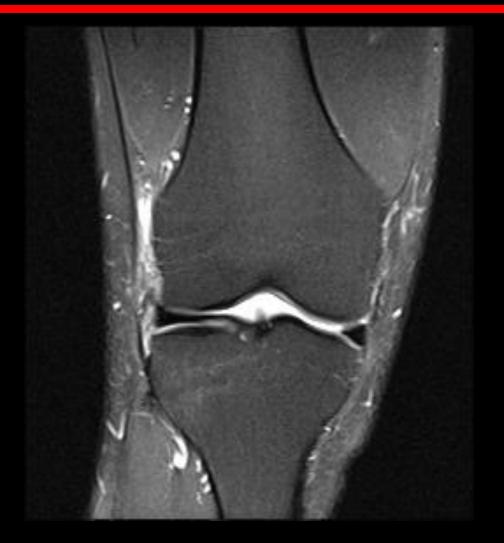

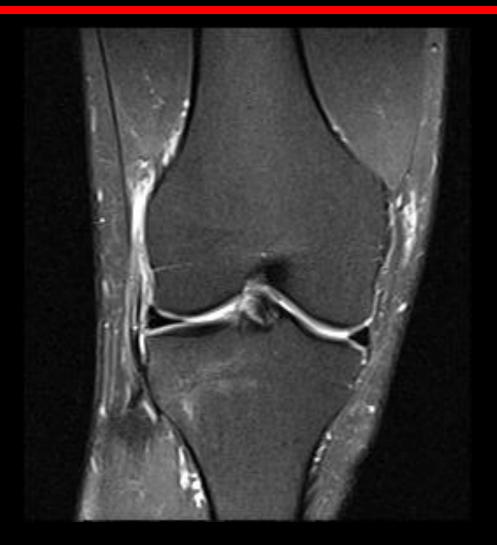

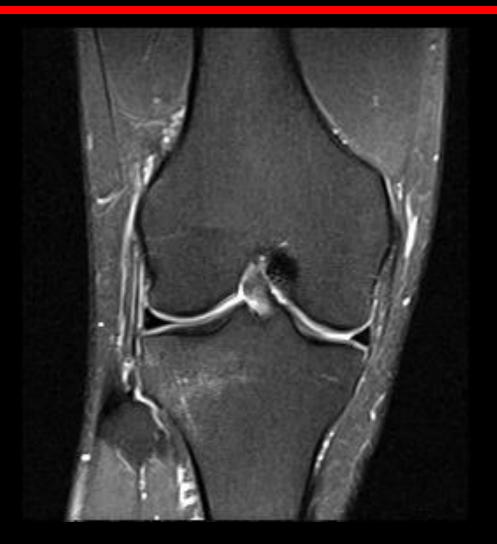

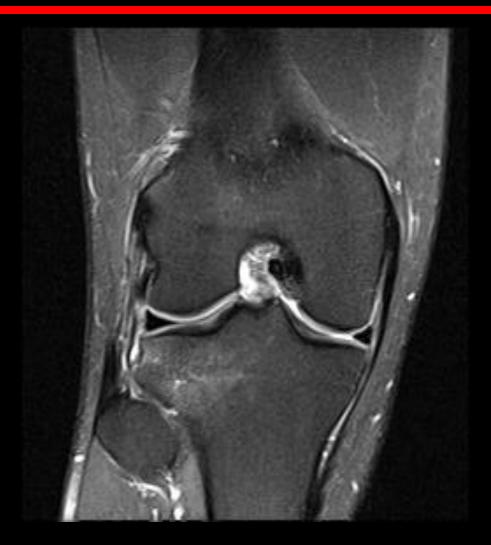

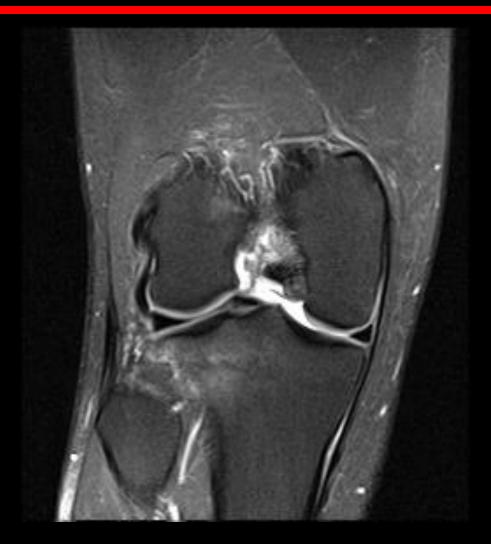

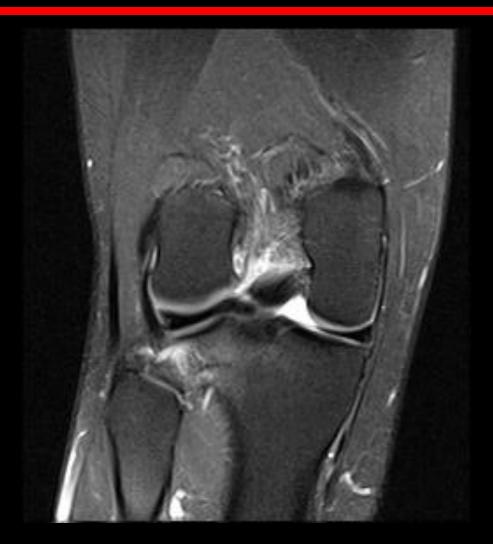

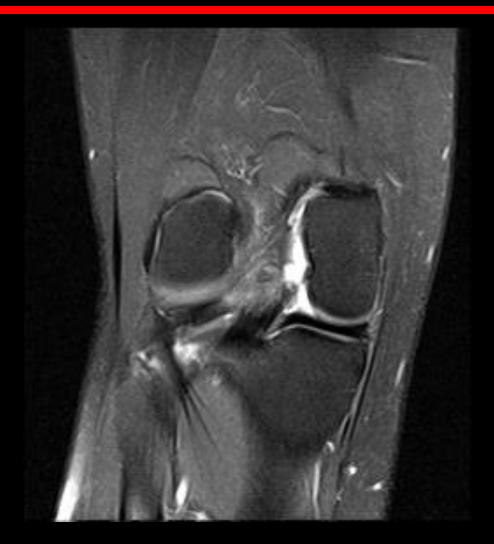

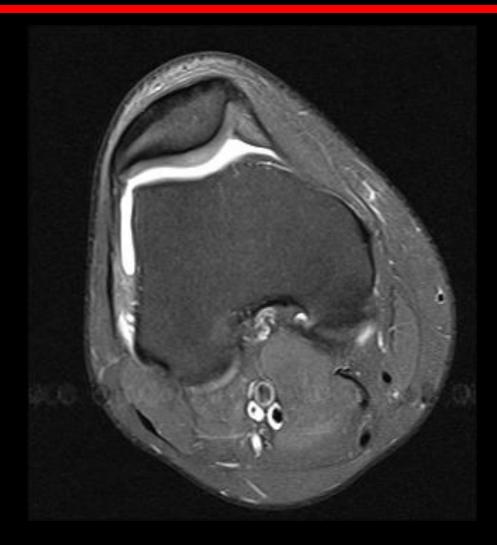

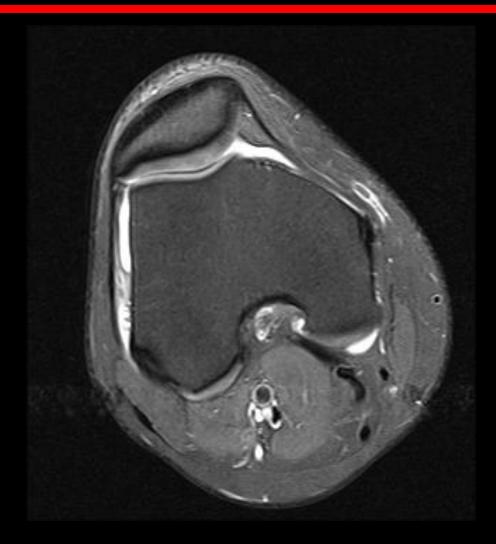

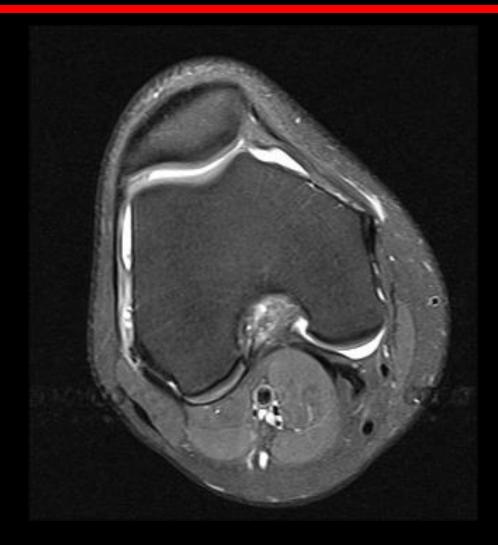

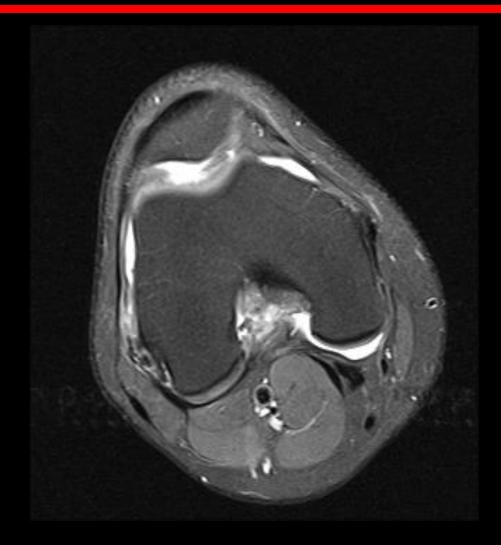

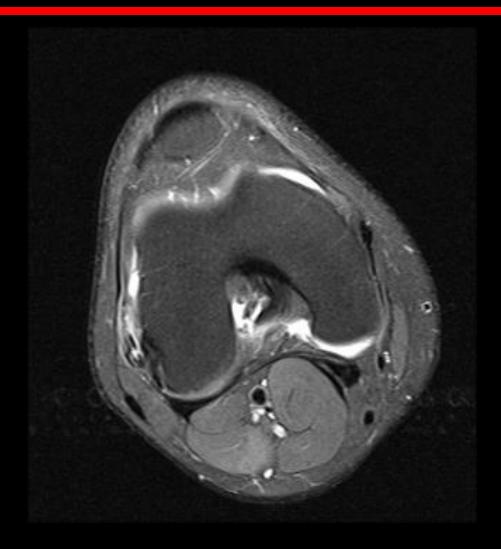

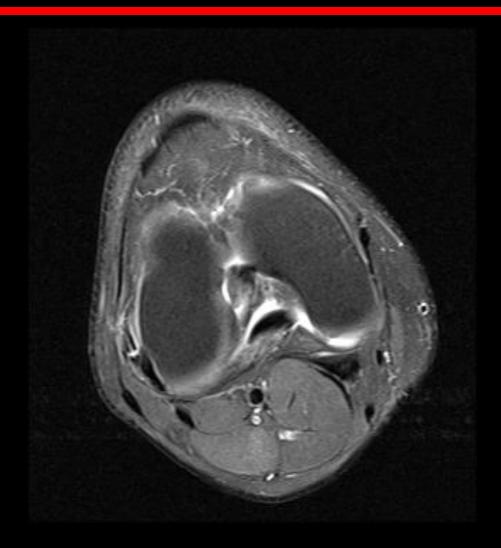

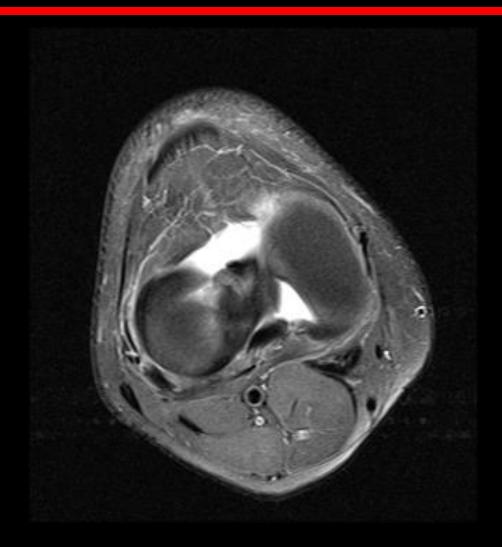

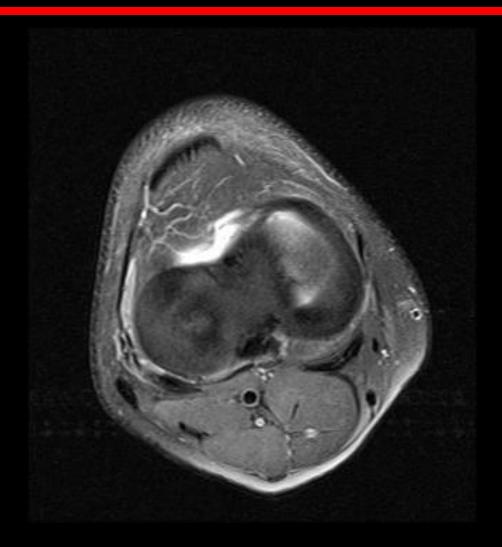

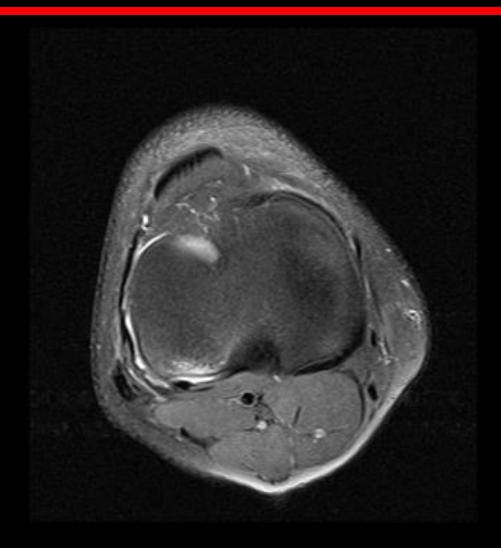

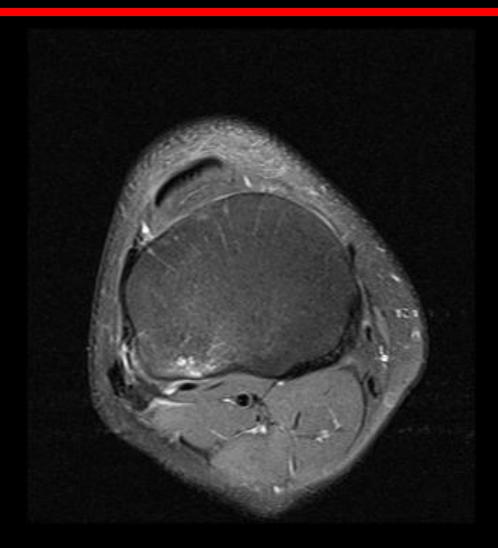

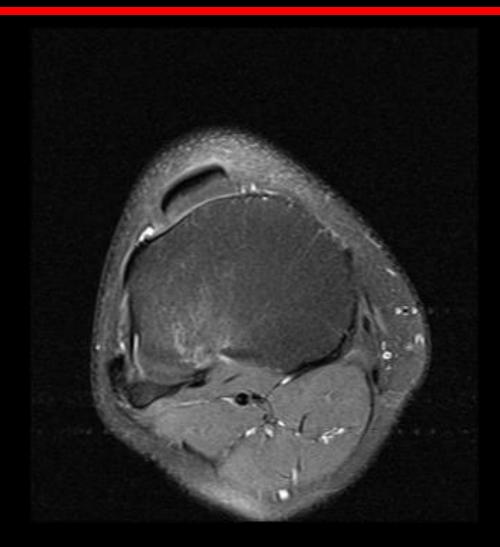

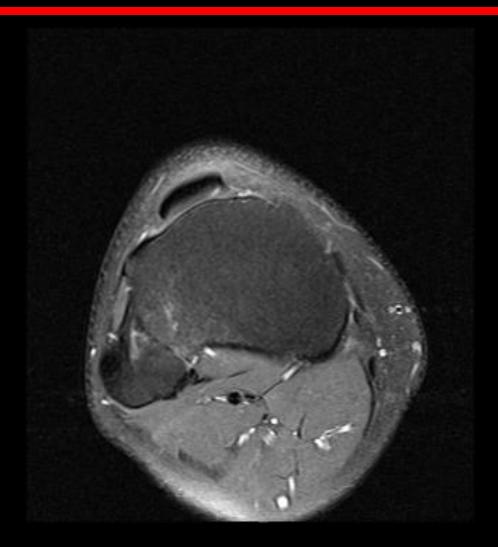

- Origin
 - Near or on the popliteus insertion
- Insertion
 - Lateral meniscus and tibial plateau
 - 5 mm distal to the articular surface
 - Posterior to Gerdy's Tubercle

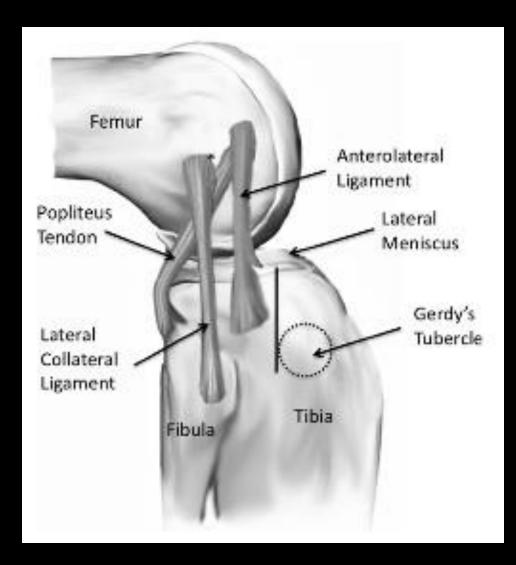

- Average width
 - 8.2 +/- 1.5 mm
- Average length
 <u>34.1 +/- 3.4 mm</u>

 May play a role in preventing anterior tibial translation

 Role in meniscal stability and the pathology of meniscal tears remains unclear

References

Vincent JP, Magnussen RA, Gezmez F, Uguen A, Jacobi M, Weppe F, Al-Saati MF, Lustig S, Demey G, Servien E, Neyret P. The anterolateral ligament of the human knee: an anatomic and histologic study. Knee Surg Sports Traumatol Arthrosc (2012) 20:147-152.