Unknown Case

Aditya Bahel

History

 41 year old male presenting to outside hospital with knee pain and swelling 3 years after a sports-related injury

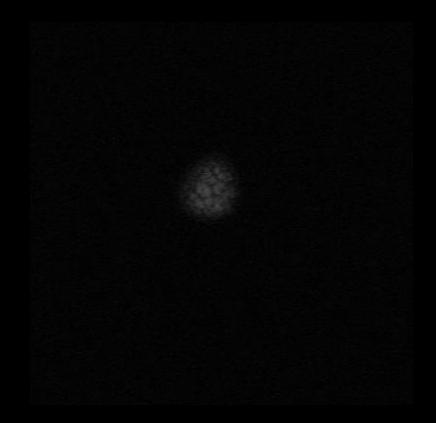

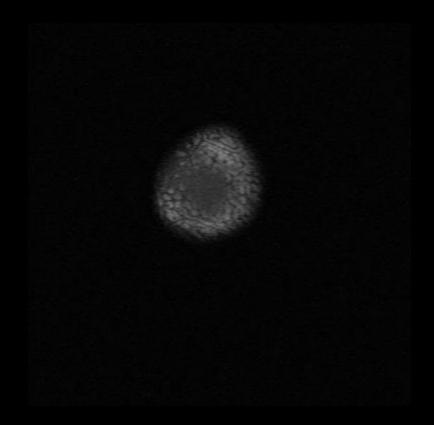

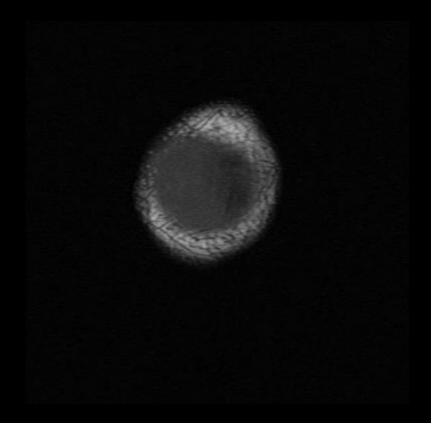

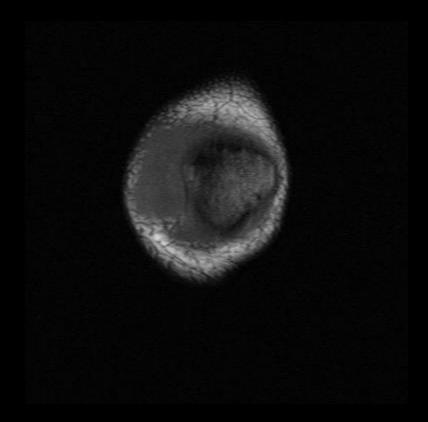

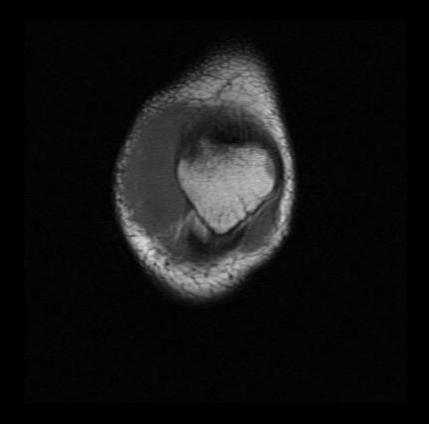

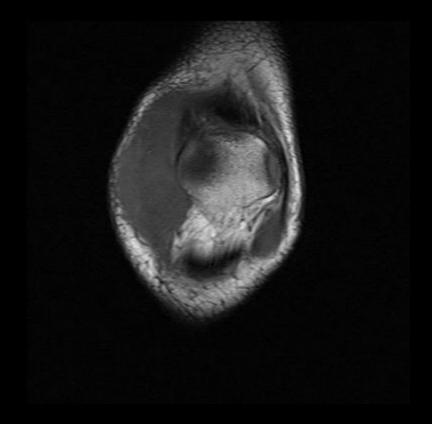

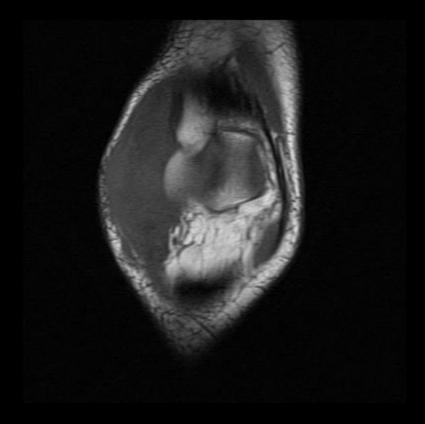

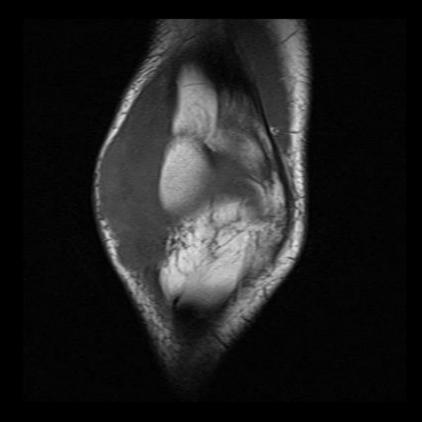

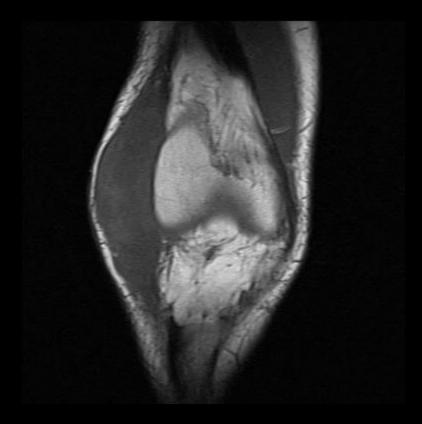

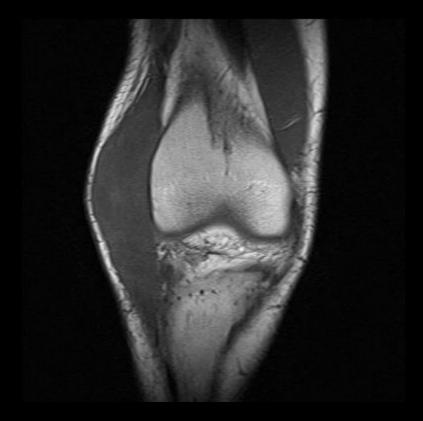

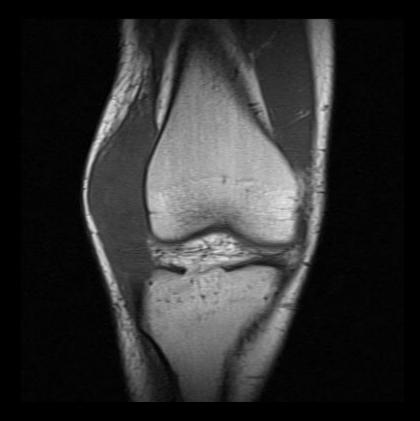

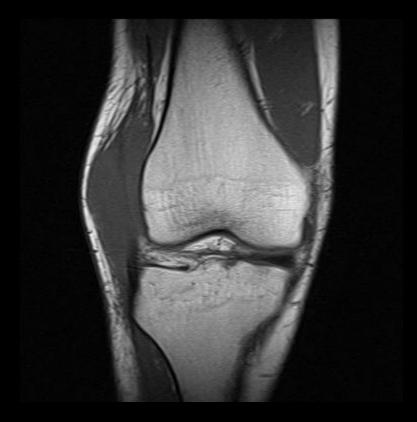

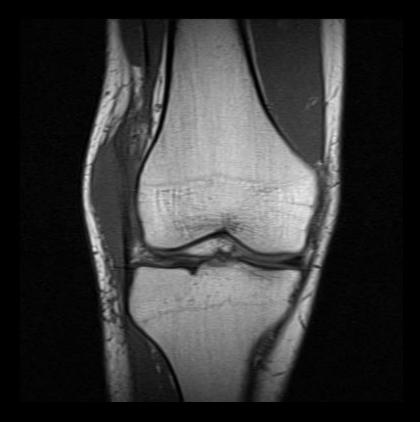

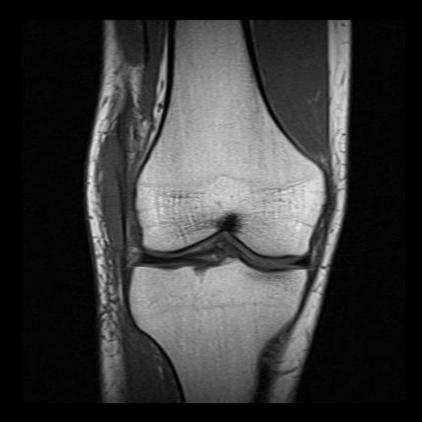

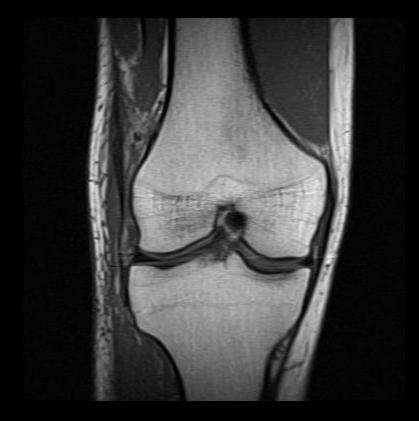

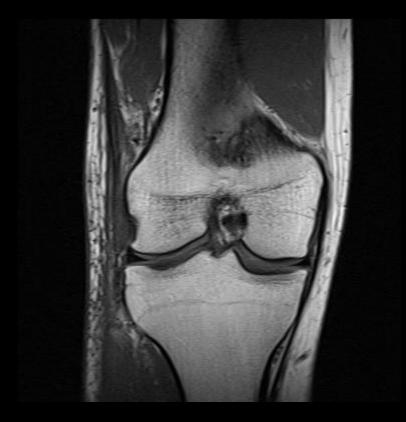

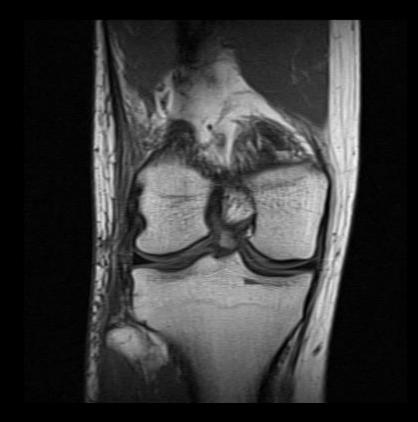

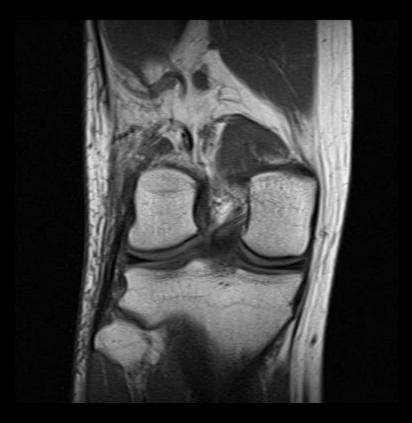

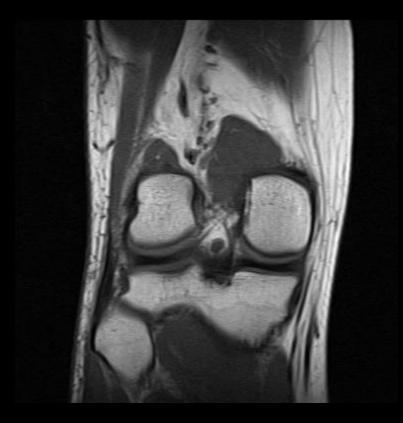

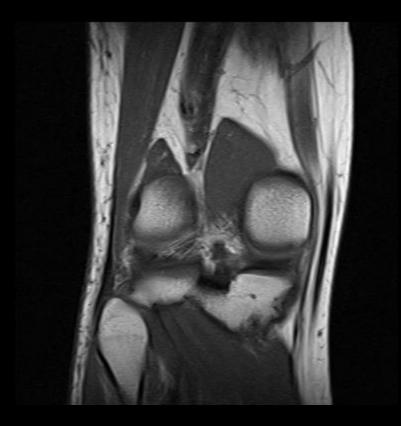

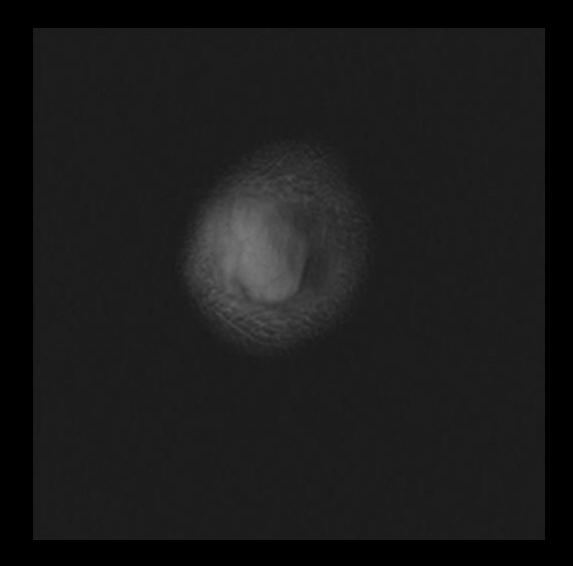

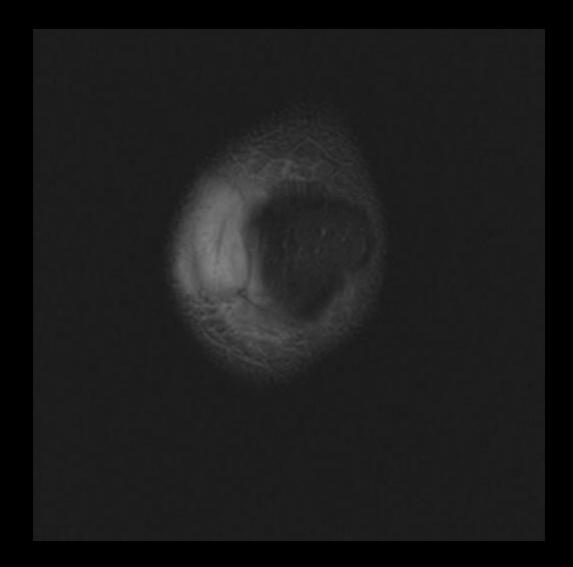

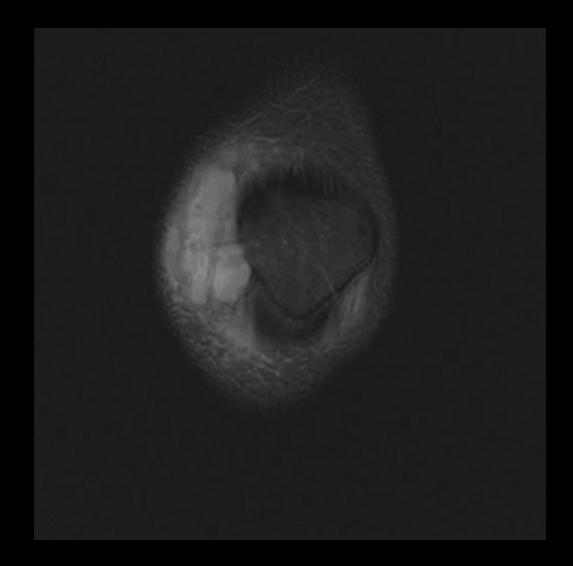

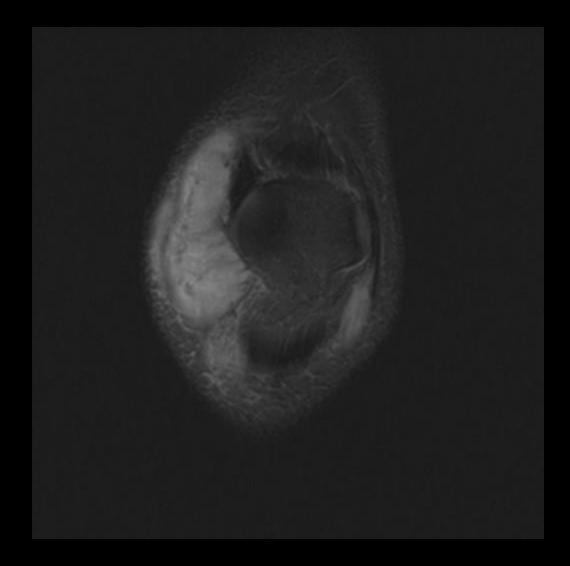

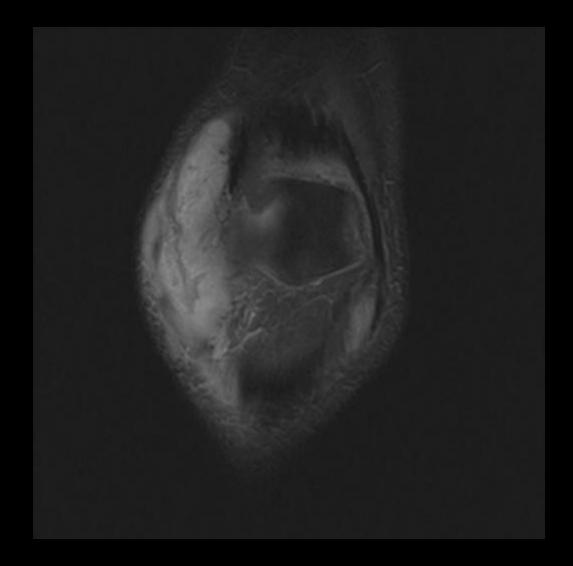

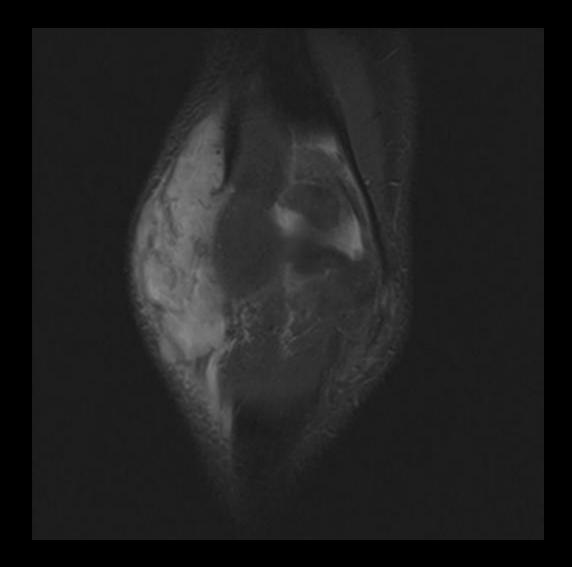

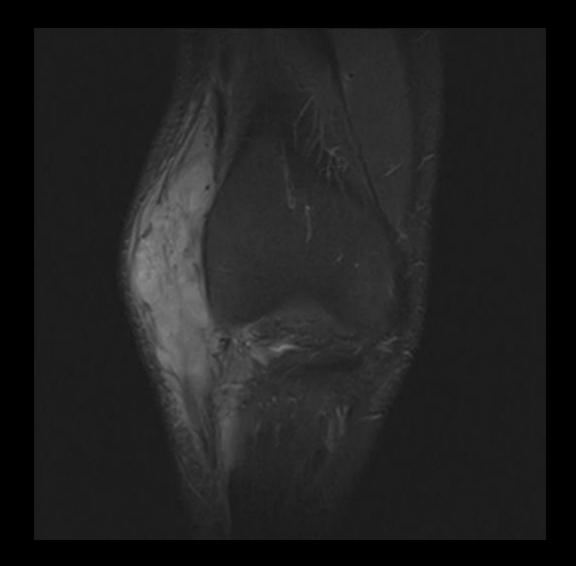

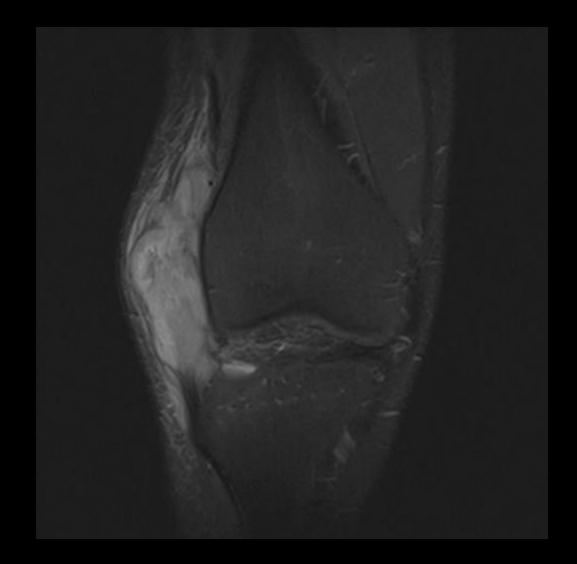

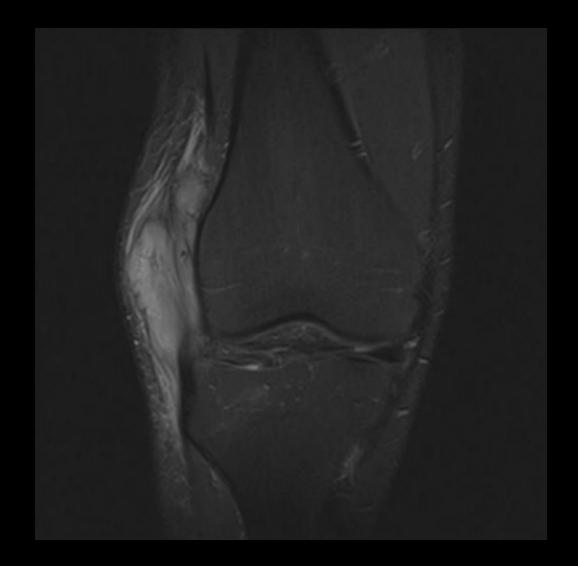

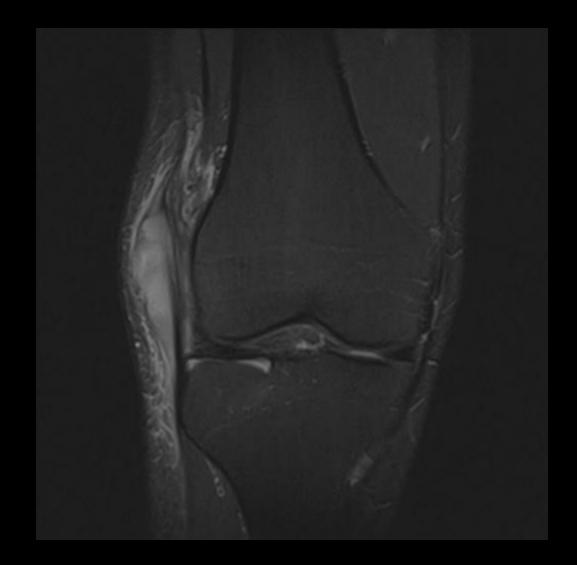

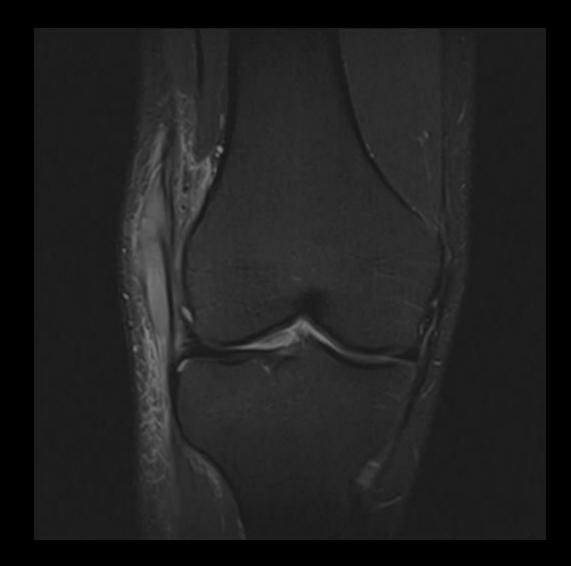

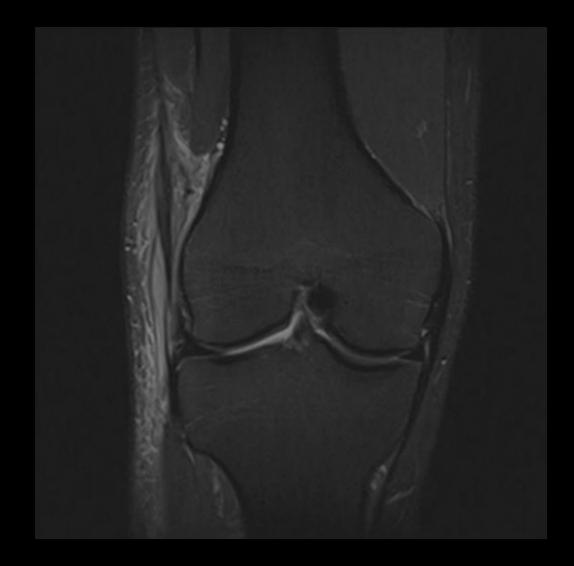



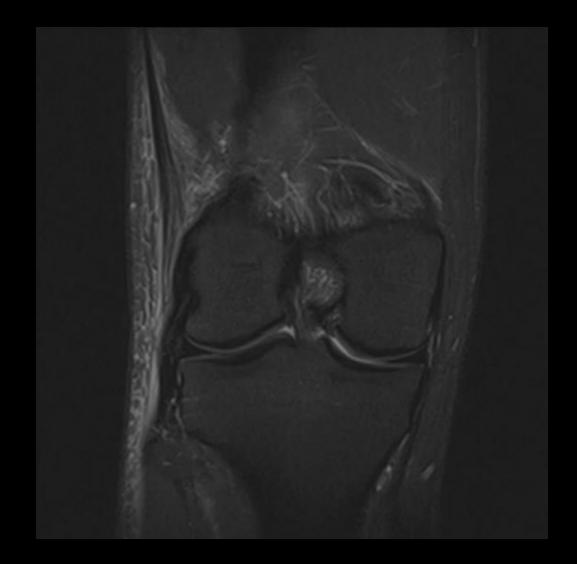

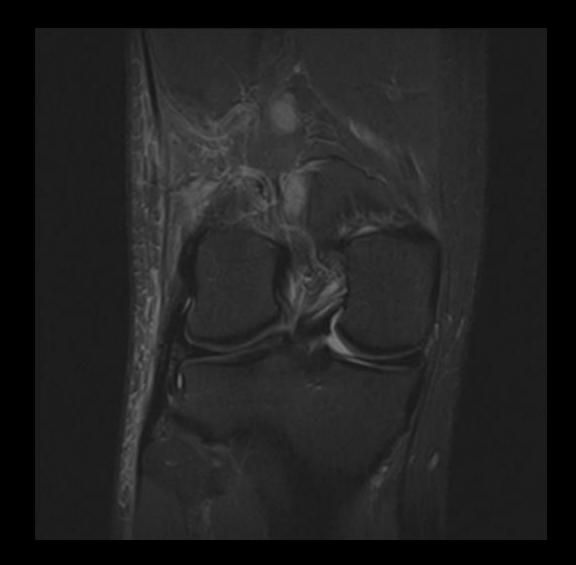

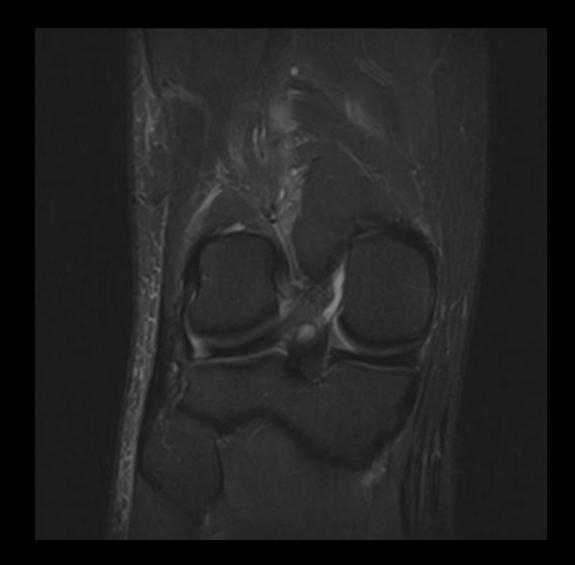

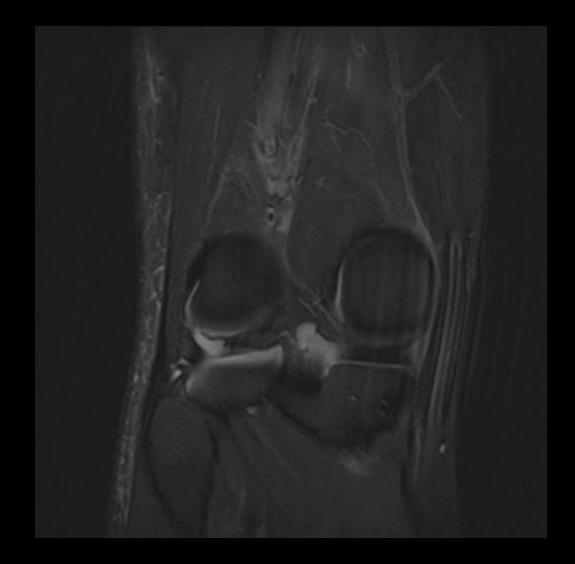

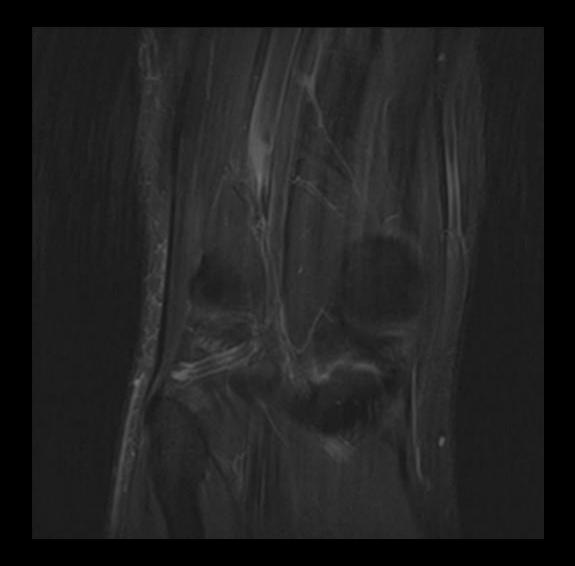

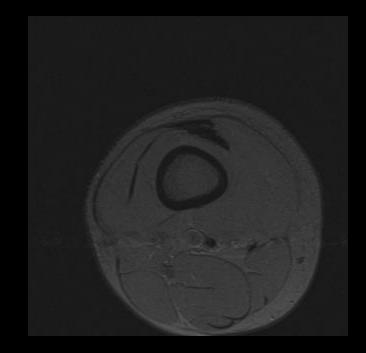

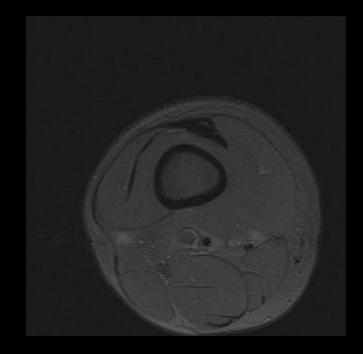

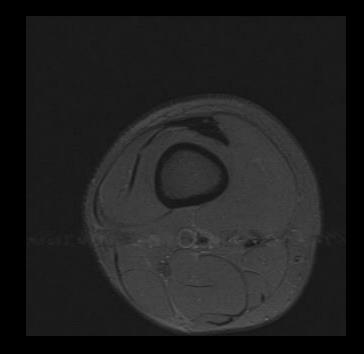

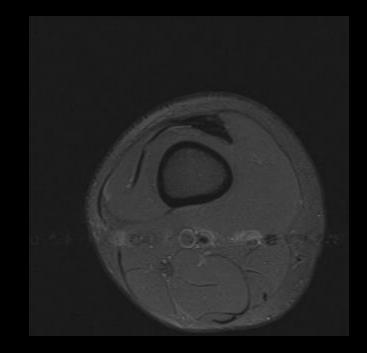

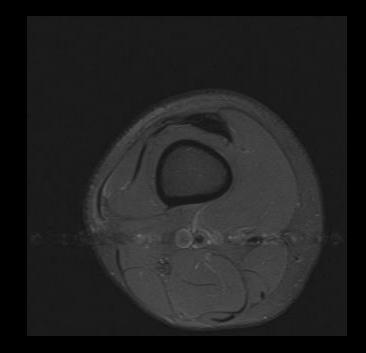

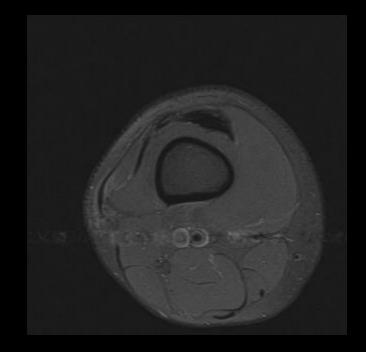

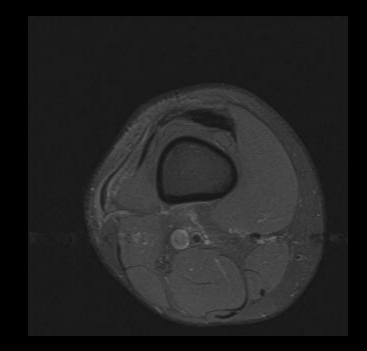

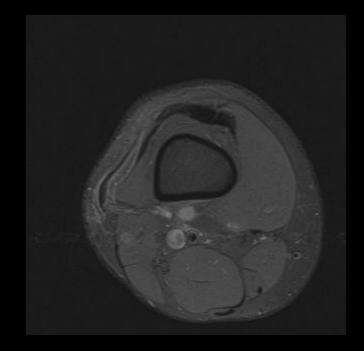

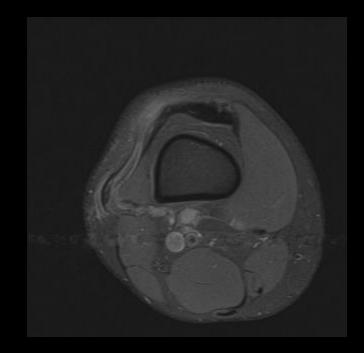

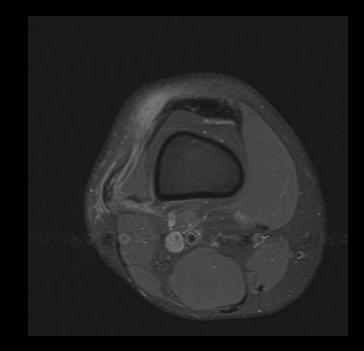

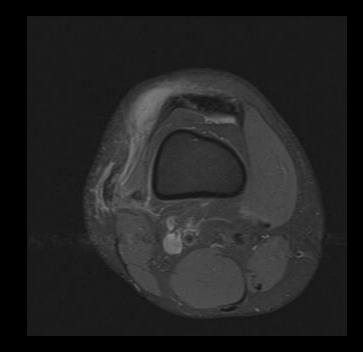

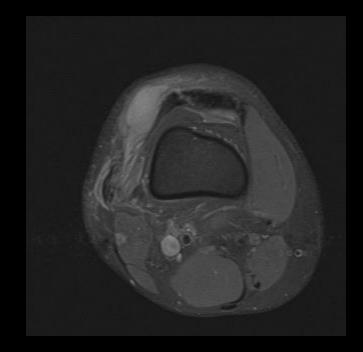

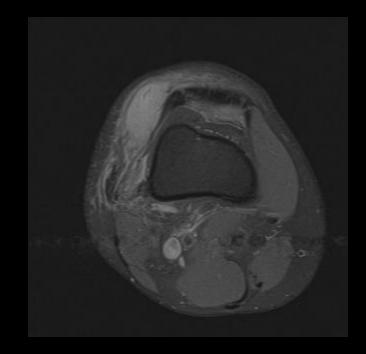

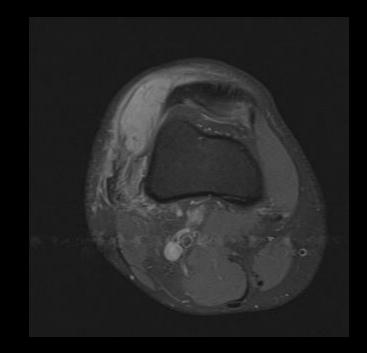

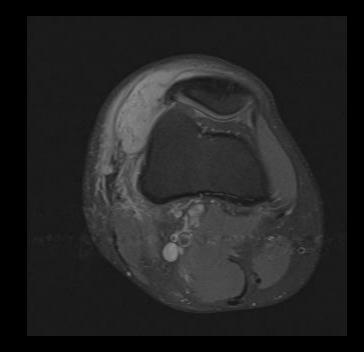

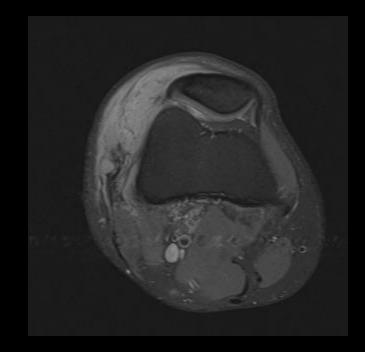

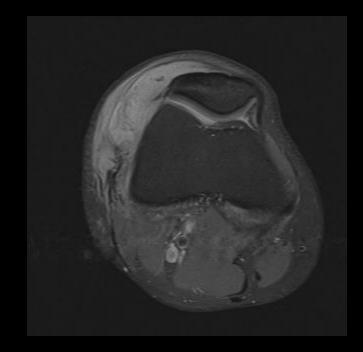

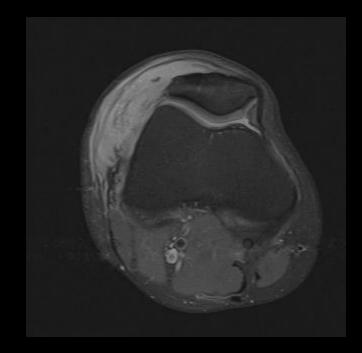

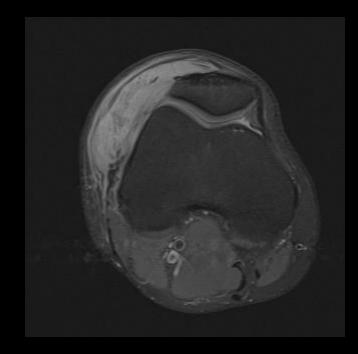

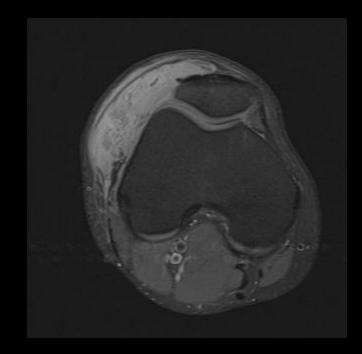

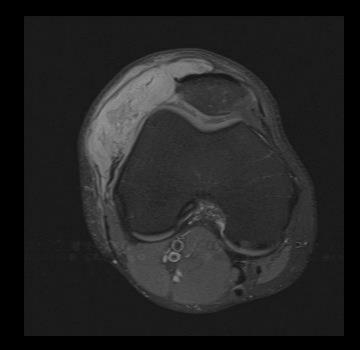

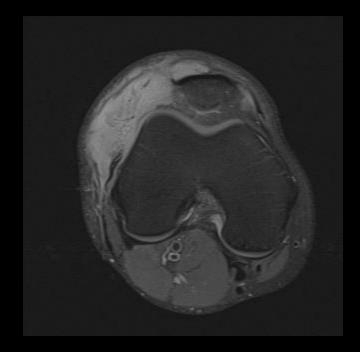

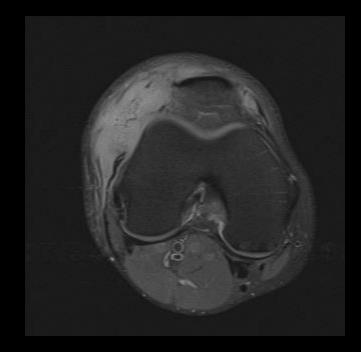

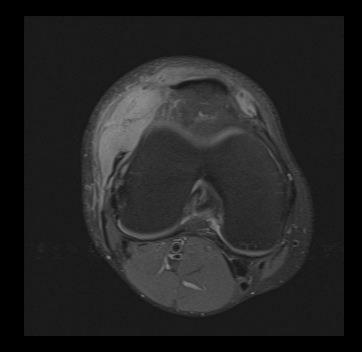

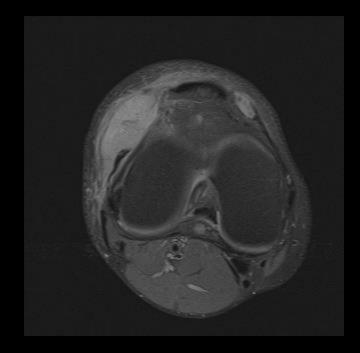

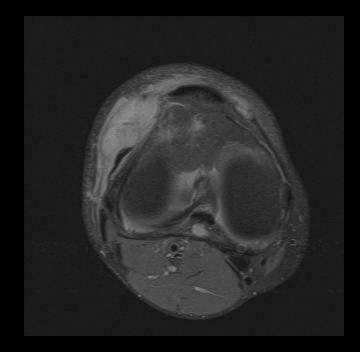

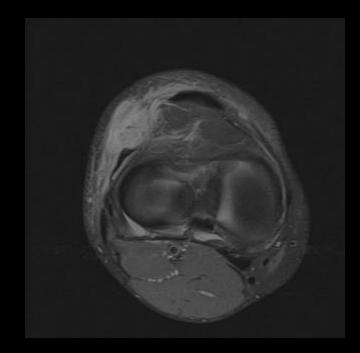

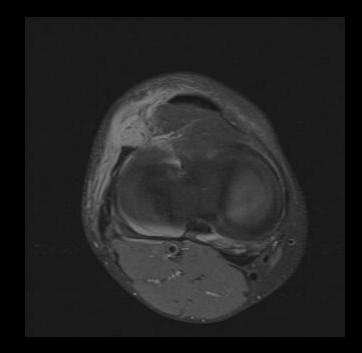

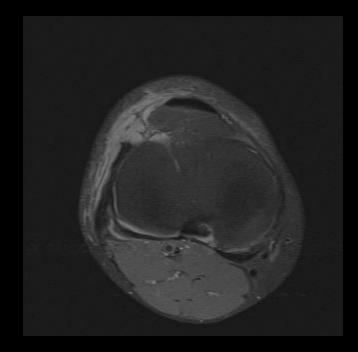

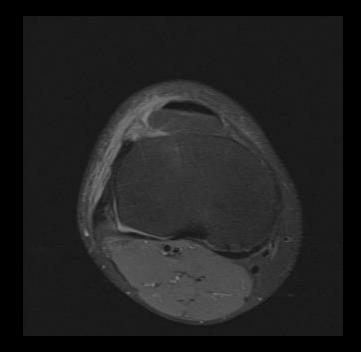

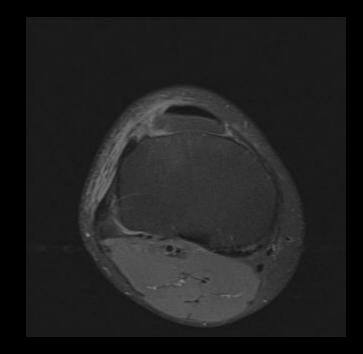

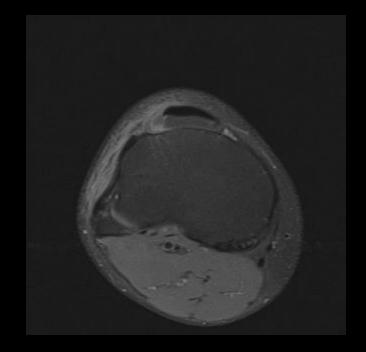

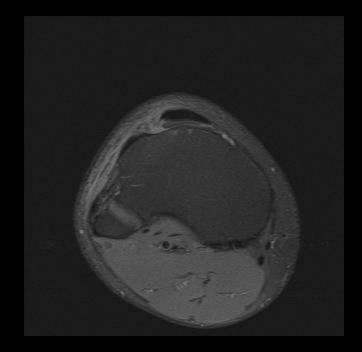

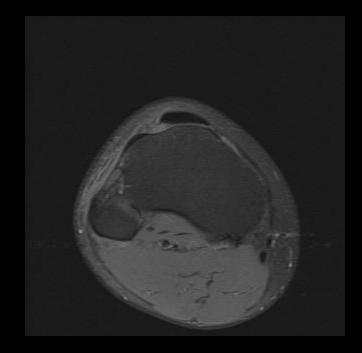

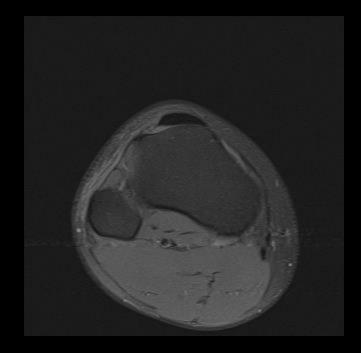

Differential diagnosis

- Morel-Lavalee
- Gout
- Synovial Sarcoma
- Desmoid Tumor
- Fibosarcoma
- Lymphoma
- Others?

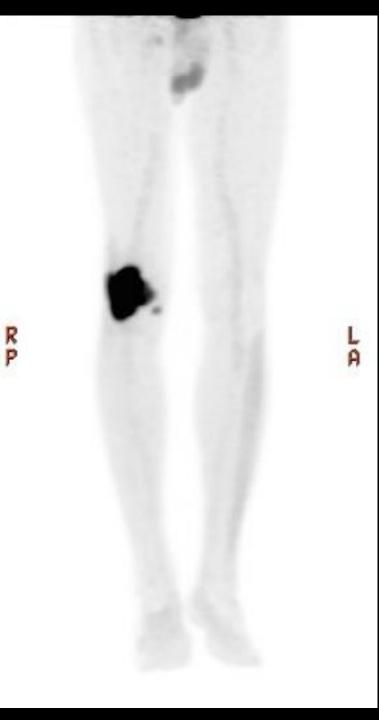

Differential diagnosis



- Synovial Sarcoma
- Desmoid Tumor
- Fibosarcoma
- Lymphoma
- Others?

Primary extranodal lymphoma

• Anaplastic large B cell lymphoma

• No evidence of disease elsewhere

 Initially diagnosed at outside institution as pre-patellar bursitis Cancer Imaging (2013) 13(4), 448–457 DOI: 10.1102/1470-7330.2013.0036





REVIEW

Imaging of musculoskeletal lymphoma

Chee Yeong Lim, Keh Oon Ong

Department of Diagnostic Radiology, Singapore General Hospital, Block 2 Level 1 Outram Road, Singapore 169608

Corresponding address: Dr Lim Chee Yeong, Department of Diagnostic Radiology Singapore General Hospital, Block 2 Level 1 Outram Road Singapore 169608. Email: drcylim@gmail.com

Date accepted for publication 8 August 2013

Abstract

Lymphoma of the musculoskeletal system involving the bone, muscle or skin is commonly due to secondary involvement from disseminated disease but can occasionally present as primary extranodal disease. Although radiological features are traditionally known to be non-specific, recognition of certain characteristics using summation of imaging modalities as well as knowledge of clinical features can help in making the diagnosis. Imaging also plays an integral role in treatment response assessments, especially via positron emission tomography/computed tomography functional imaging.

What did I learn in this case?

- 1. Radiology is very humbling
- 2. History is very important, especially in this case where "knee pain" alone may have led one down the wrong path
- DR indicated that lymphoma was low on his differential, so I guess I don't feel so bad after <u>all.</u>

